CAPÍTULO VIII

PUNTOS NUEVOS

CRANEO

Pre pineal Post pineal Cuerpo calloso Bordes

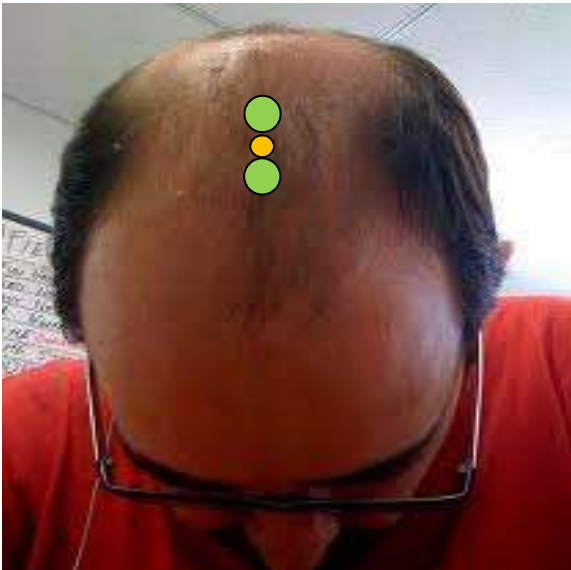

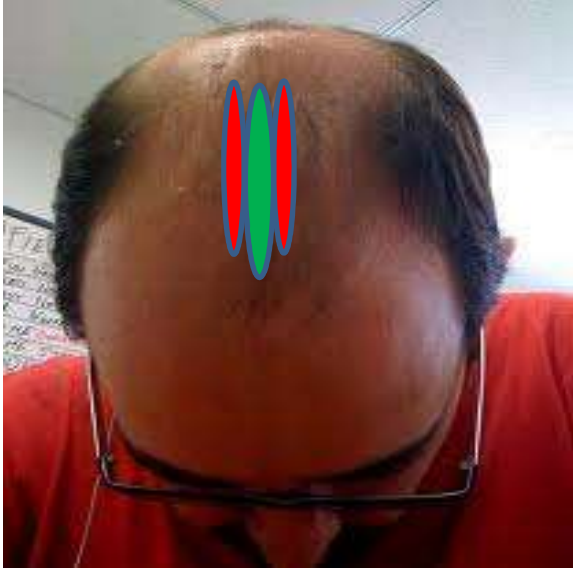

Hipotálamo

Amígdala Cerebral



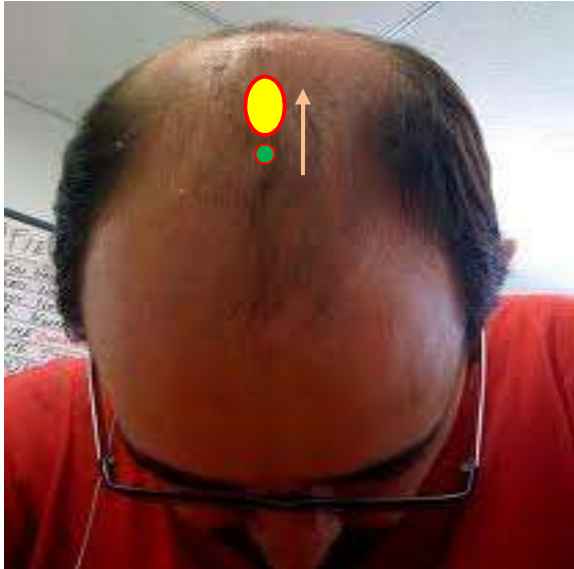

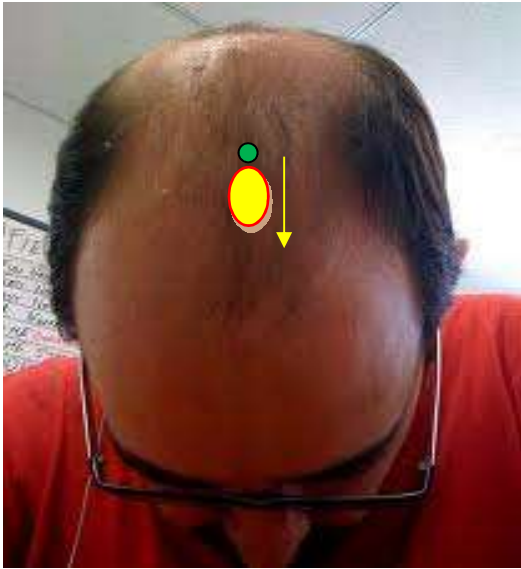

Cisura de Silvio



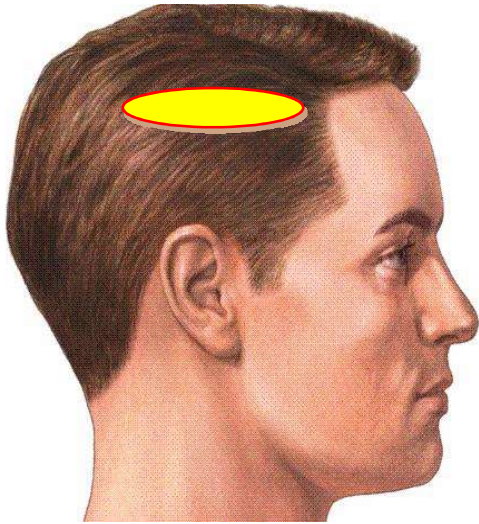

Cisura de Rolando (media)



Hipófisis posterior



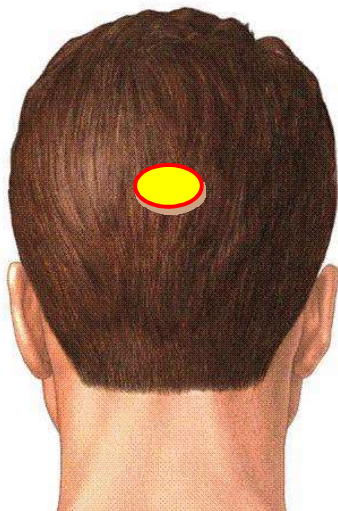

Núcleo accumbens



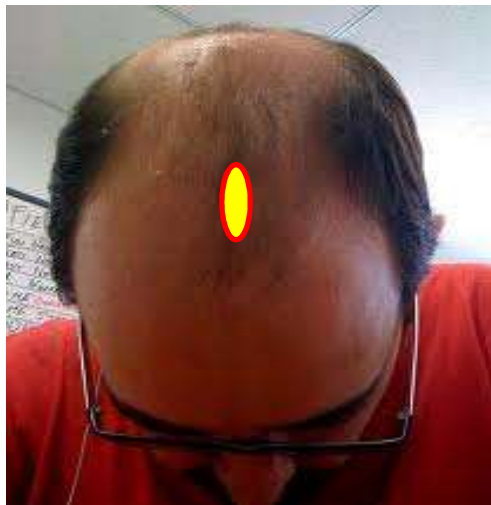

Hoz del cerebro



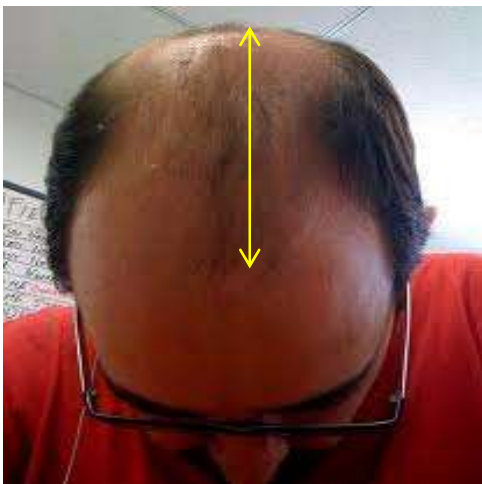

Mastoides superior



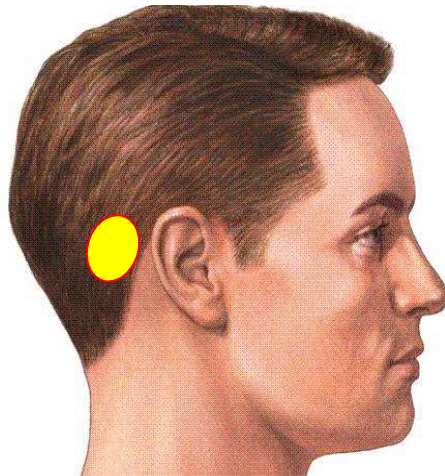

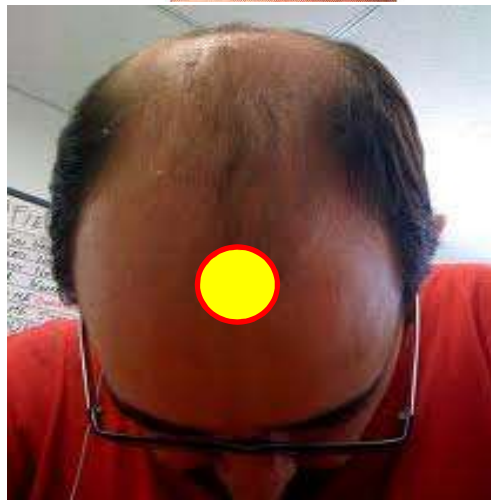

CARA

Piso Orbital



Maxilar



Rama de la Mandíbula



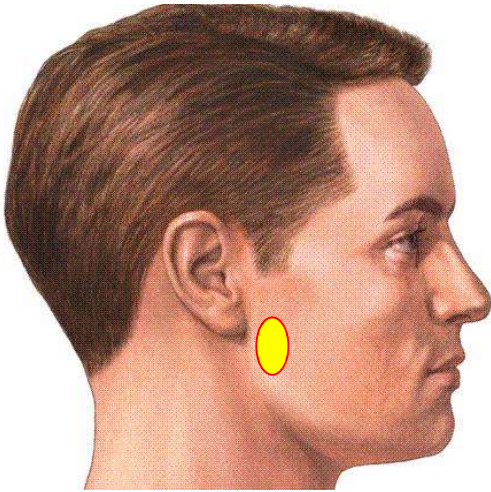

Infra mentón



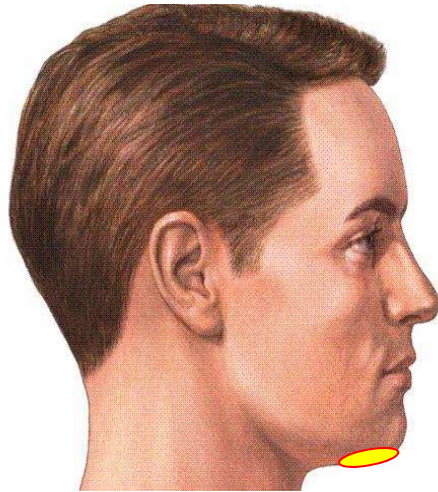

Mácula



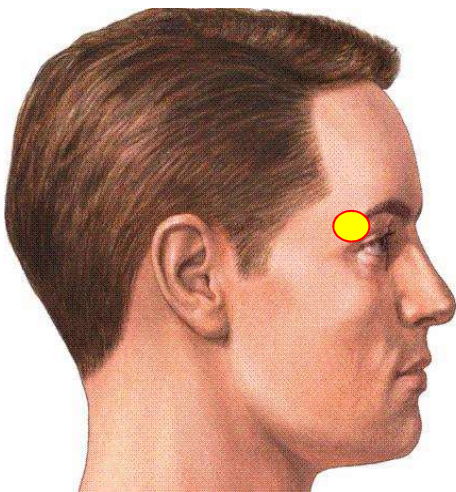

Palatino



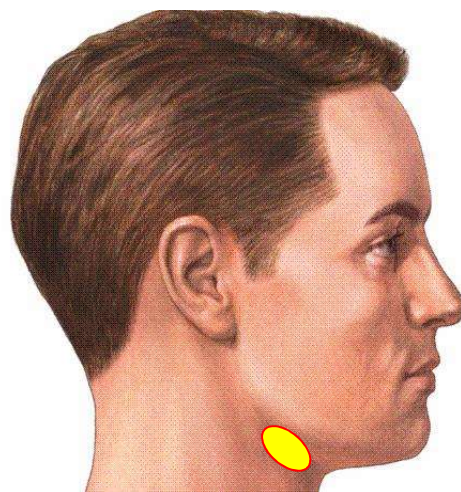

Glándulas Salivales



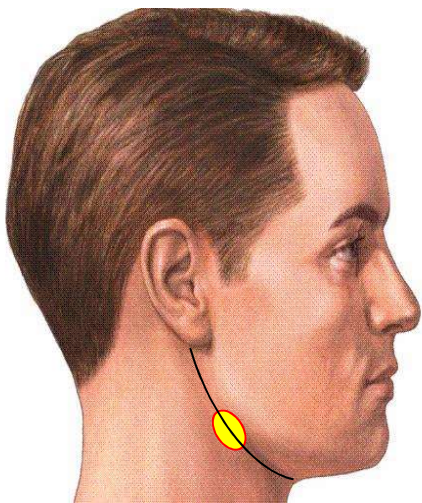

Vago

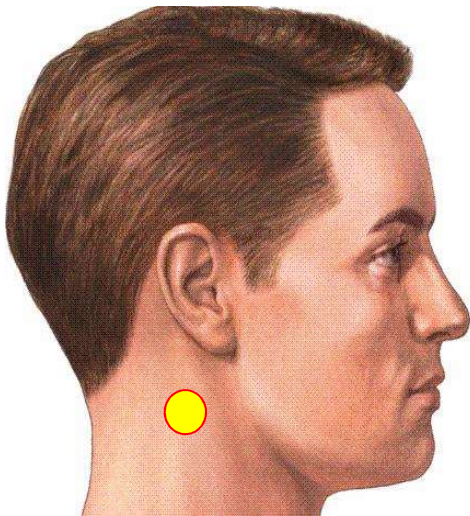

EXTREMIDAD SUPERIOR

Sub deltoides (deltoides medio) medio)
axilar



Retro axilar - Antero

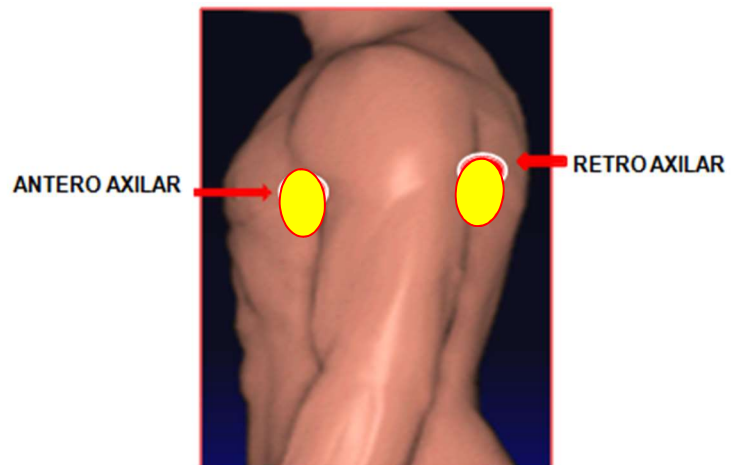

Dorso de la mano

TORAX

Corazón



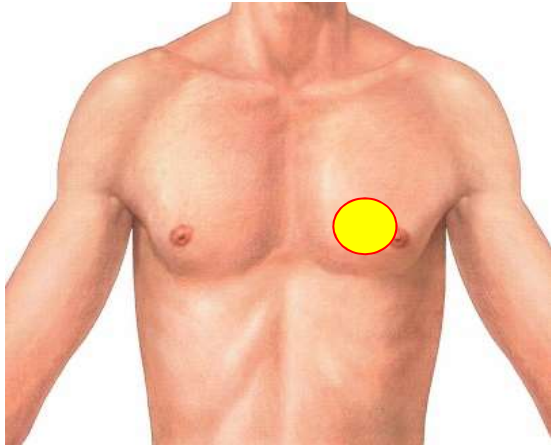

Botón Aórtico

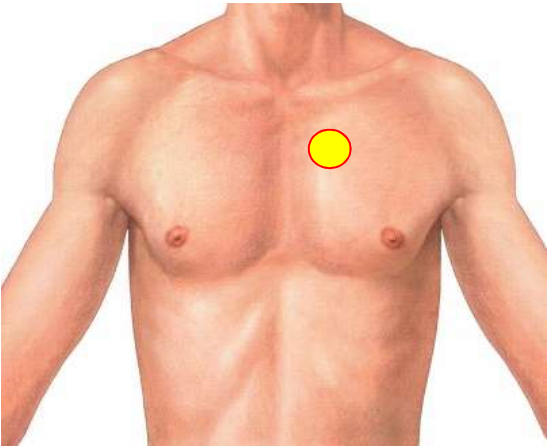

Língula pulmón

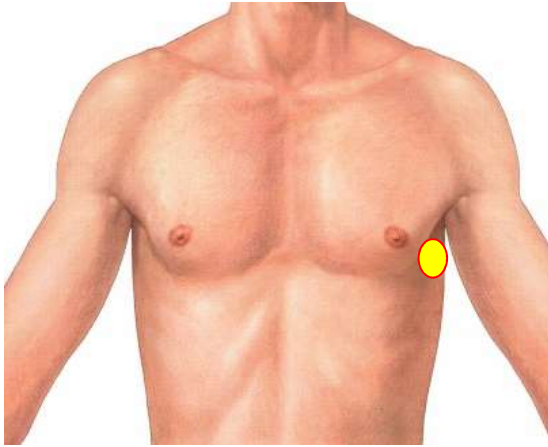

ABDOMEN

Vena Porta



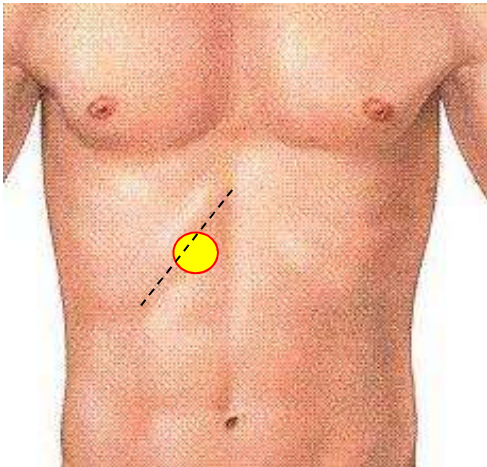

Sub diafragma



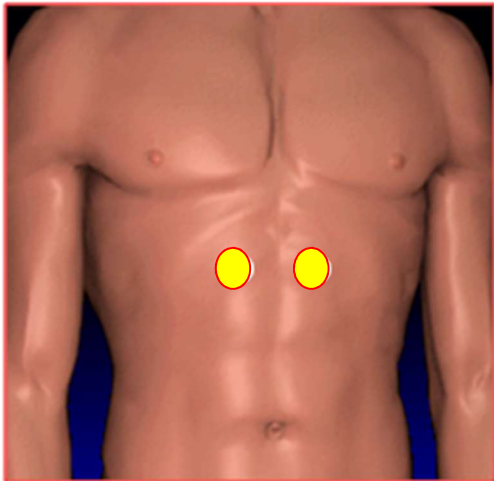

Sub estómago



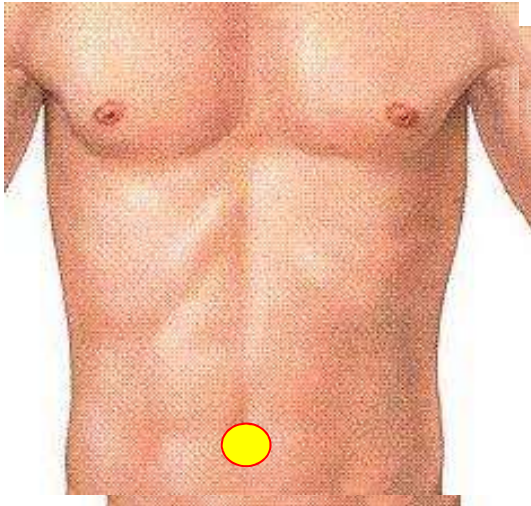

Agujero

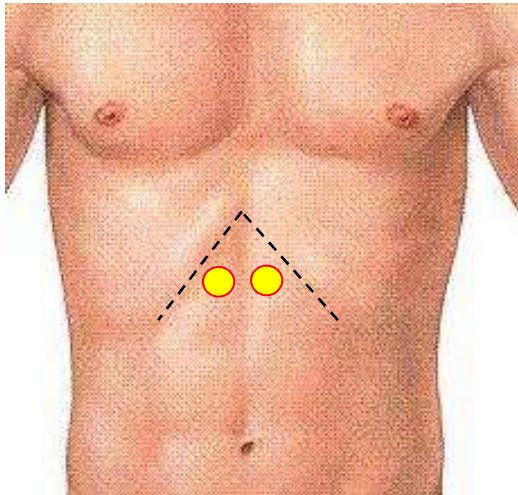

Boca del estómago

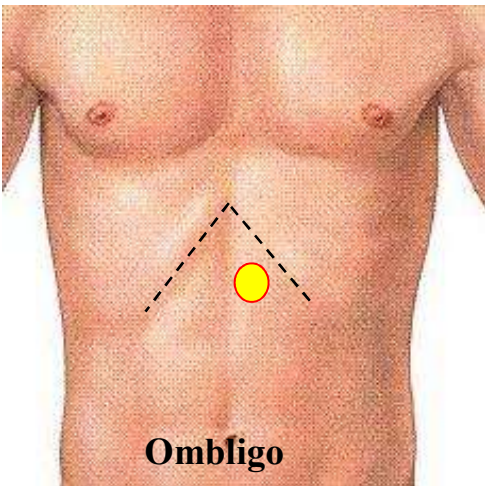

Omblico

Lóbulo posterior del Hígado



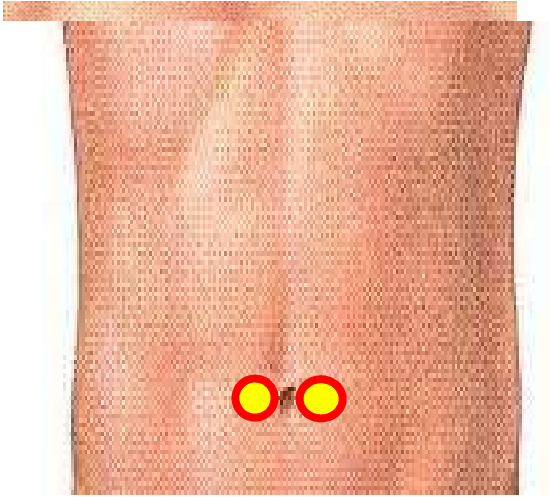

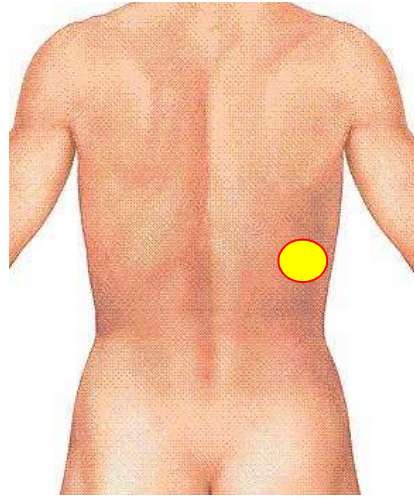

Nu

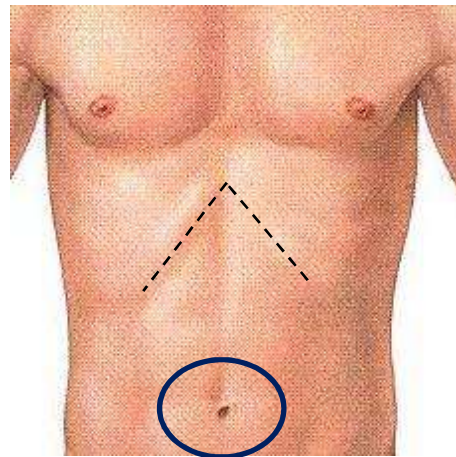

PELVIS

Anexo



Conducto Deferente o espermático



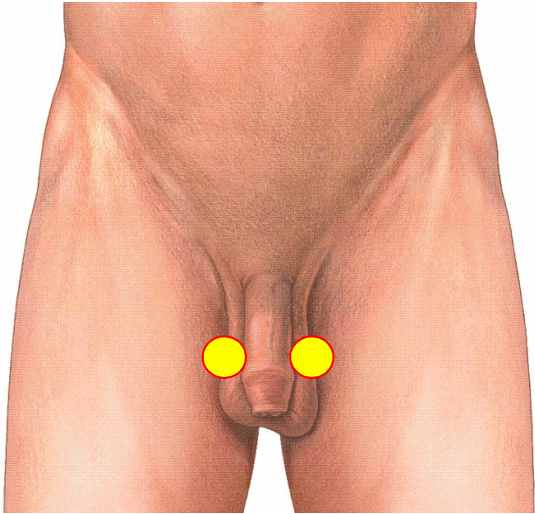

Supra púbico

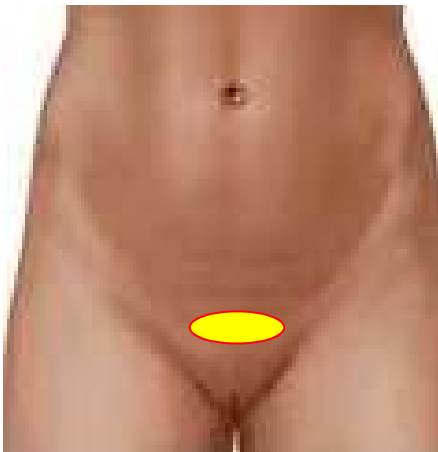

Esfínter Uretra



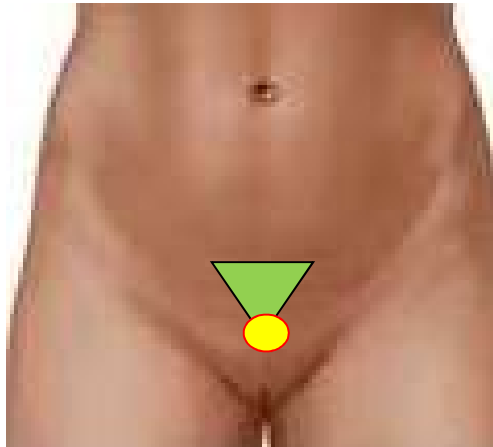

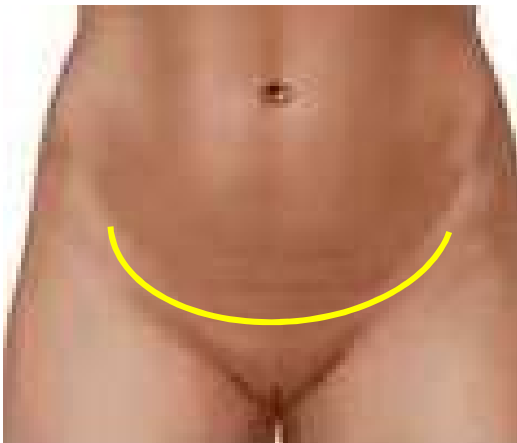

EXTREMIDAD INFERIOR

Triángulo de Scarpa



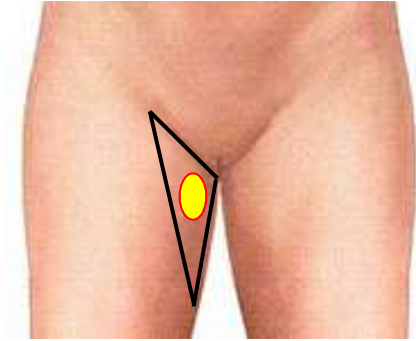

Retro tensor



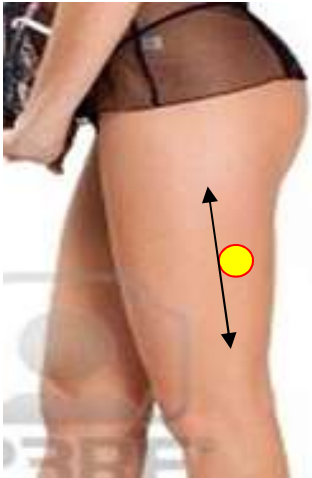

Nervio Femoral



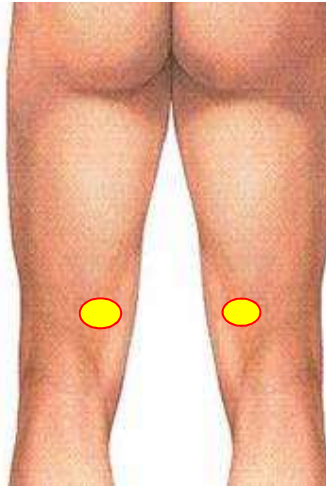

Ligamento externo



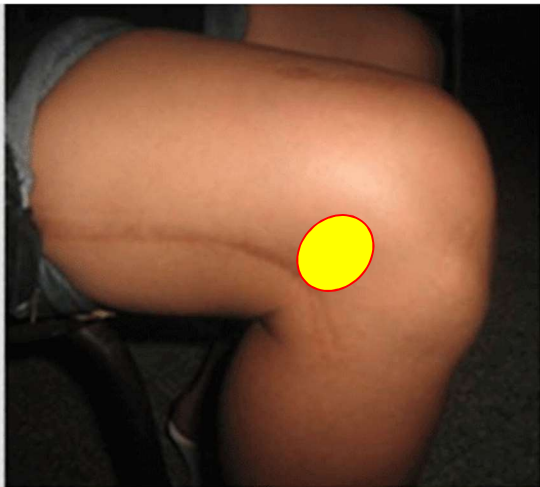

Ligamento interno



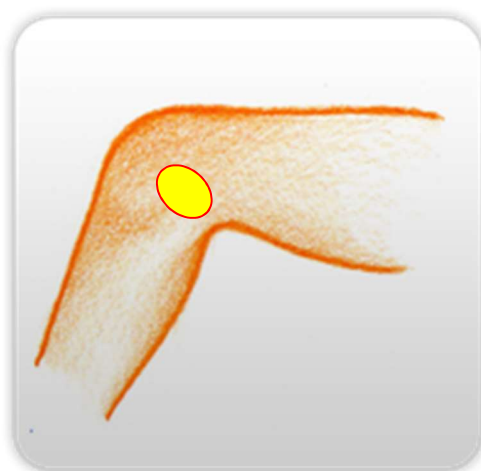

Empeine



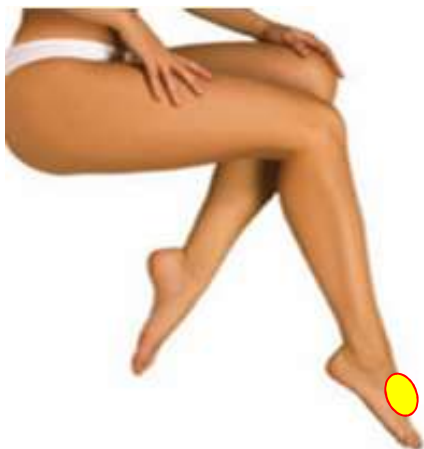

Planta

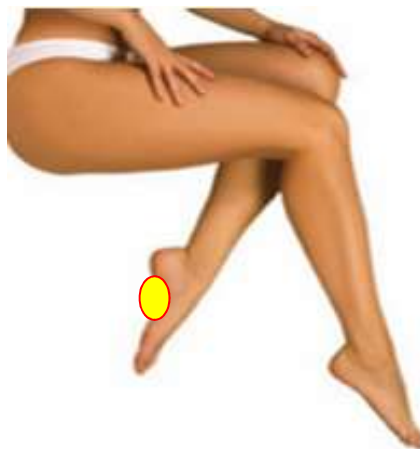

Maléolo Interno

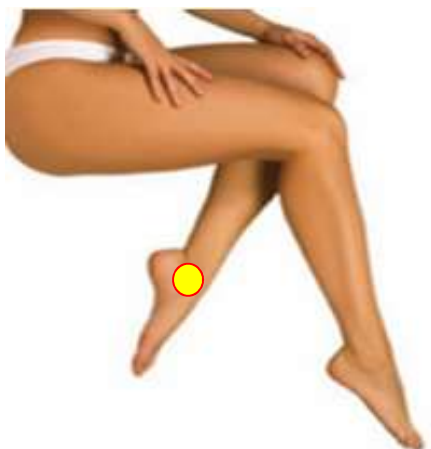

ESPALDA

Dorsal Ancho (Latissimus dorsi) dorsi)



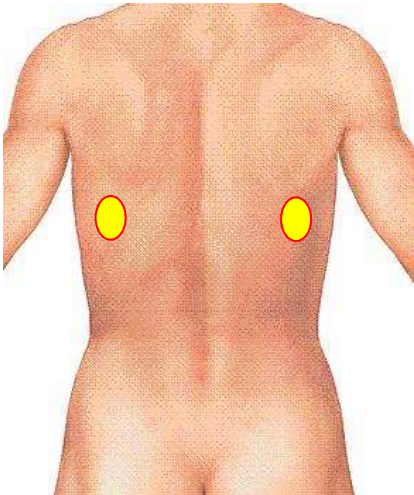

Peri renal



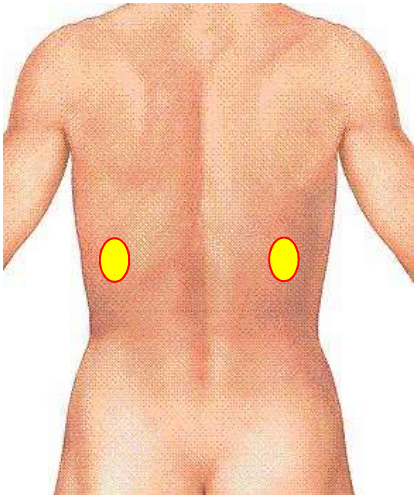

Escotadura ciática mayor



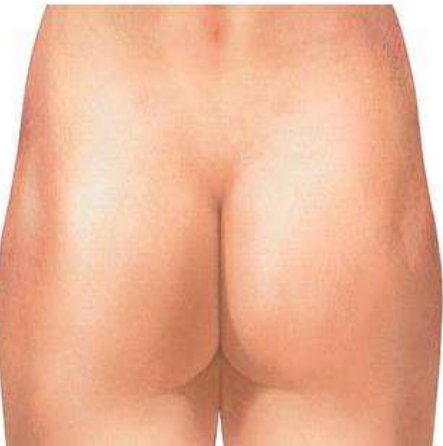

Para vertebral



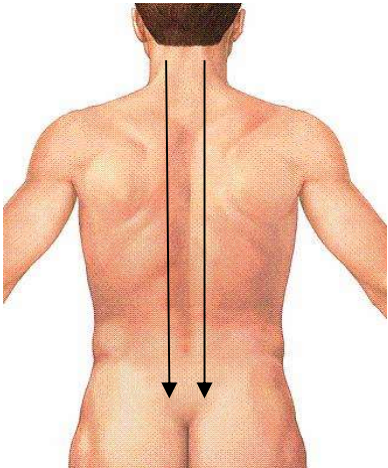

Plexo

lumbar

