

EXTREMIDADES INFERIORES

TROCANTER MENOR



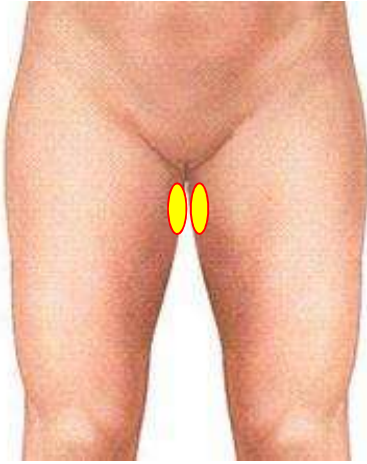

ADUCTOR



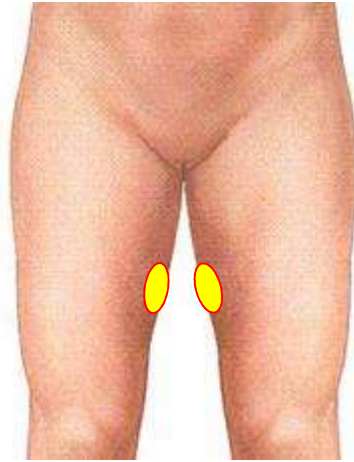

ARTERIA FEMORAL



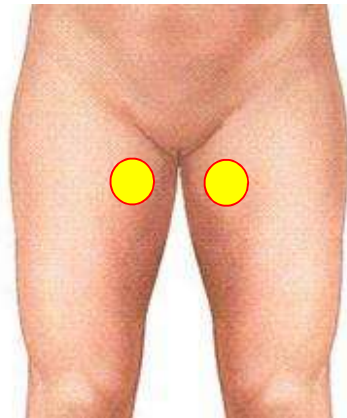

CUADRICEPS



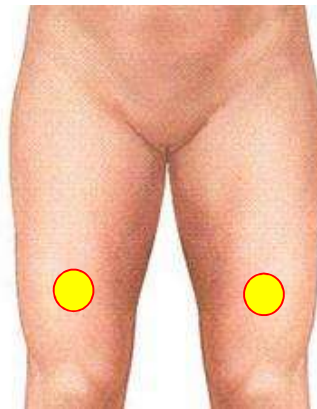

RÓTULA



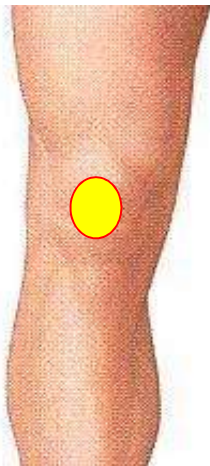

LIGAMENTO EXTERNO



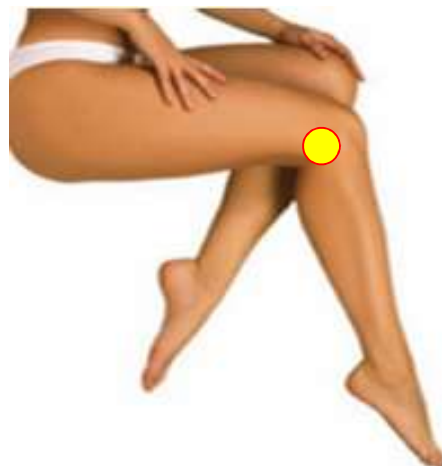

PERONÉ



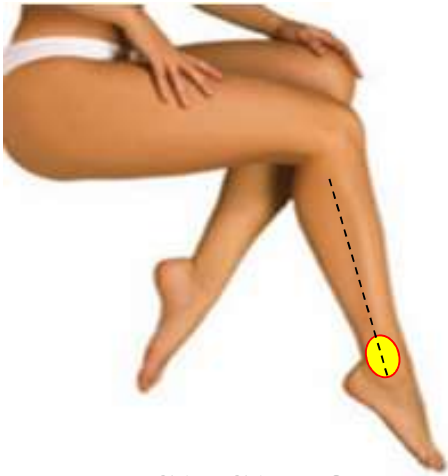

TIBIA



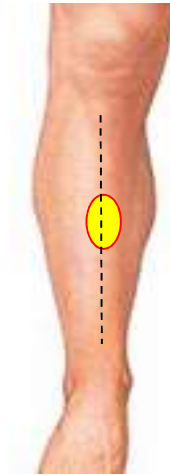

CALCANEÓ



AQUILES



POPLITEO



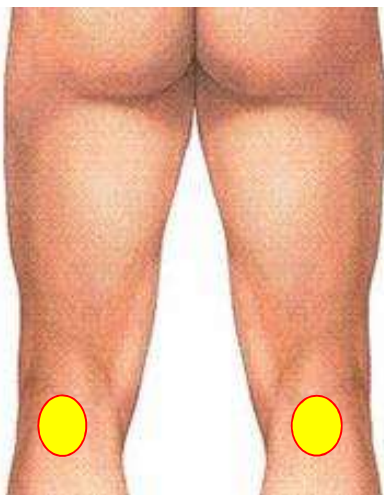

SAFENA



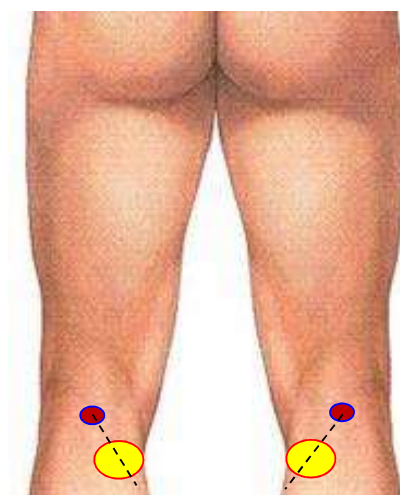

CIÁTICO



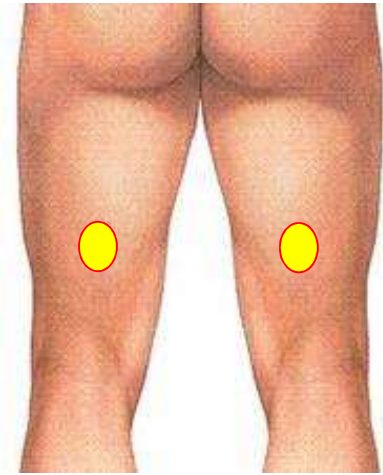

ISQUIÓN



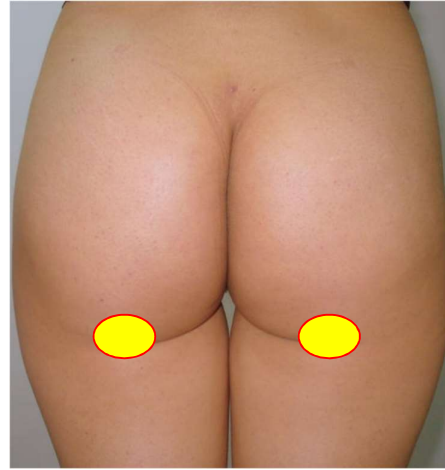

RAMA DEL ISQUION



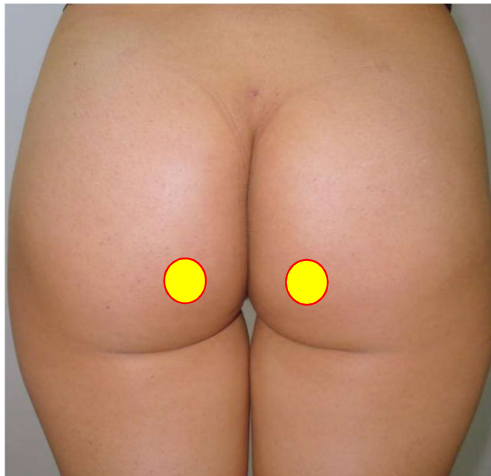

GLUTEO



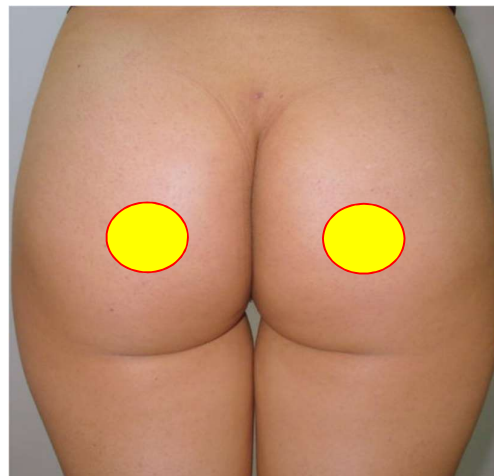

TERNSOR FACIA LATA



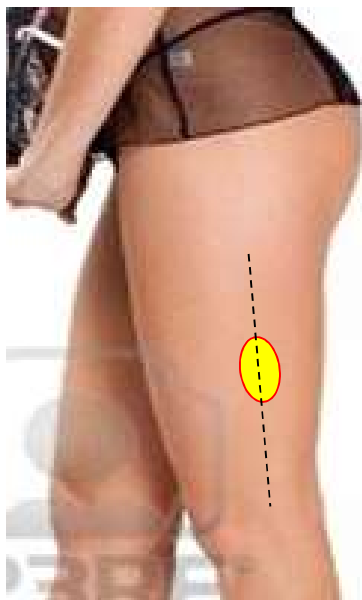

TROCANTER MAYOR



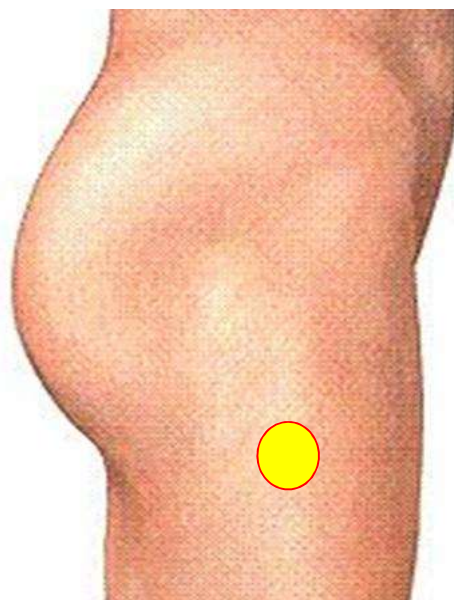

CADERA

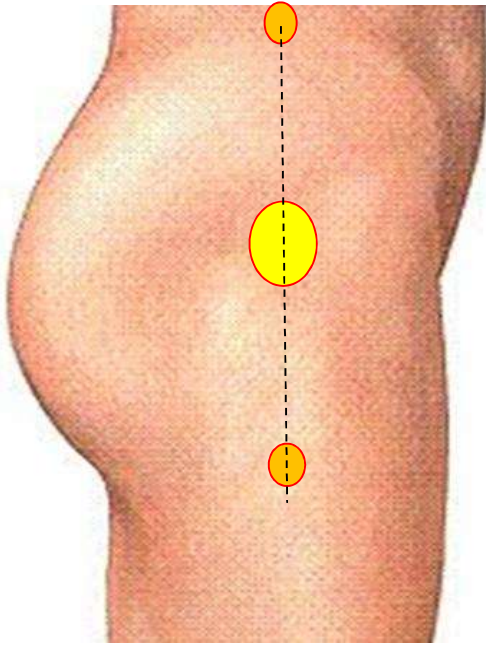

CRESTA ILIACA

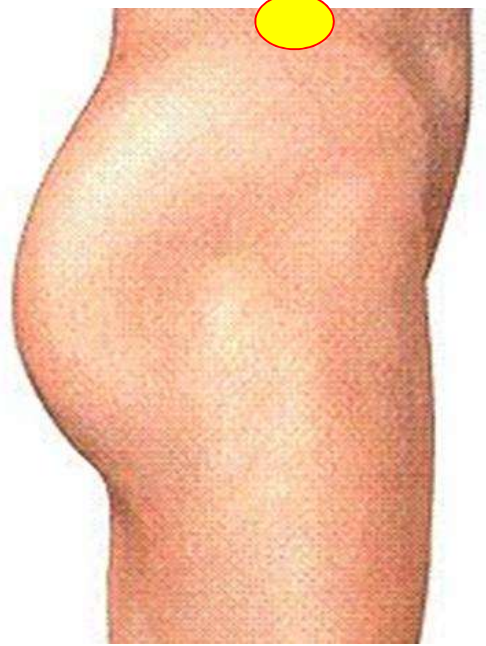

ESPALDA

FLANCO



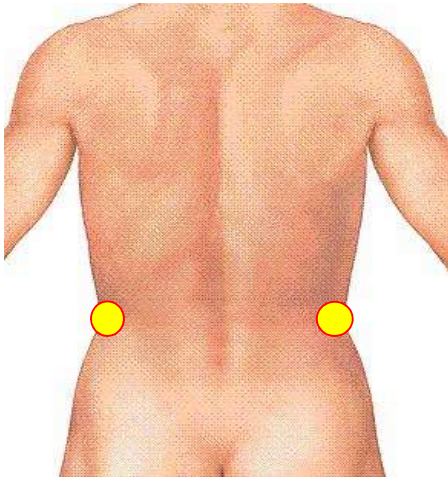

CUADRADO LUMBAR



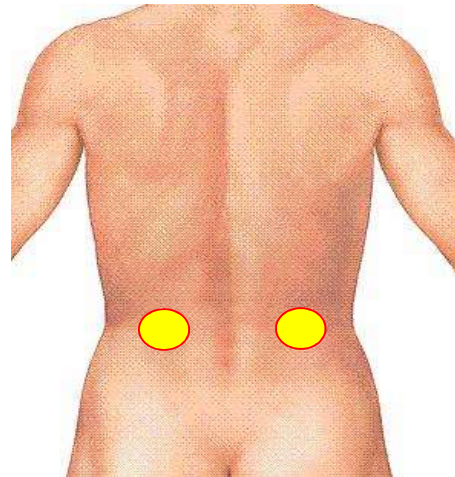

ILIACO



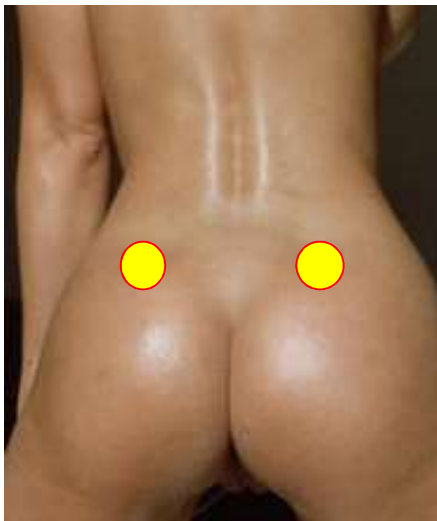

COXIS



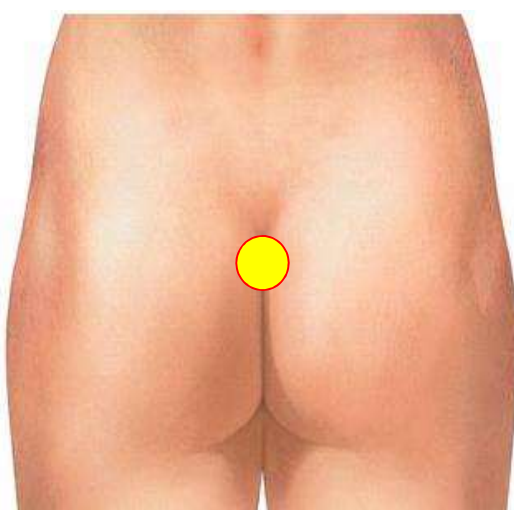

SACRO



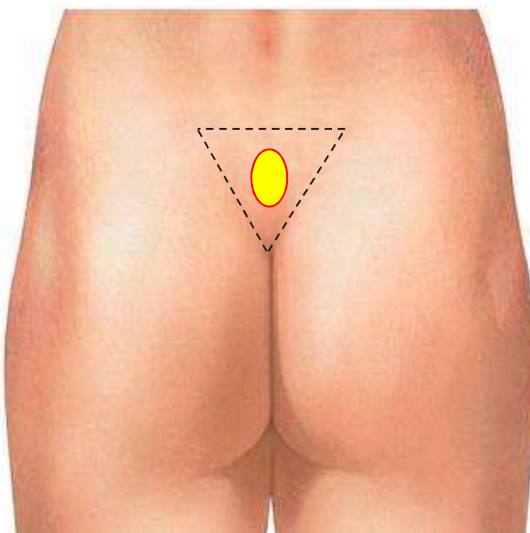

SACO de DOUGLAS



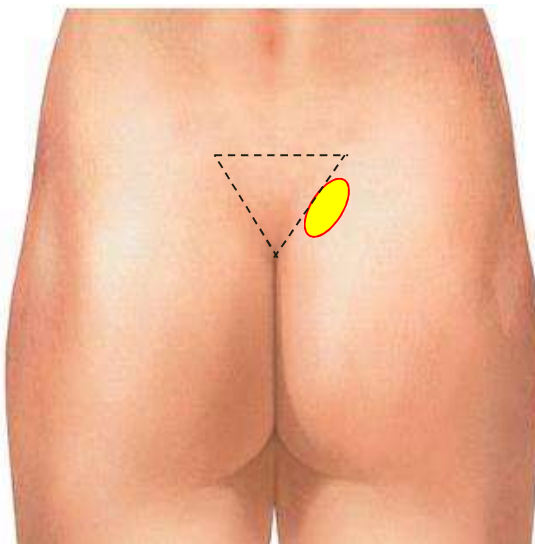

LUMBAR 5ta



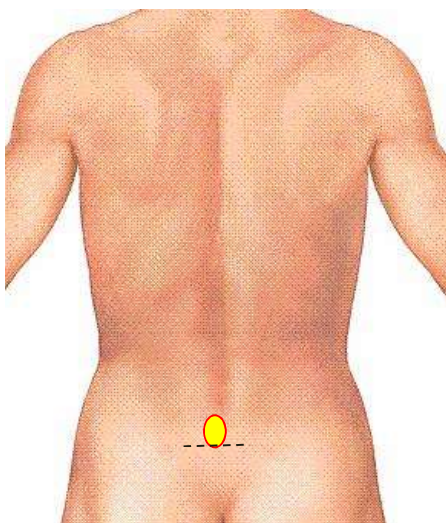

LUMBAR 4ta



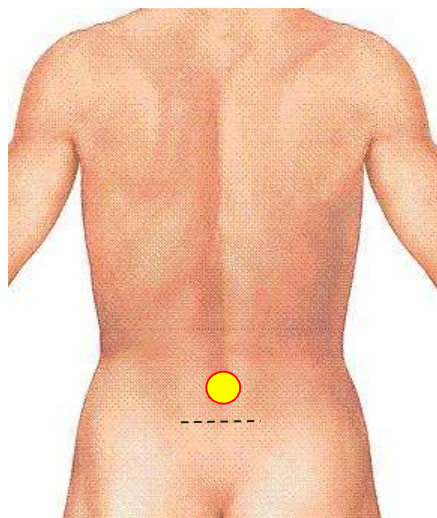

INTER ILIACA (LUMBST 3ra)



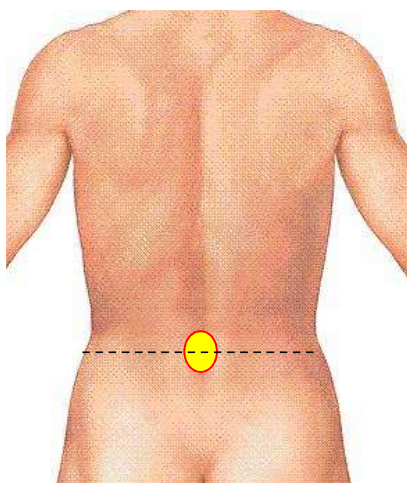

CALIZ RENAL



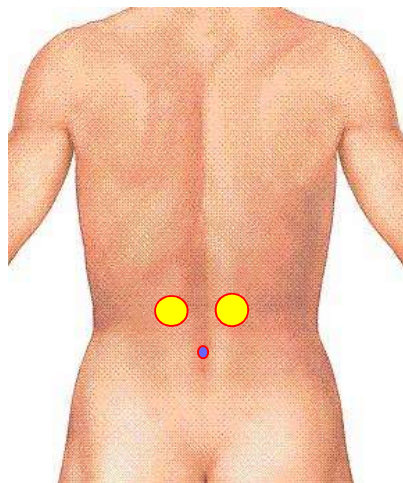

RIÑÓN



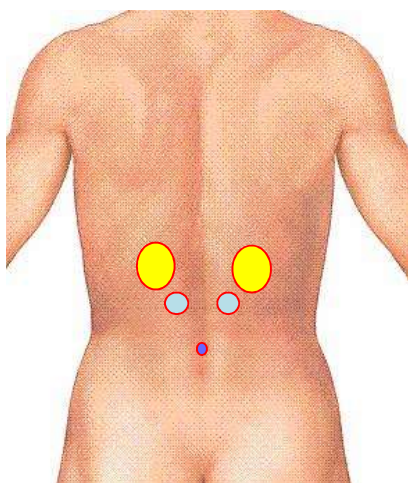

CÁPSULA RENAL



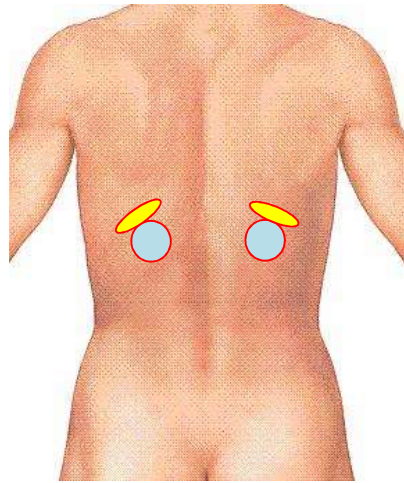

SUPRARENAL



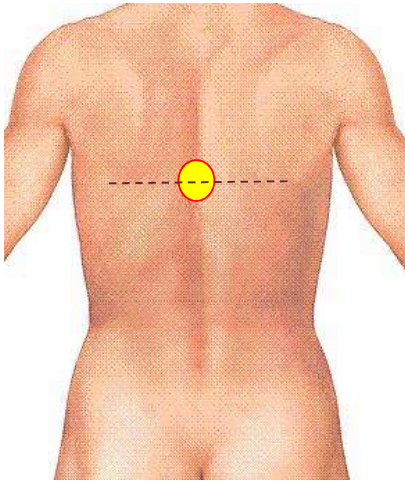

CAVA



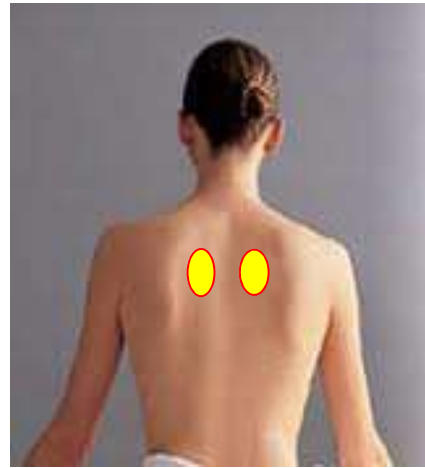

ESCÁPULA



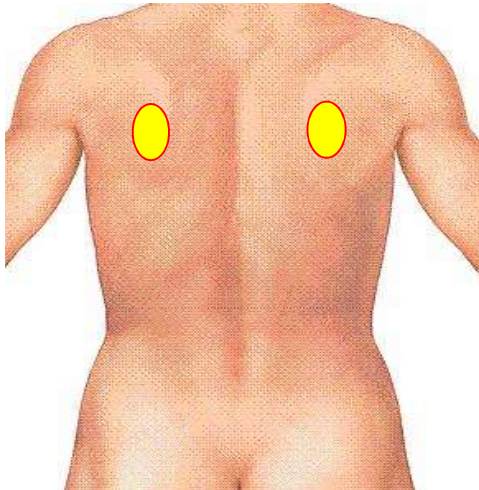

DORSAL DOS



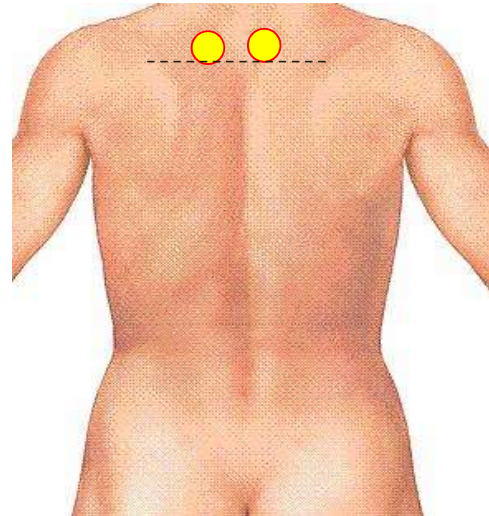

7 ma. CERVICAL



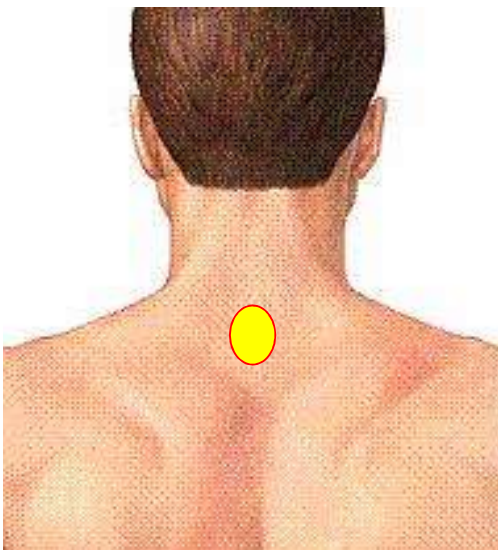

CUELLO



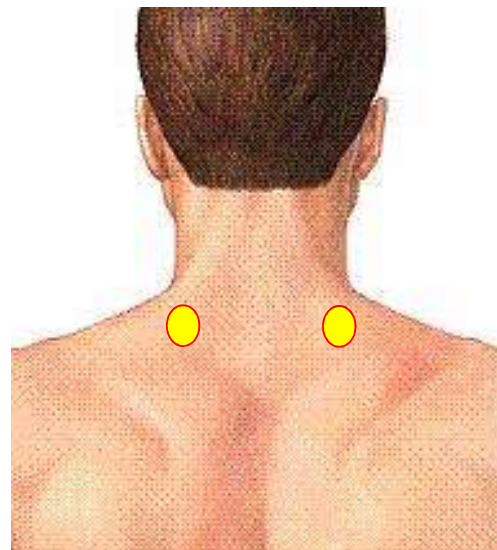

PULMÓN



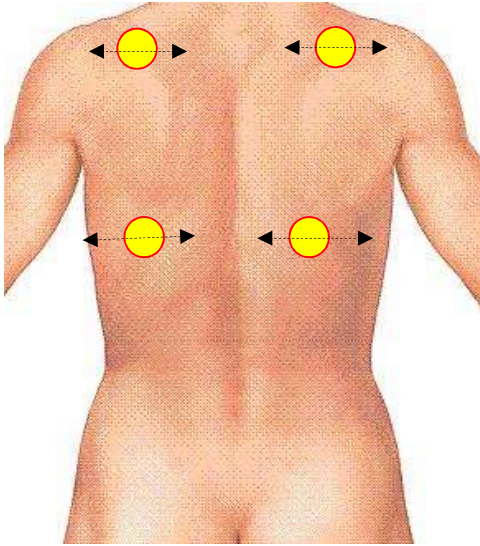

TODA LA COLUMNA

