PUNTOS BIOMAGNÉTICOS

Espalda

Dr. César Rivadeneira

Flanco (2)



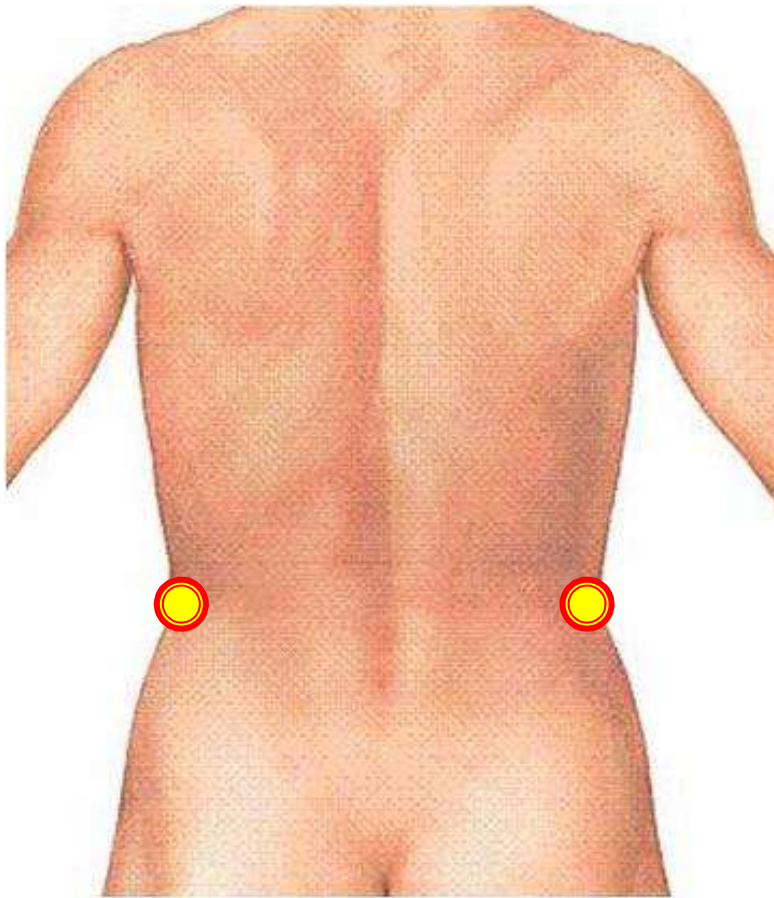

Lados
latero-posteriores
del abdomen

— Cuadrado Lumbar (2)



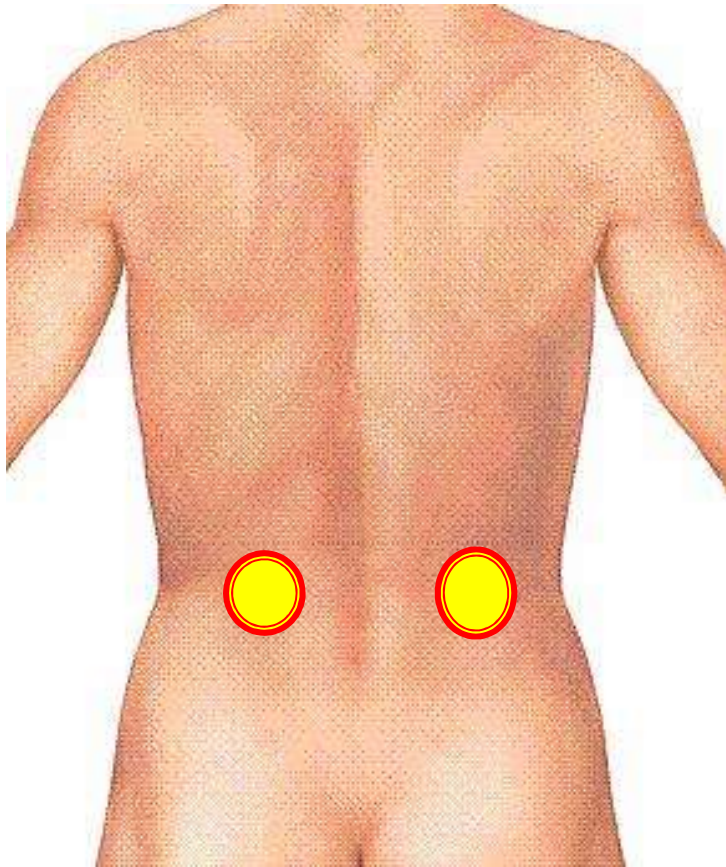

Región lumbar, en
los vacíos.

Iliaco (2)



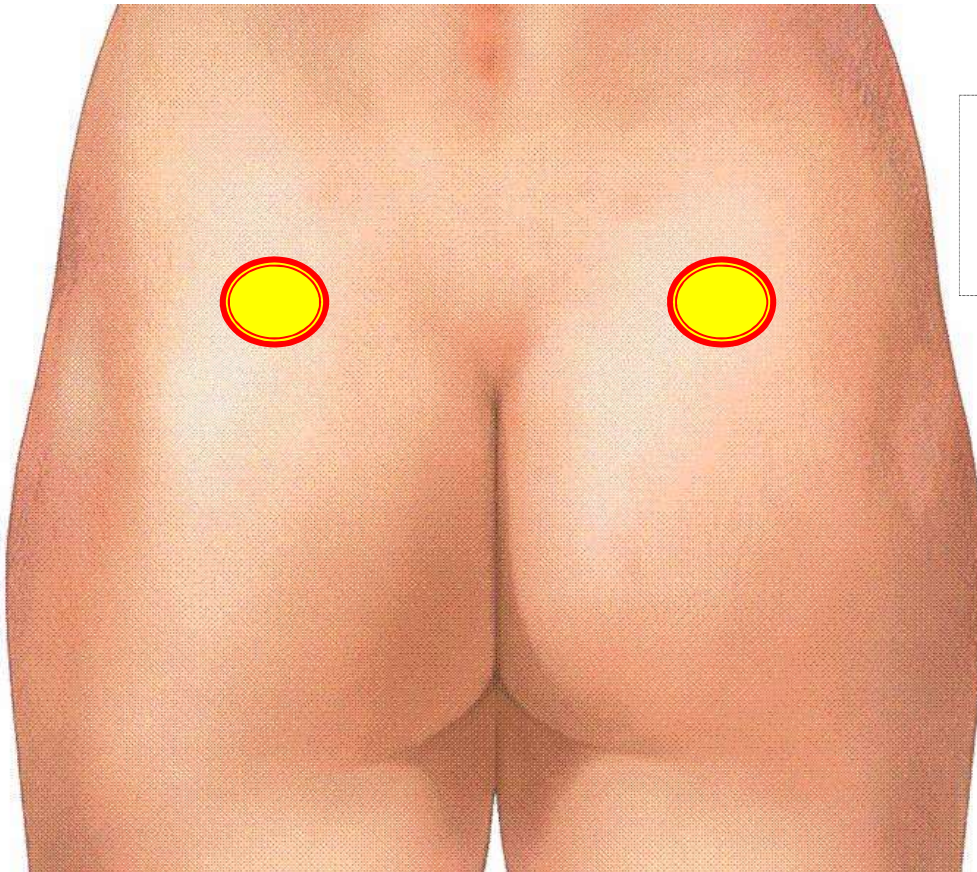

De la cadera
hacia el glúteo

Coxis (1)



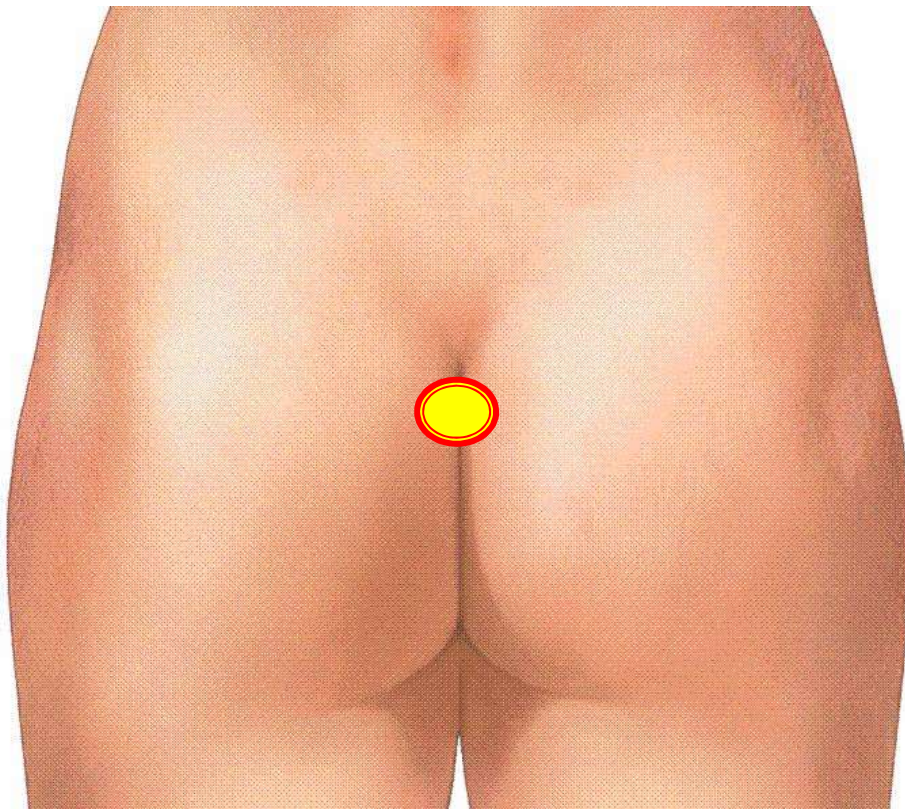

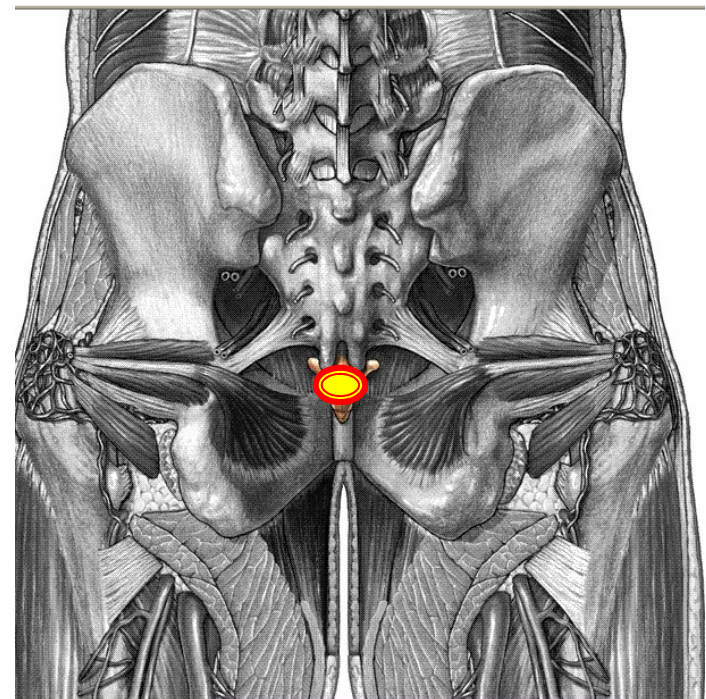

Coxis, final de la
columna

Sacro (1)



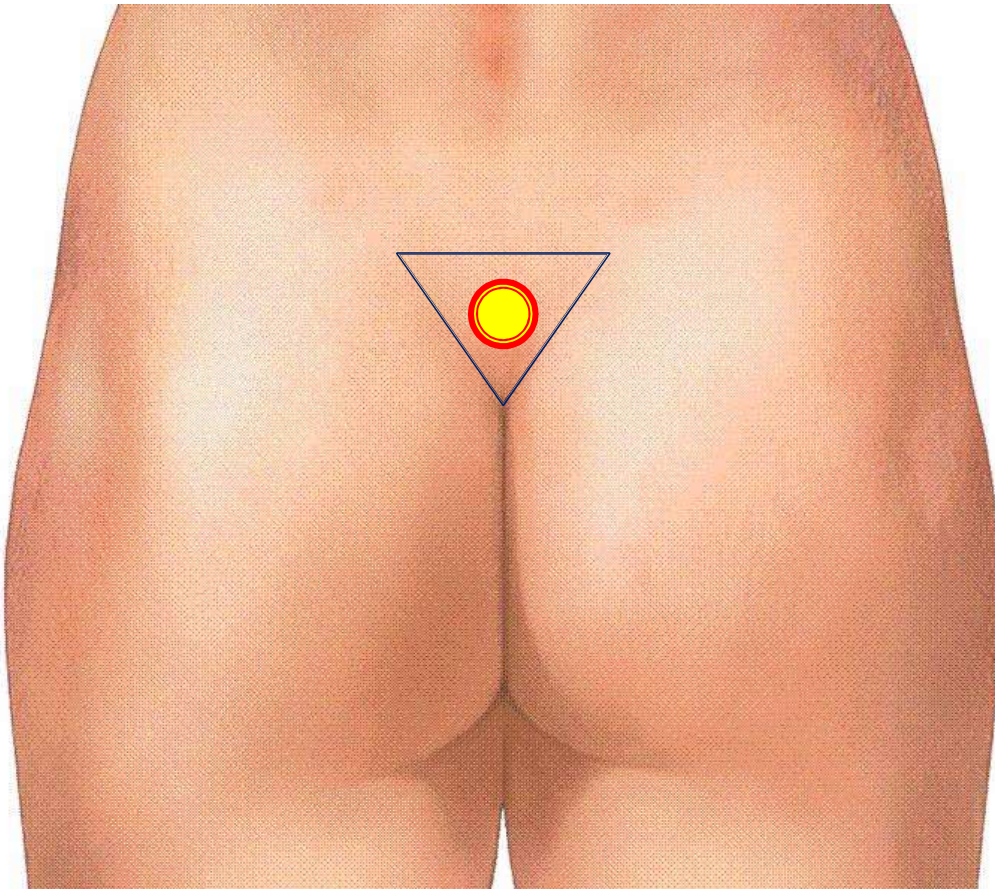

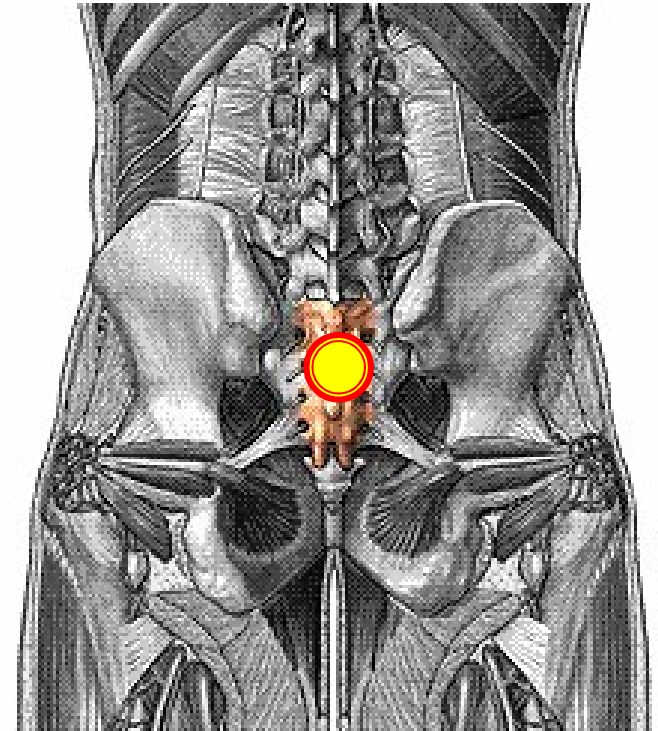

Sacro, en la mitad

--- Saco de Douglas (1)



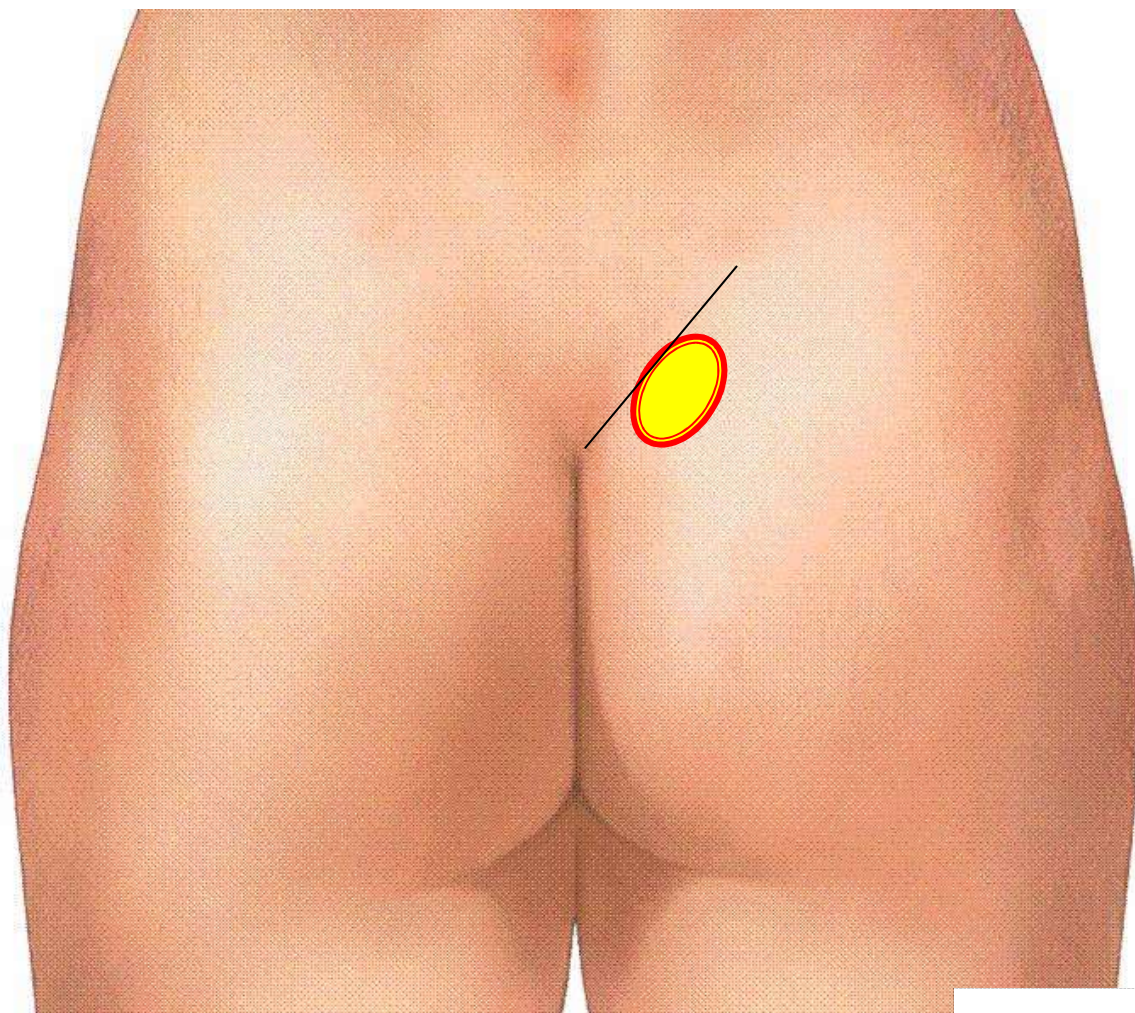

Al lado derecho
inferior del sacro

--- Lumbar 5 (1)



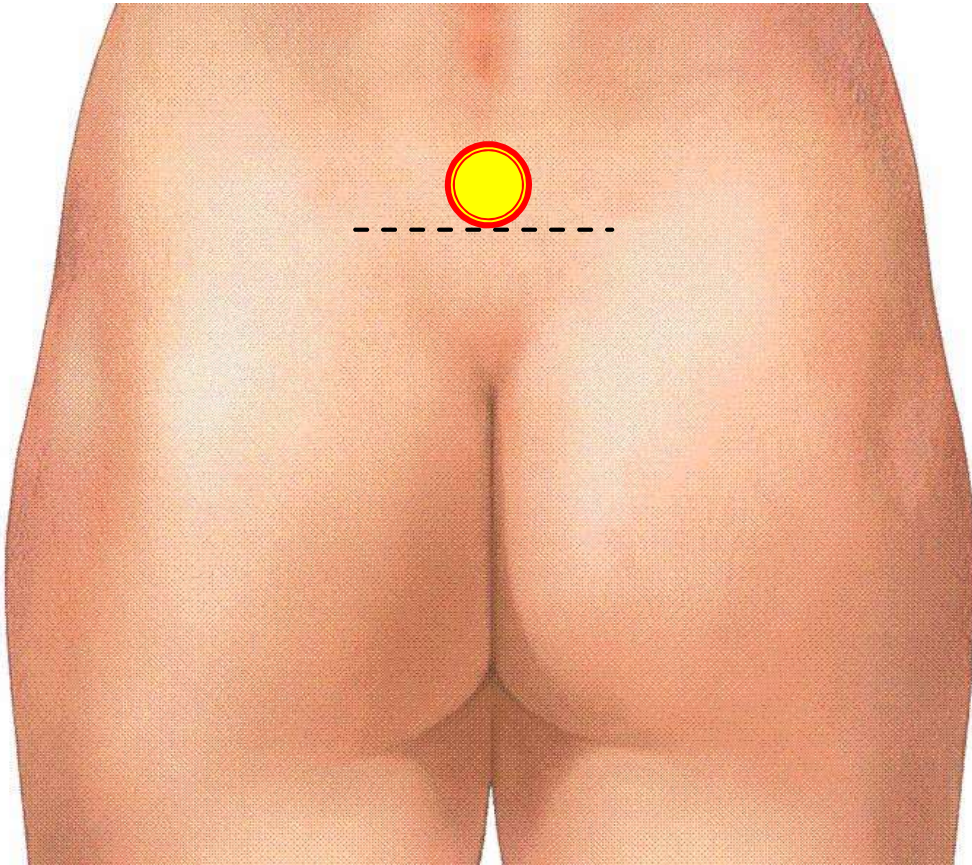

Vértebra lumbar 5,
sobre el sacro

— Lumbar 4 (1)



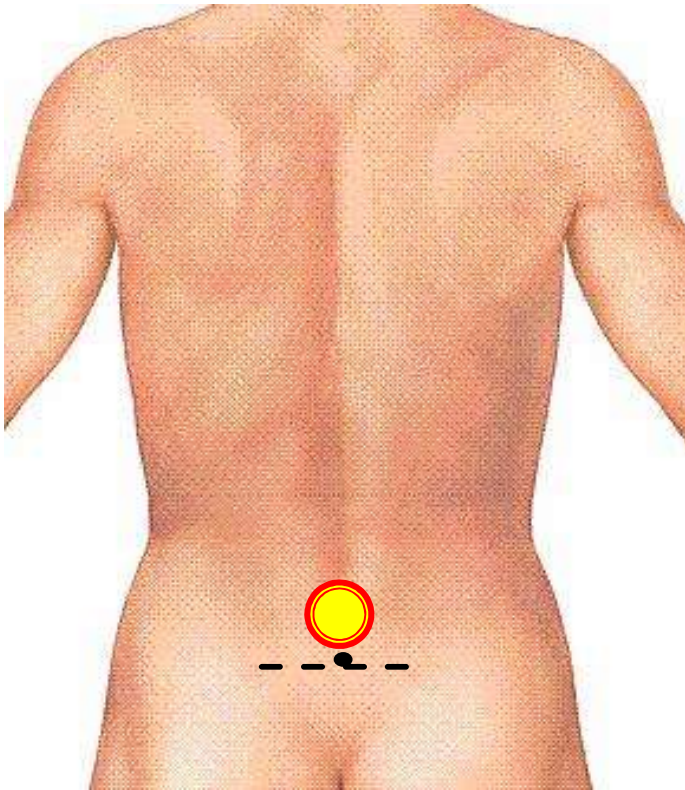

Vértebra lumbar 4,
sobre la lumbar 5

Inter Ilíaco (1)



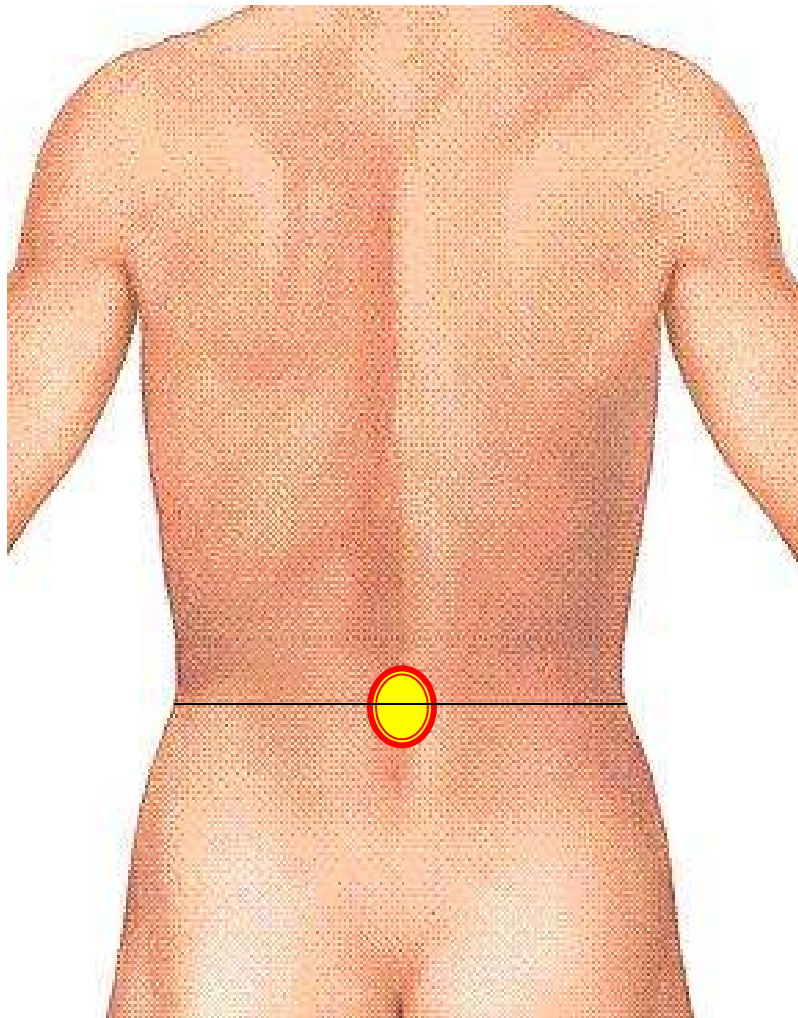

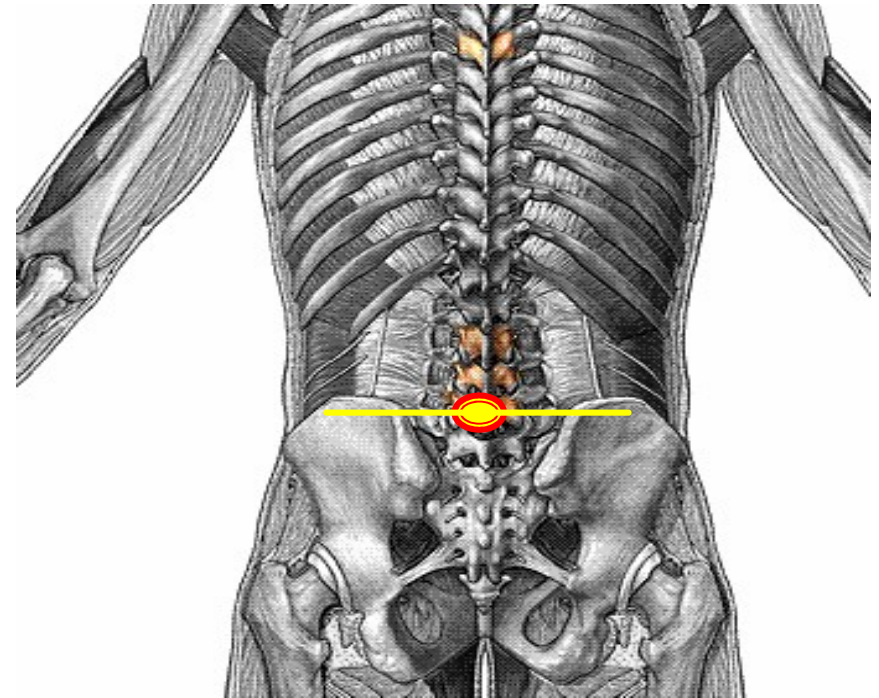

Vértebra lumbar 3, en
la línea media entre las
dos crestas ilíacas

Cáliz Renal (2)



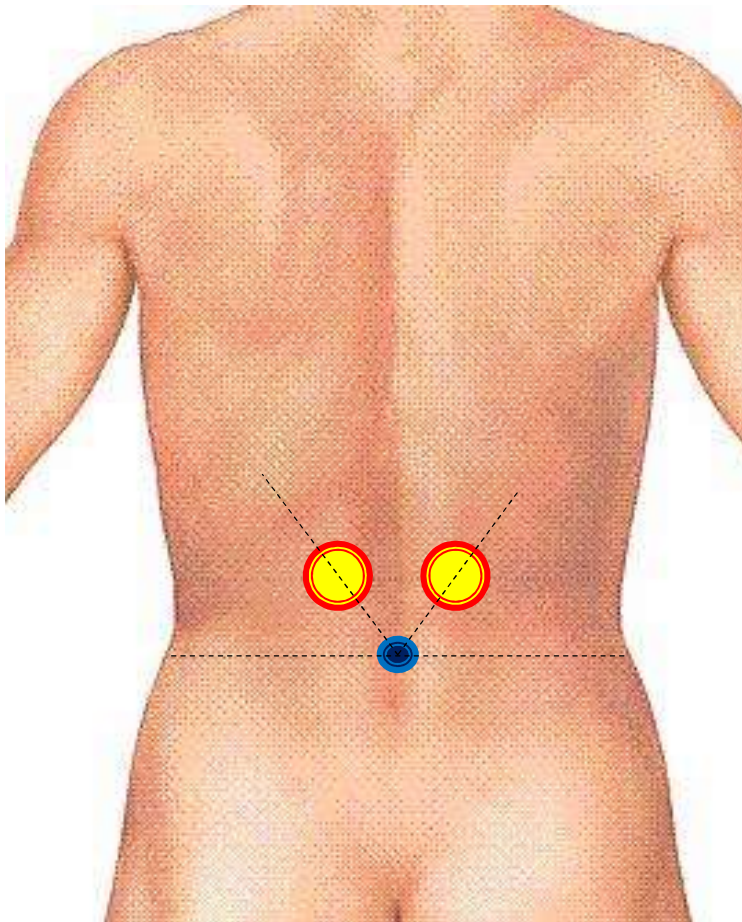

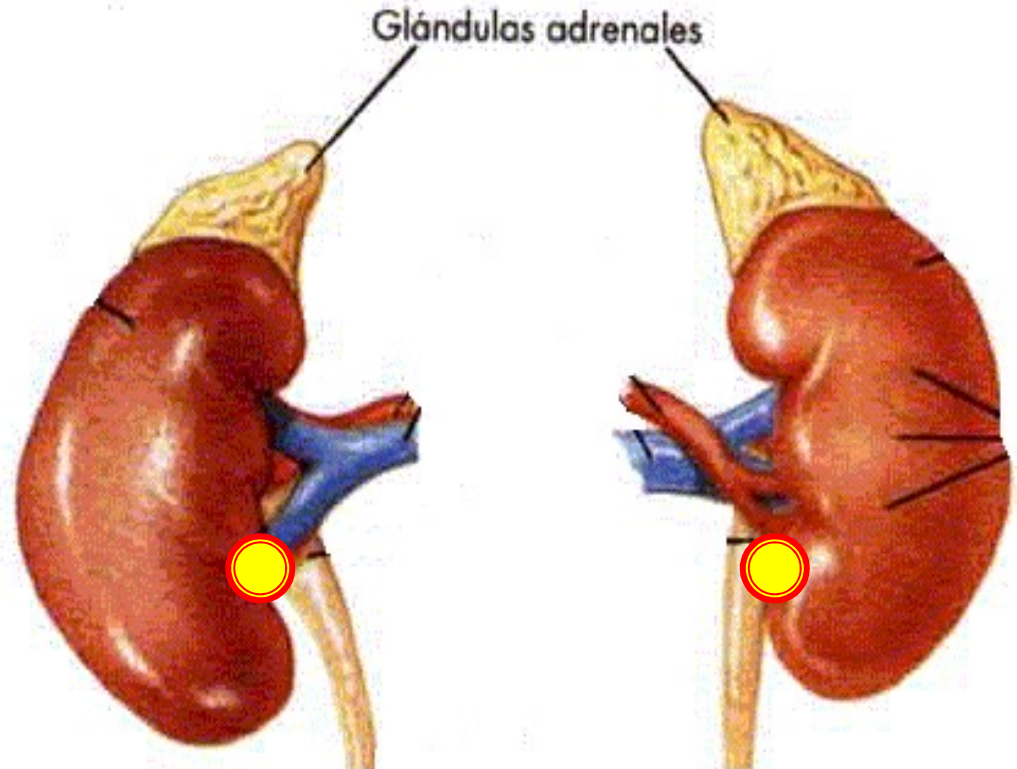

Parte interna inferior del riñón,
lugar que sale de la pelvis renal.

Riñón (2)



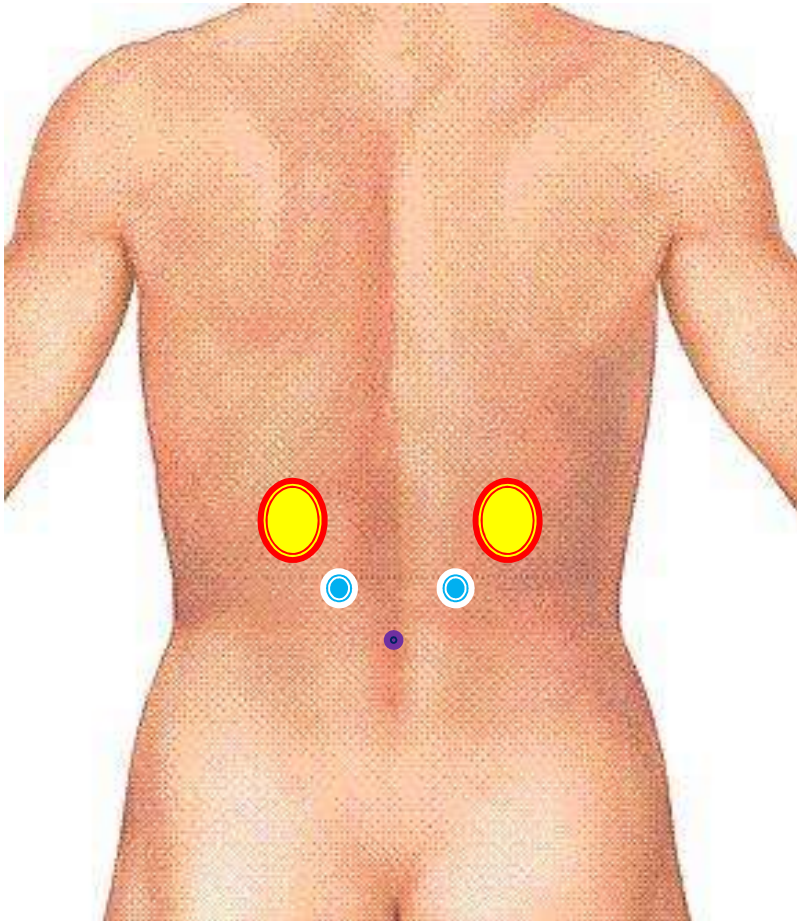

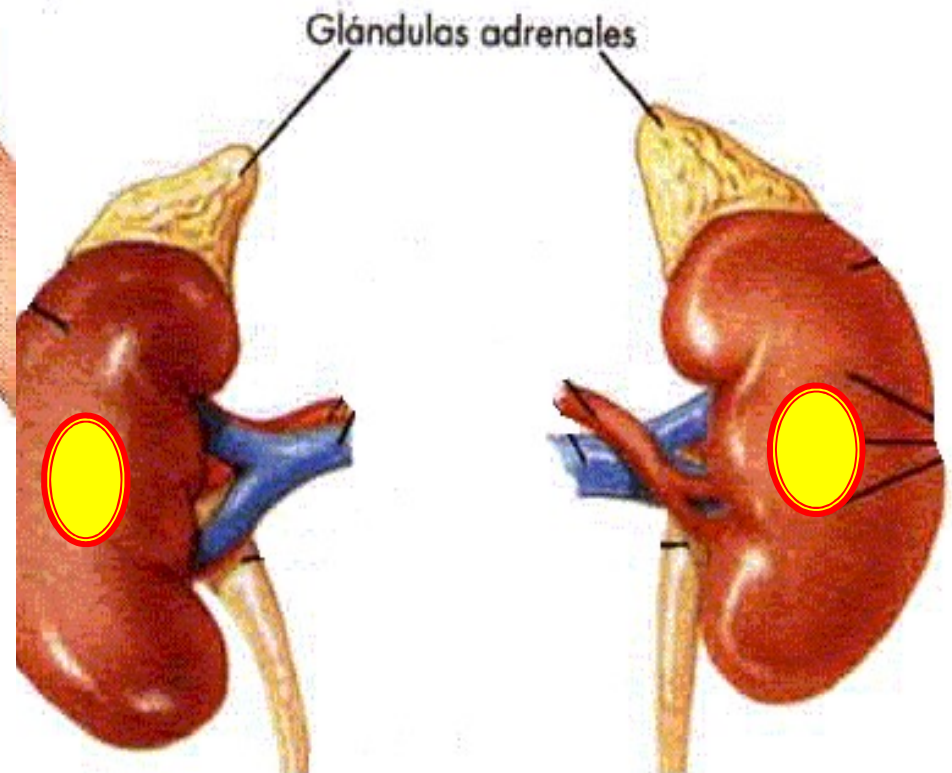

Riñón, a nivel de las
costillas flotantes

Cápsula Renal (2)



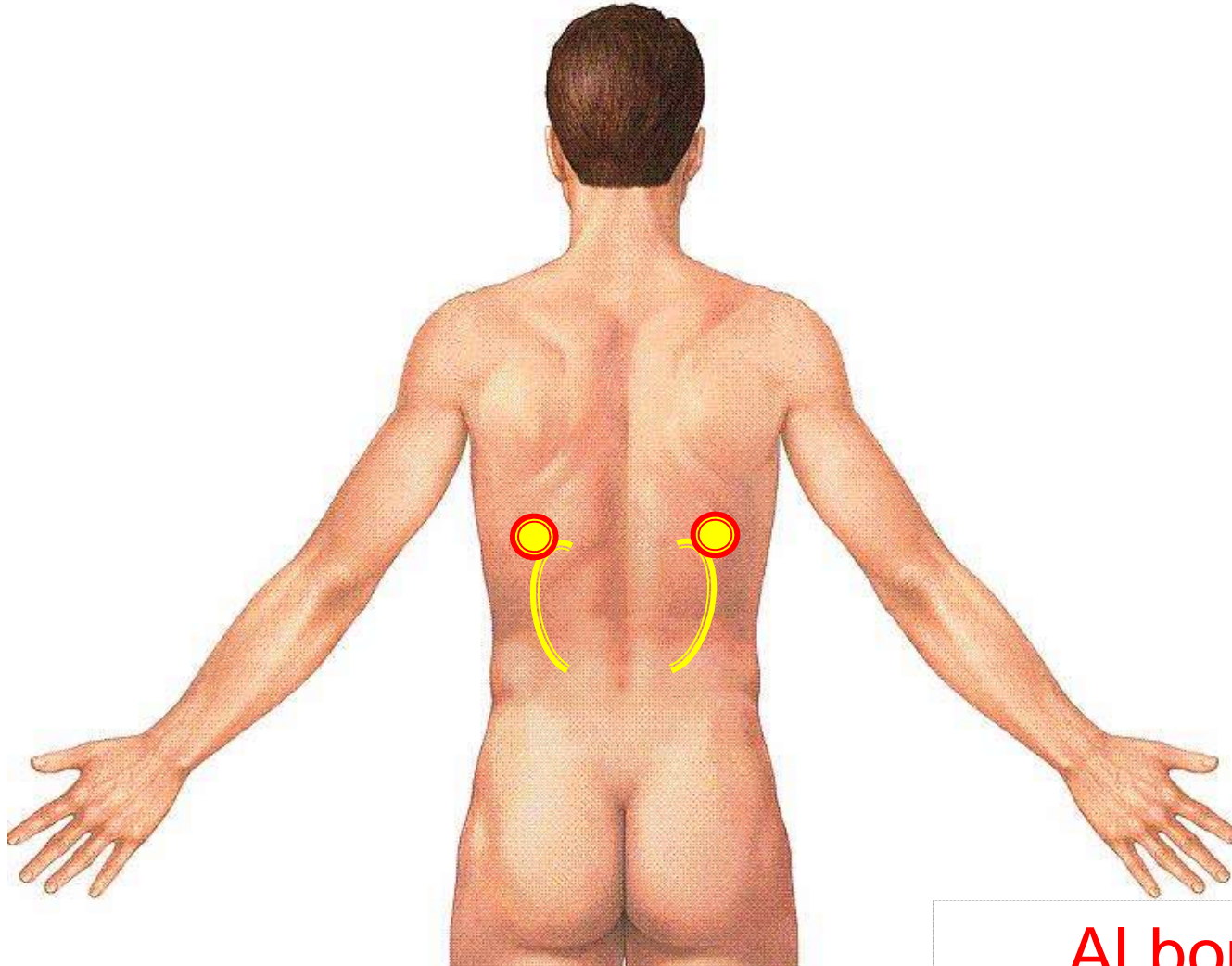

Dr. César Rivadeneira

Al borde renal
superior y externo

Supra Renal (1)



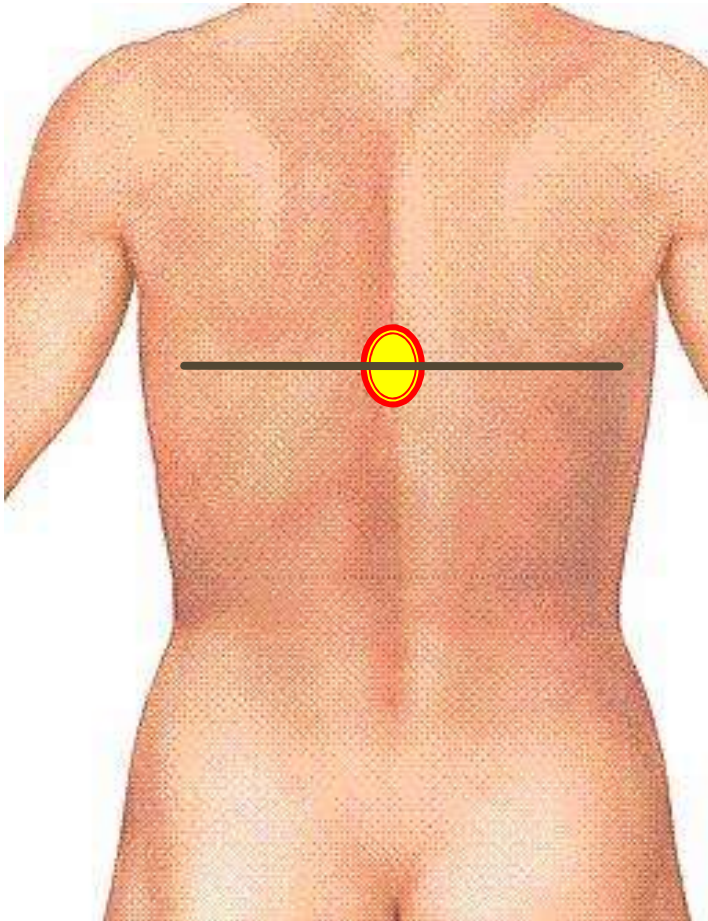

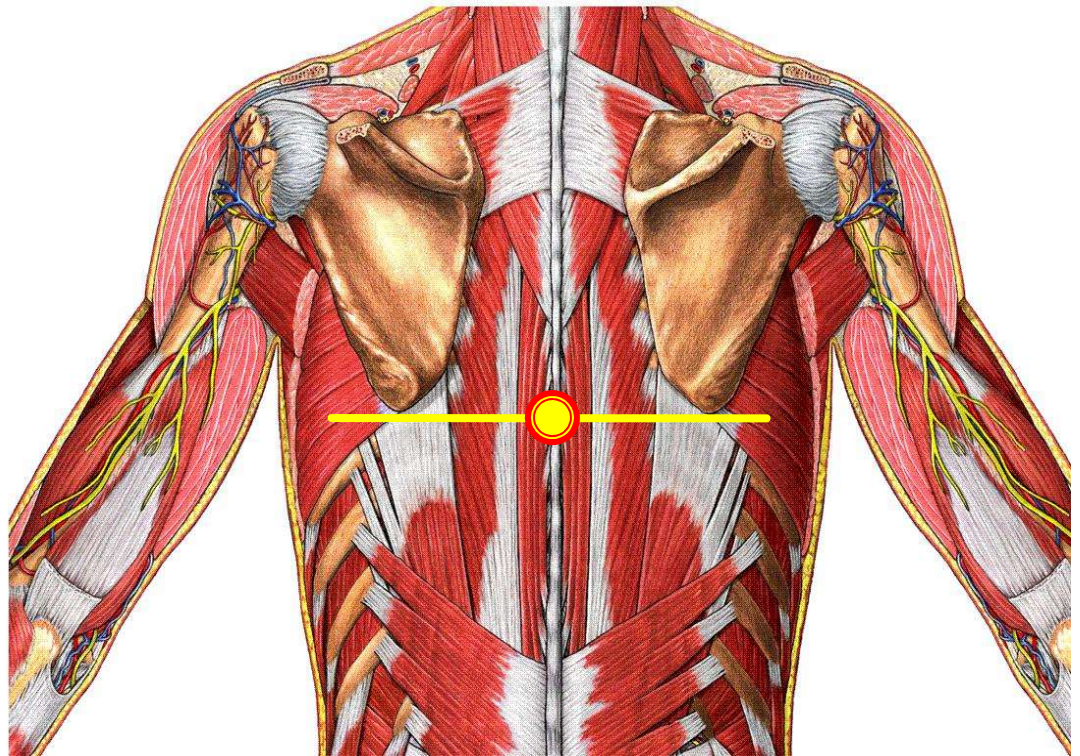

A nivel de la vértebra dorsal 7.

--- Cava (2)



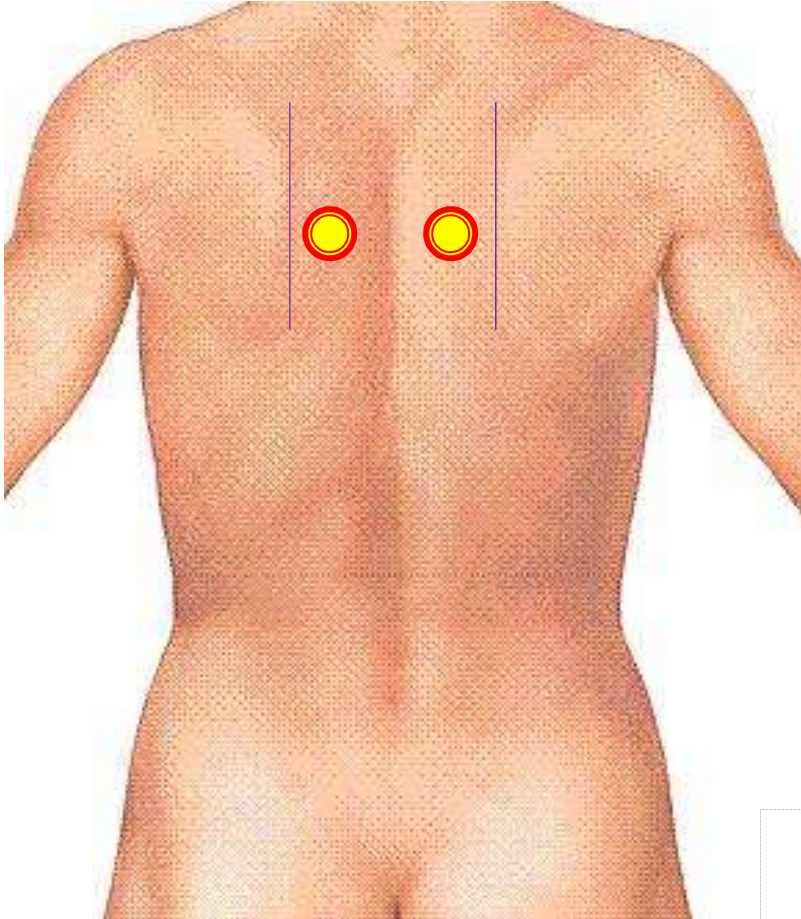

Entre las dos
escápulas, a cada lado
de la columna.

— Escápula (2)



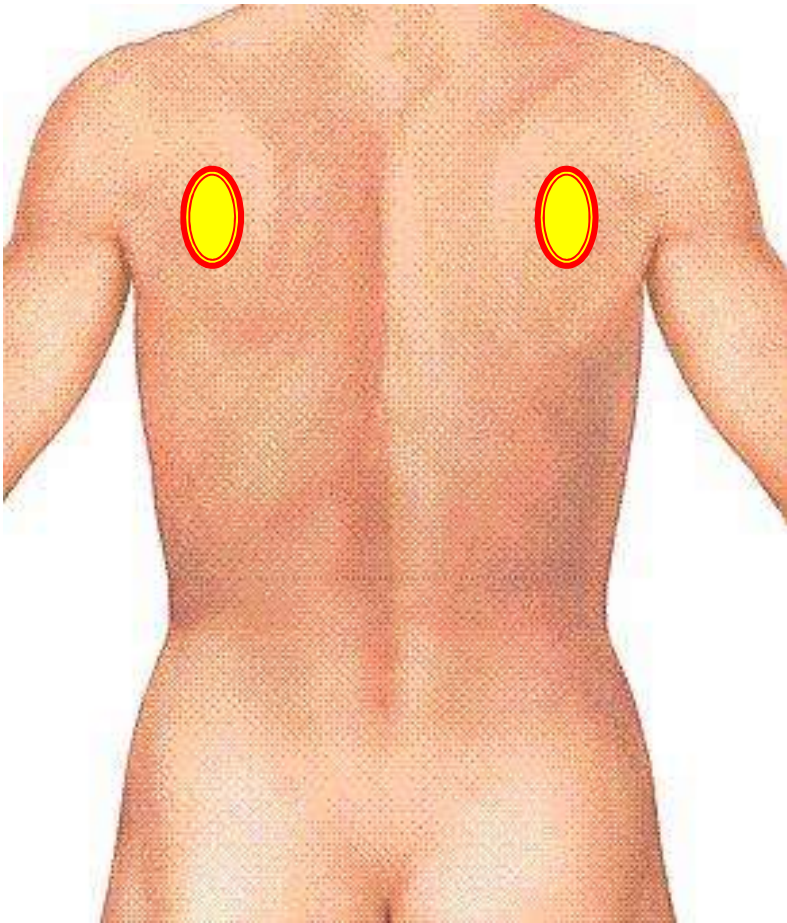

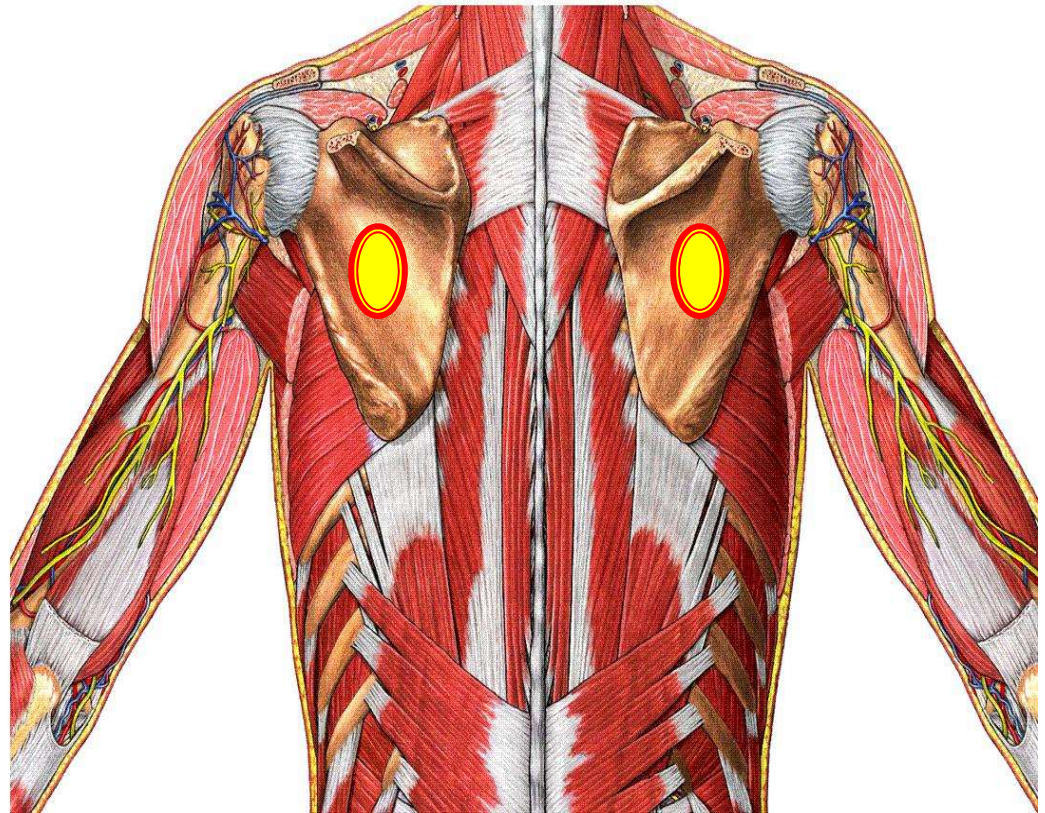

Encima de las
escápulas.

Dorsal Dos (2)



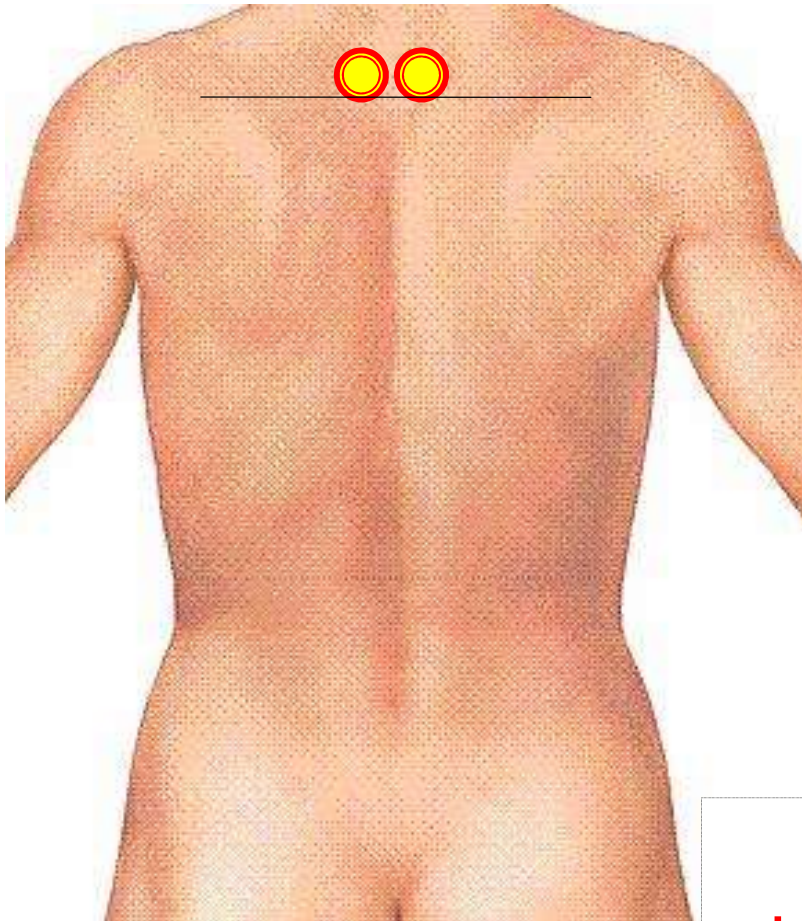

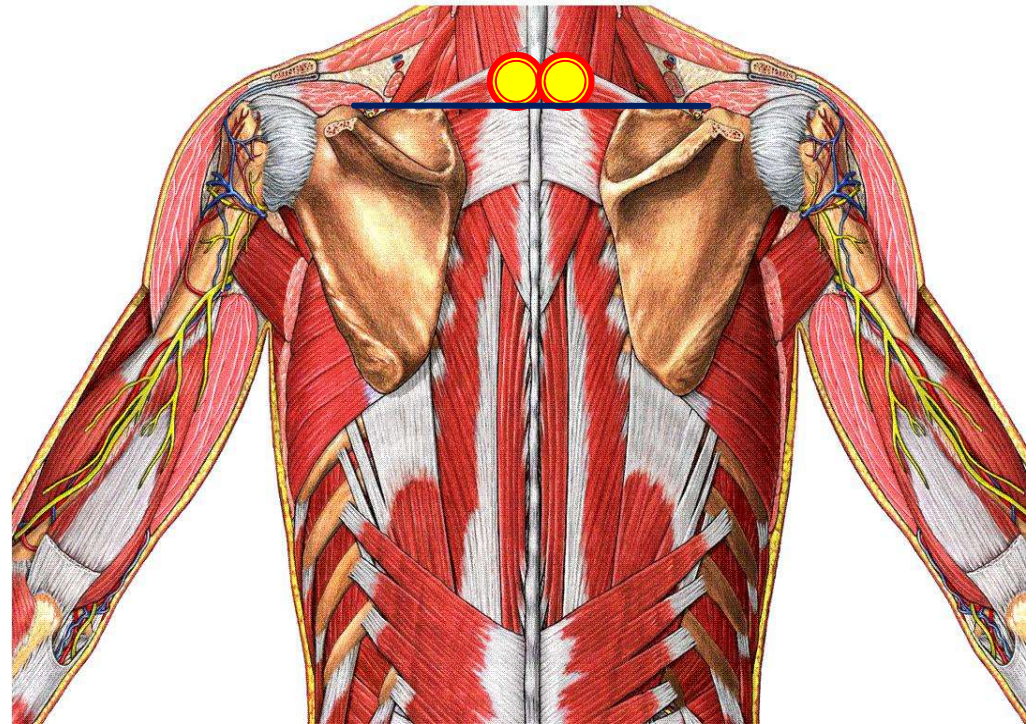

Sobre la línea
inter escapular superior a cada
lado de la columna

Pulmón (4)



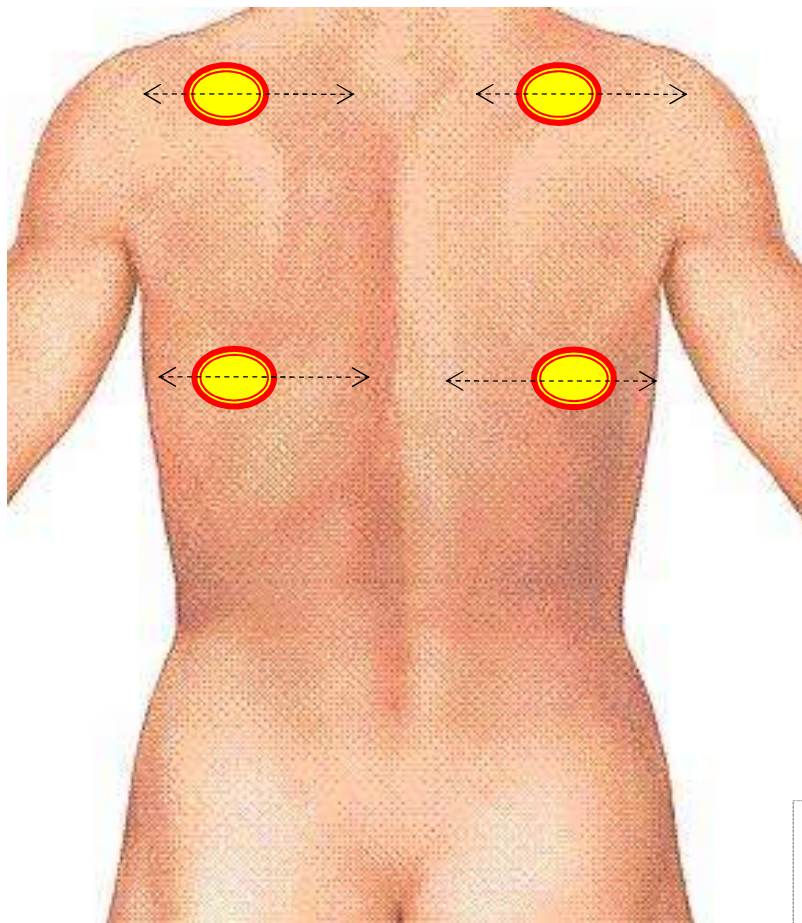

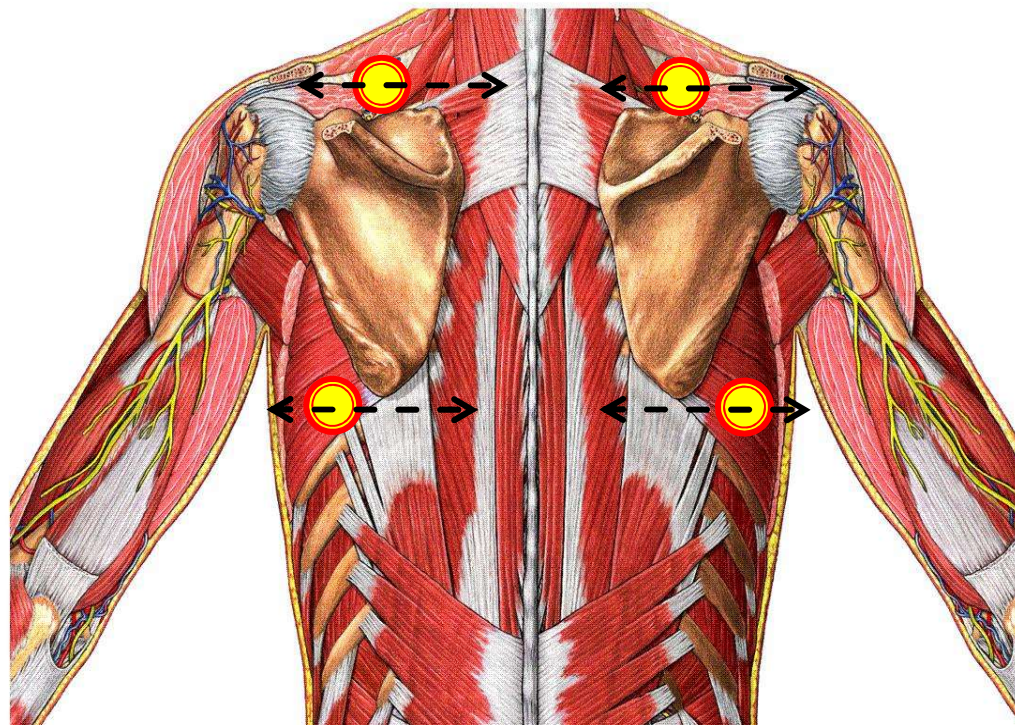

Sobre la escápula y bajo la
escápula, a cada lado

— 7a Cervical (1)



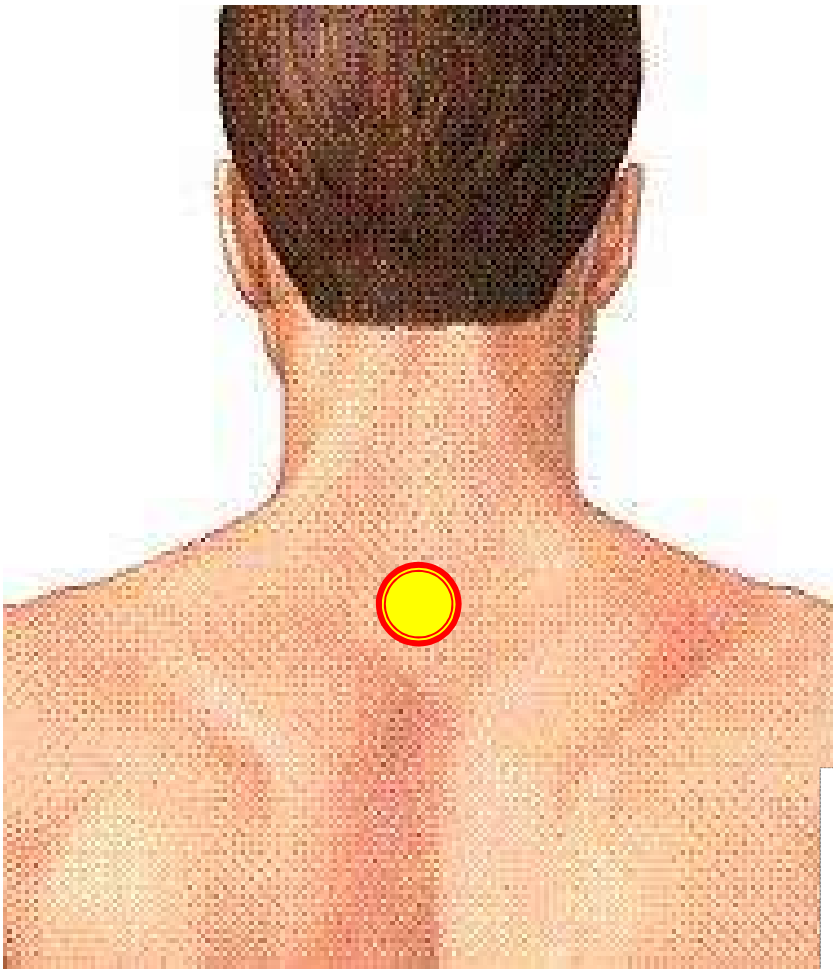

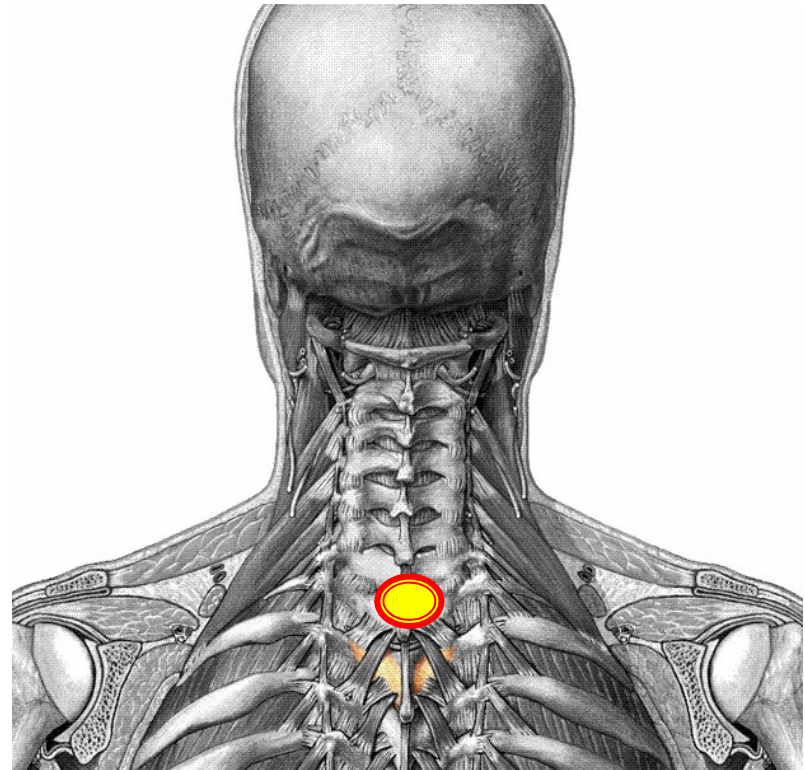

Parte más prominente al bajar la cabeza en la espalda, sobre la 7a cervical.

Cuello (2)



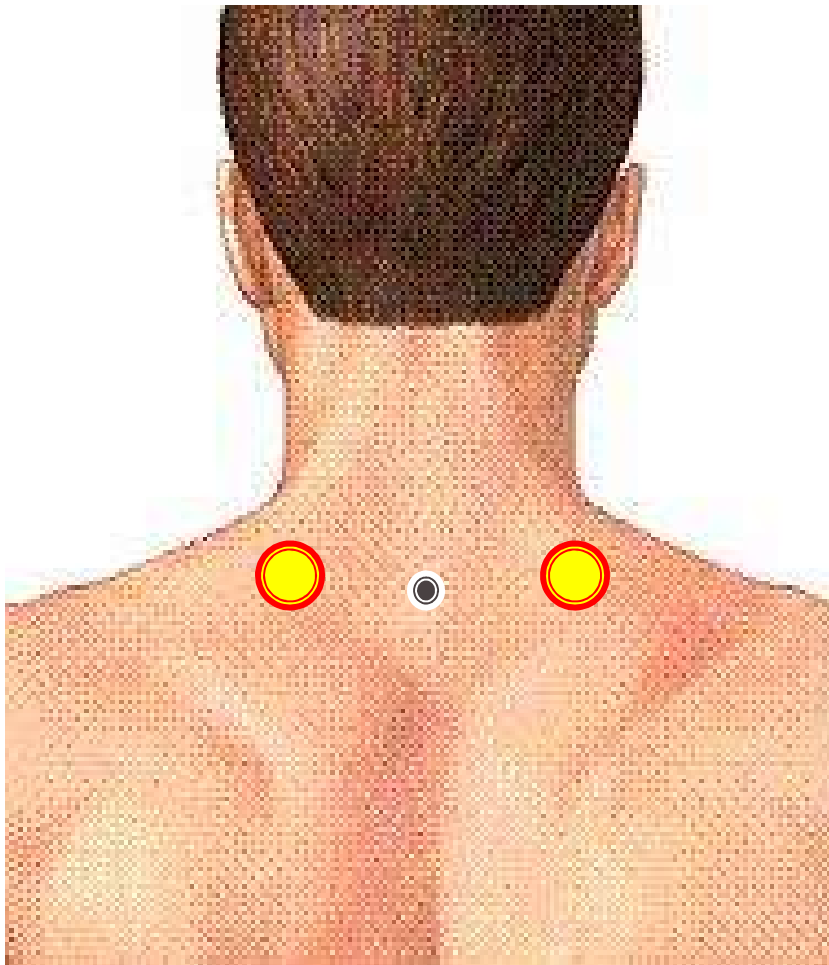

A los lados de la 7a
cervical.

Columna Toda (?)



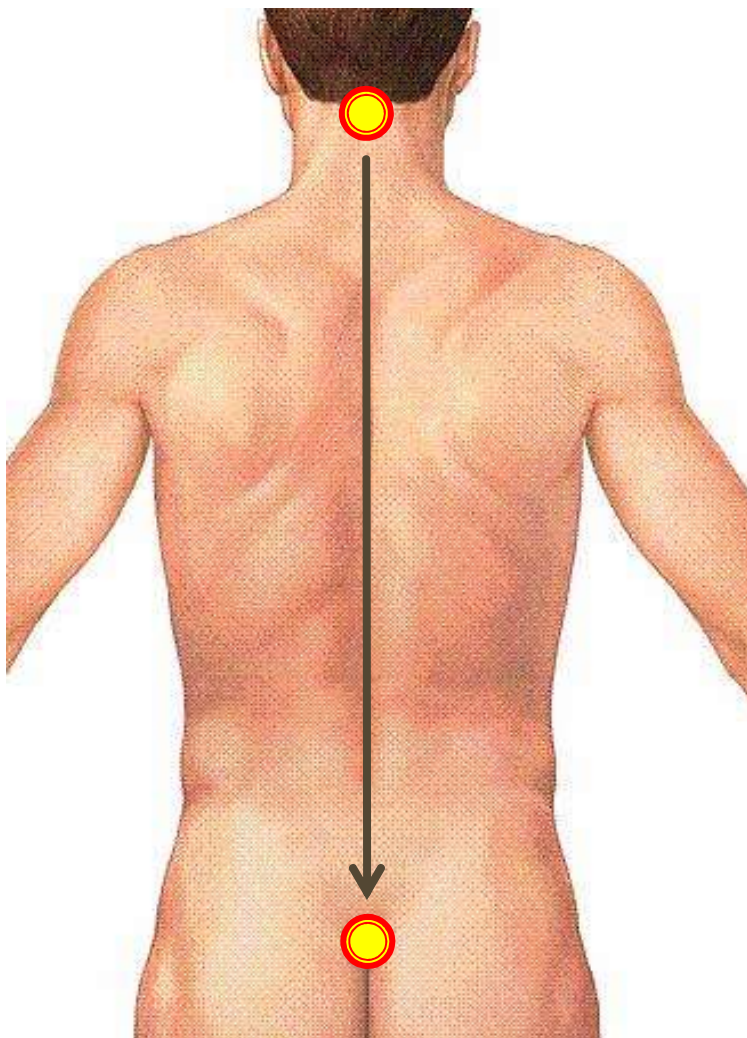

Iniciar desde cervical
hasta coxis.

—— Columna Toda (?)



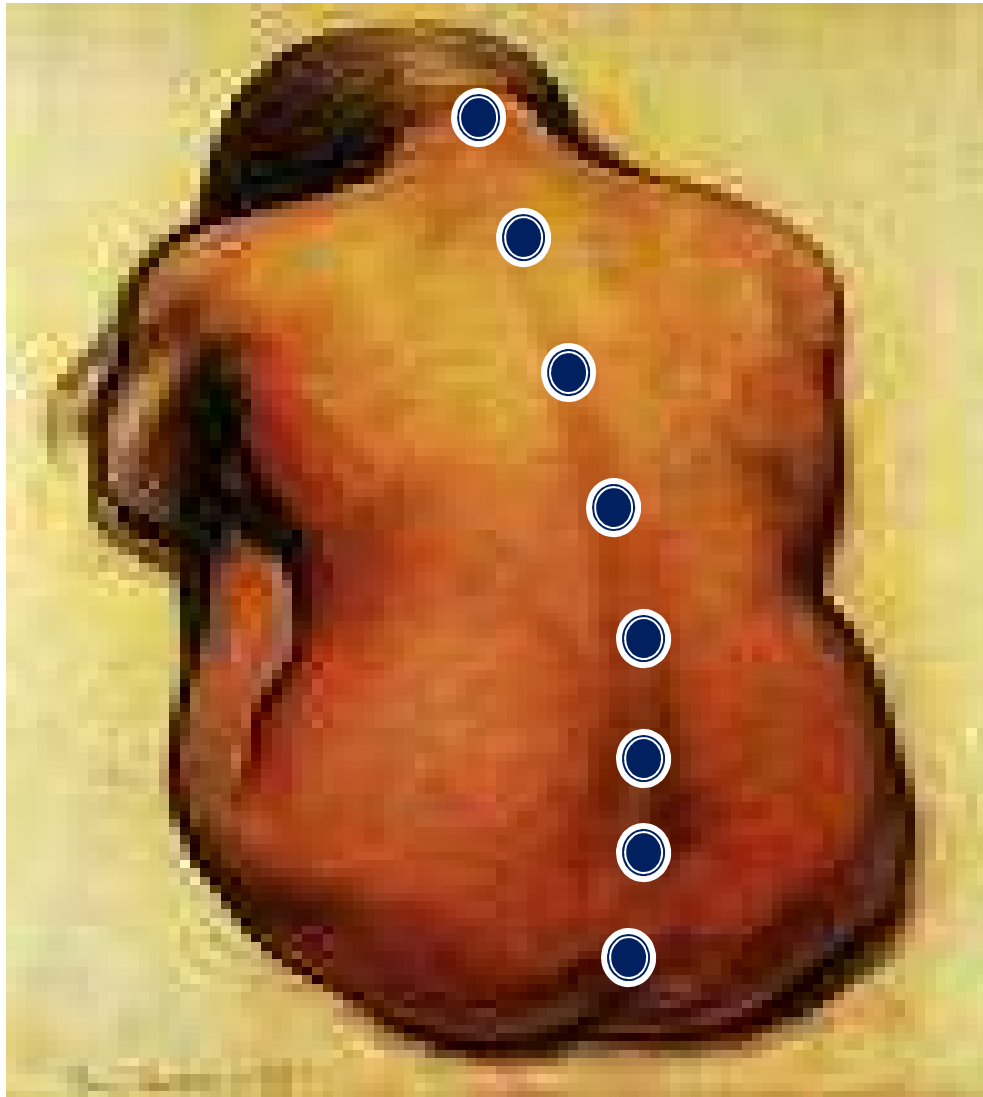

32 PUNTOS +



Dr. César Rivadeneira

ESPALDA

Dr. César Rivadeneira



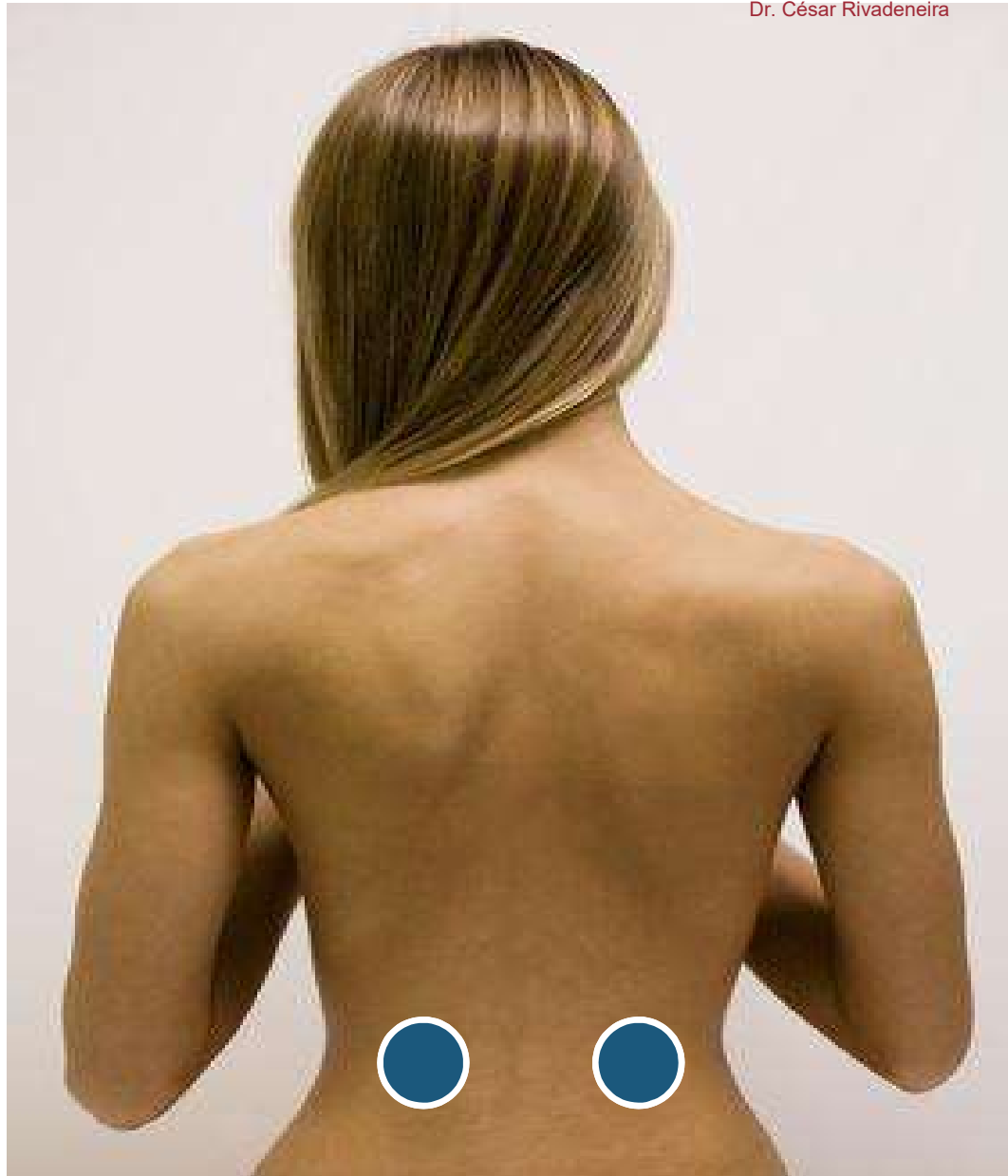

**CUADRADO
LUMBAR**



SACRO

**SACO DE
DOUGLAS**

**LUMBAR
5ta**

**LUMBAR
4ta**



B

INTER ILIACA

RIÑÓN

CALIZ RENAL

**CÁPSULA
RENAL**

SUPRARENAL

CAVA



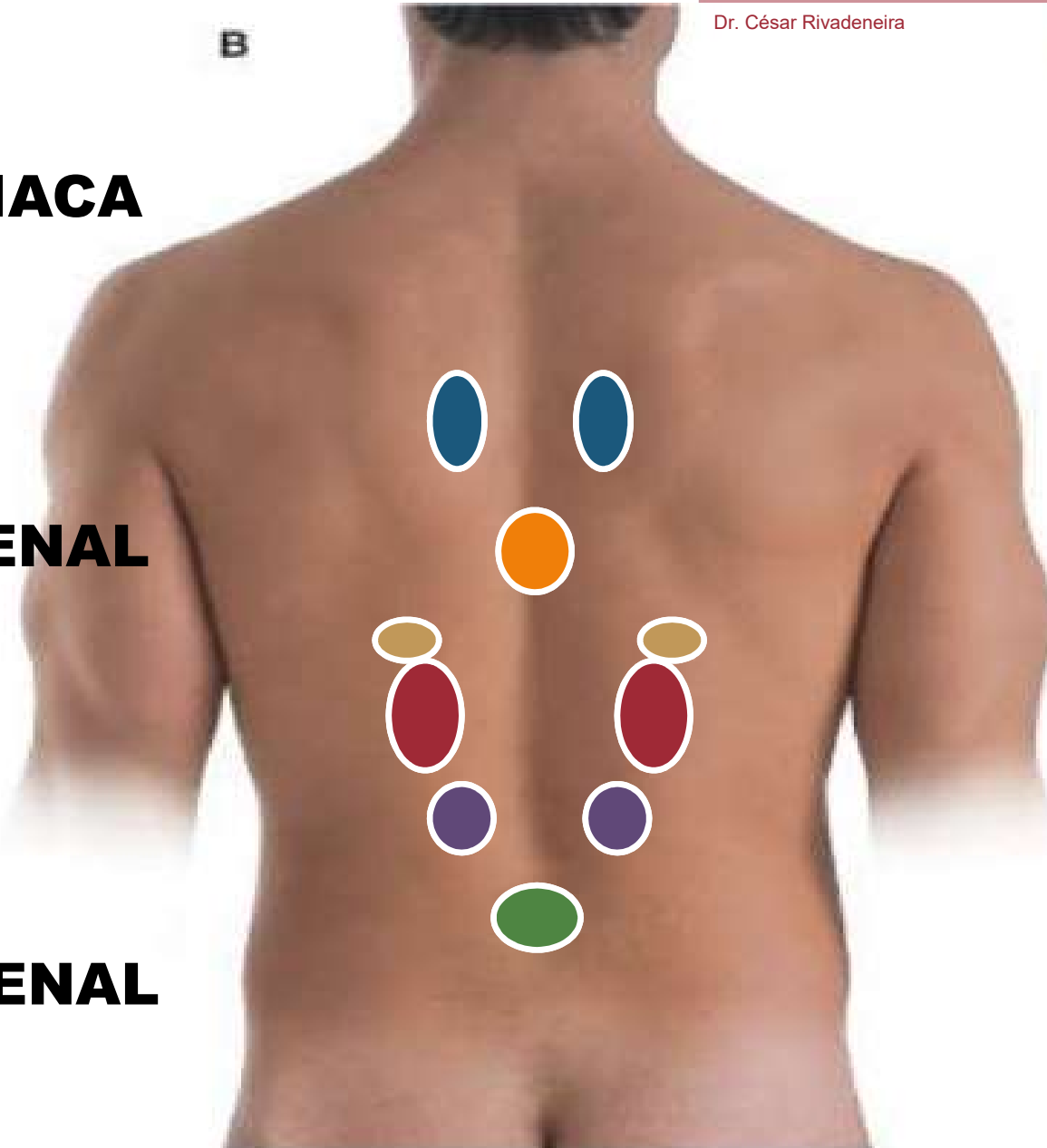

ESCAPULA

DORSAL DOS

7ma CERVICAL

CUELLO

**TODA LA
COLUMNA**



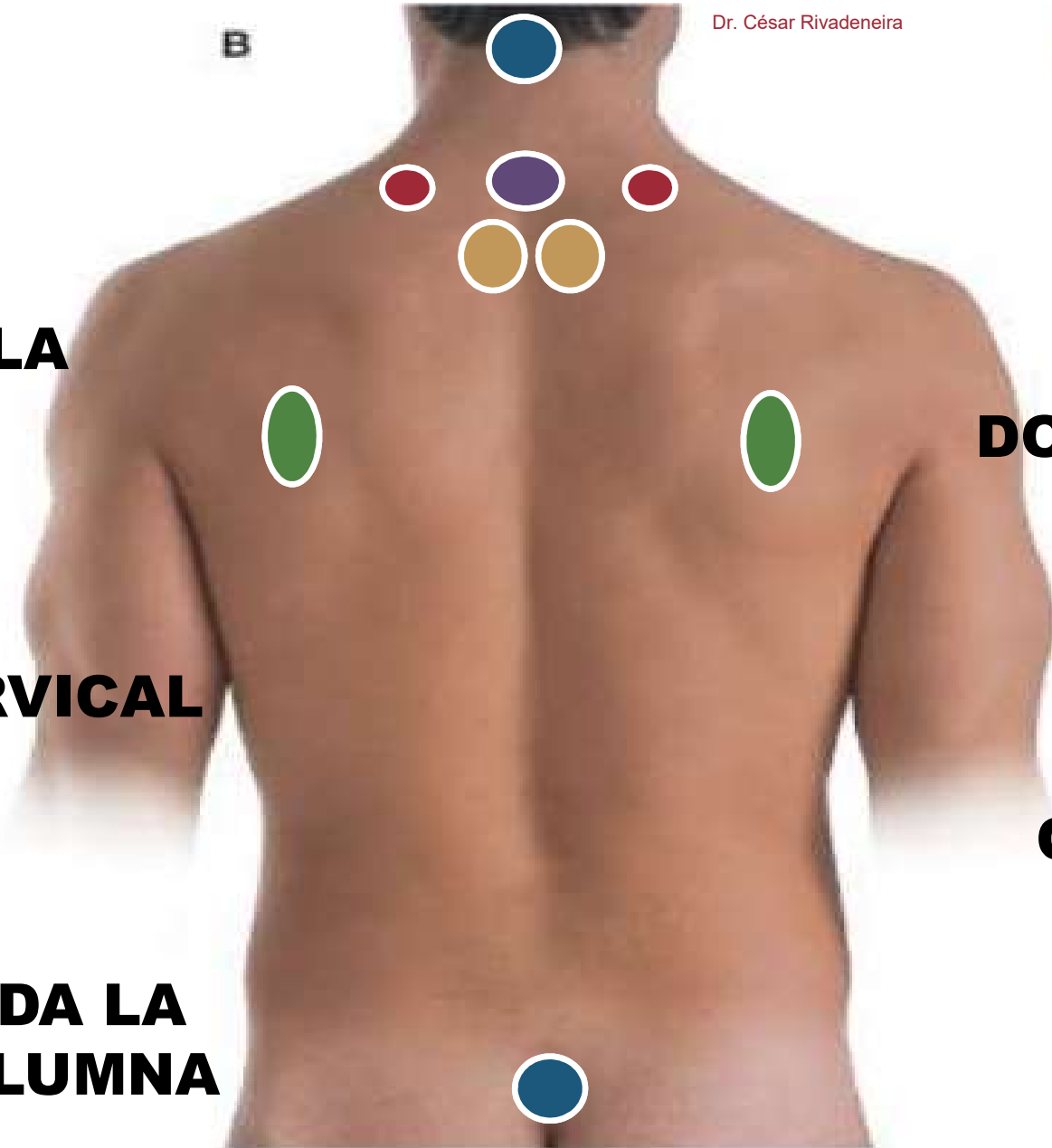

B

Dr. César Rivadeneira



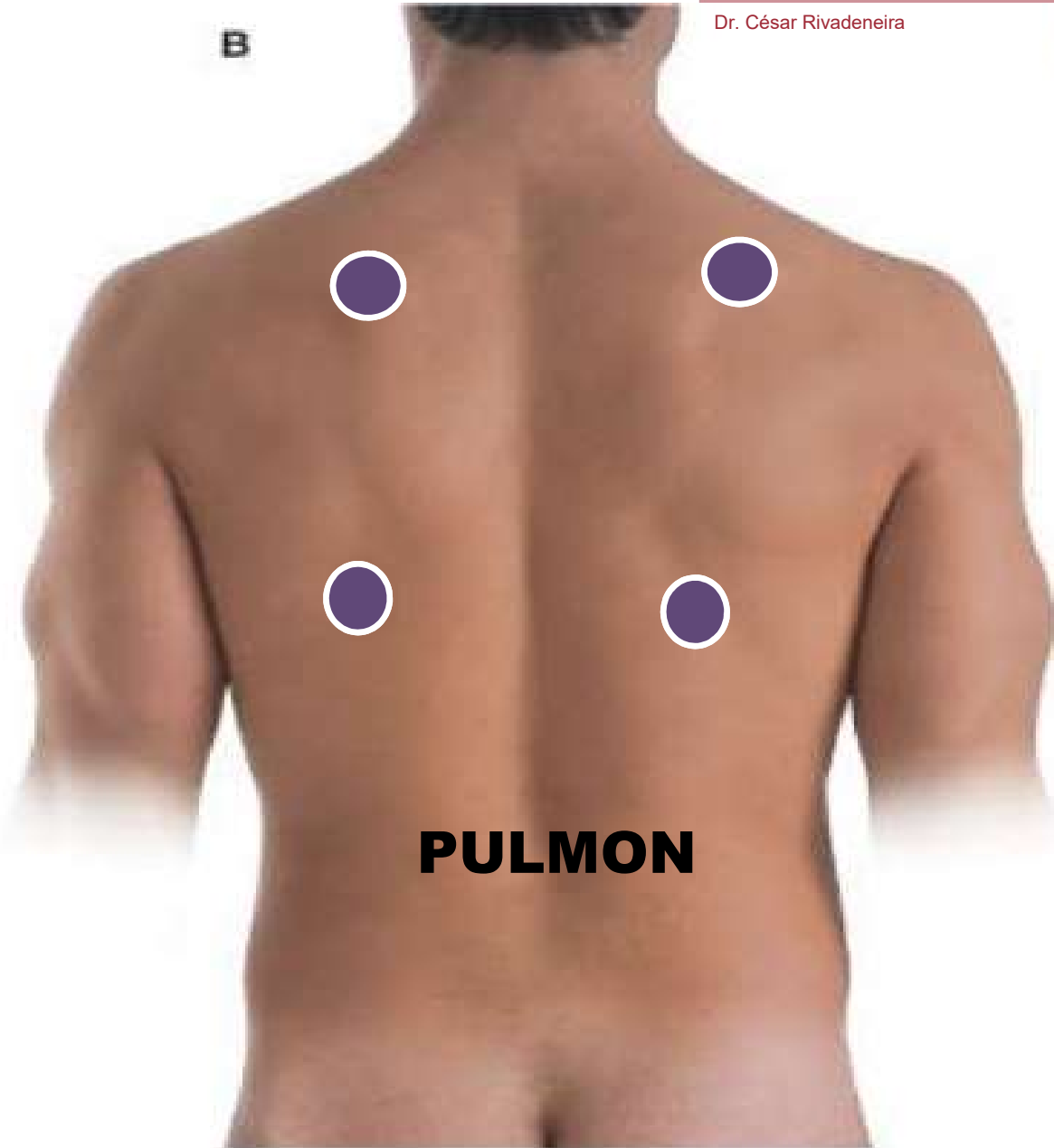

PULMON

ESPALDA



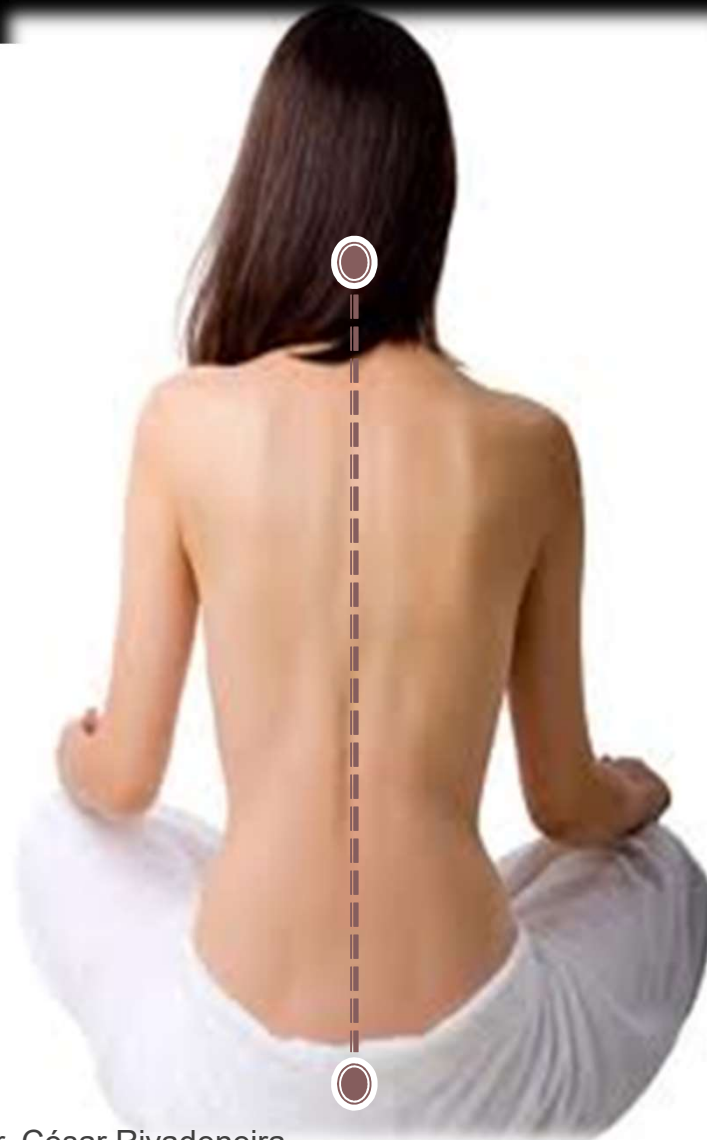

**TODA LA
COLUMNNA**



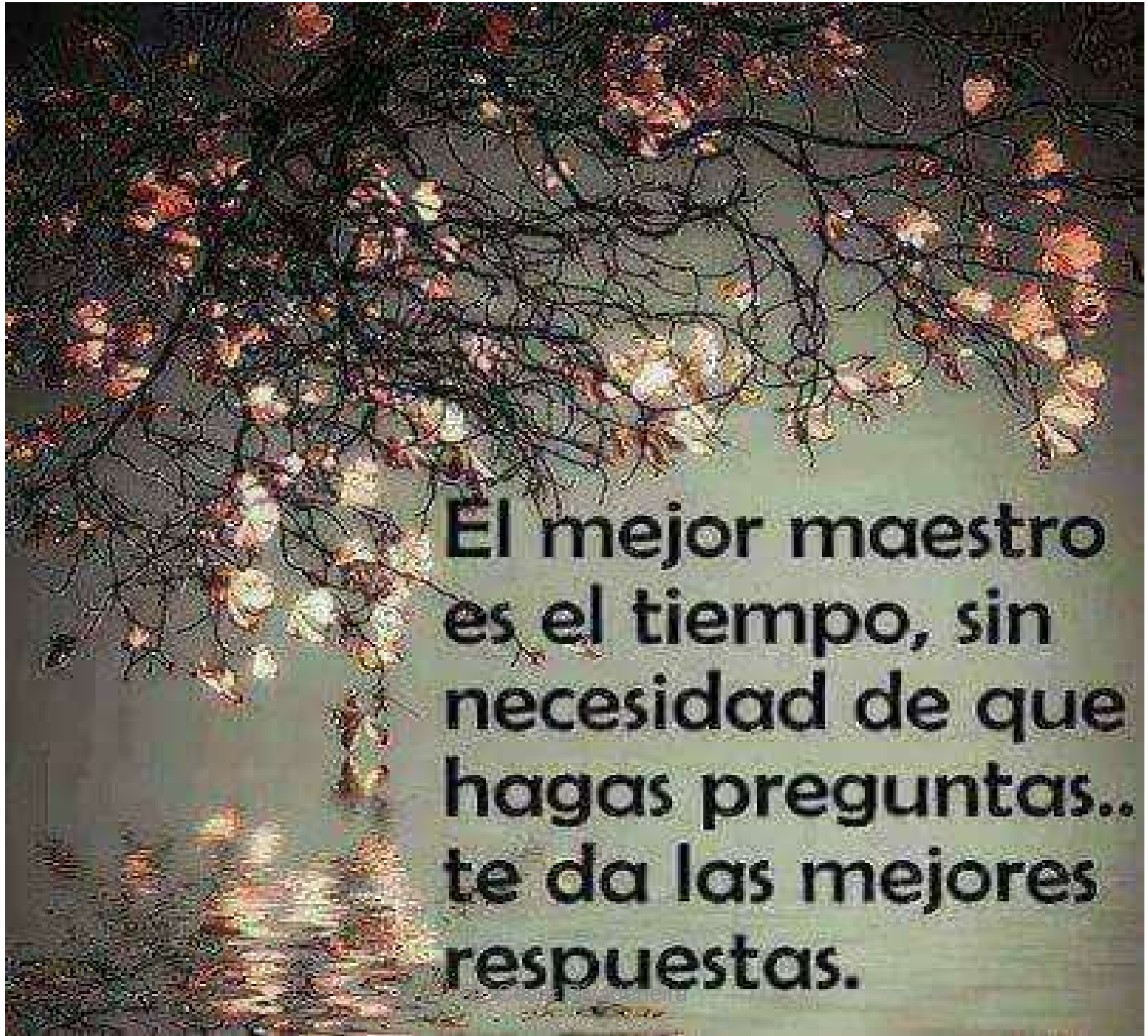

**El mejor maestro
es el tiempo, sin
necesidad de que
hagas preguntas..
te da las mejores
respuestas.**