***PUNTOS
BIOMAGNÉTICOS***

Tórax

Dr. César Rivadeneira

— Mediastino 1 – 2 (2)



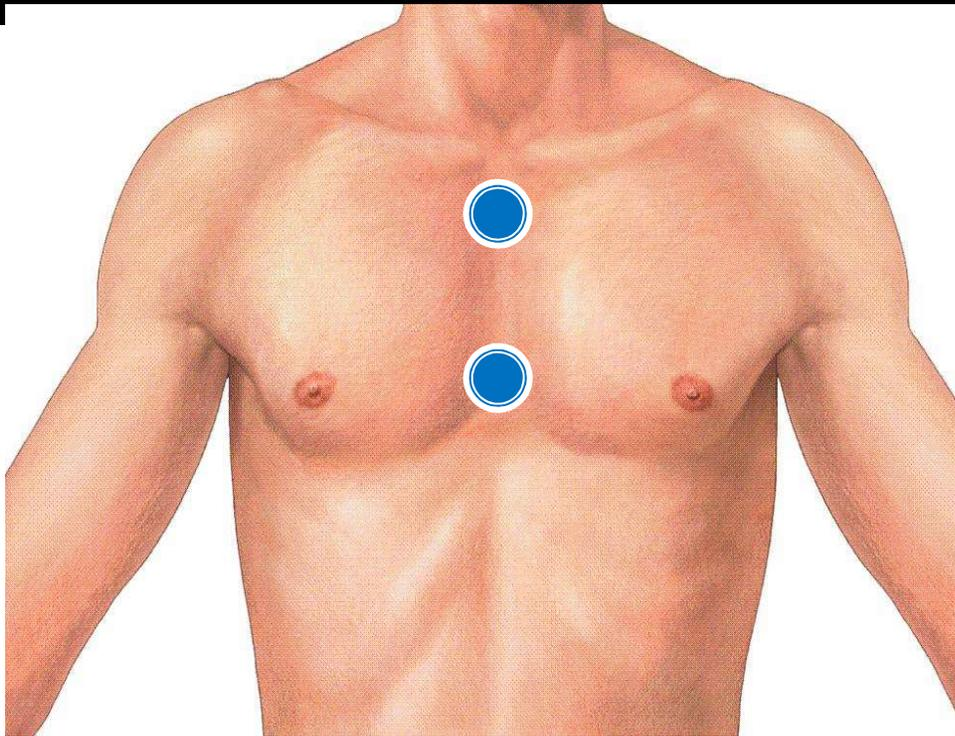

Hay dos:

1. Mango esternón.
2. En el cuerpo del esternón en medio de las tetillas, o de las mamas.

Timo

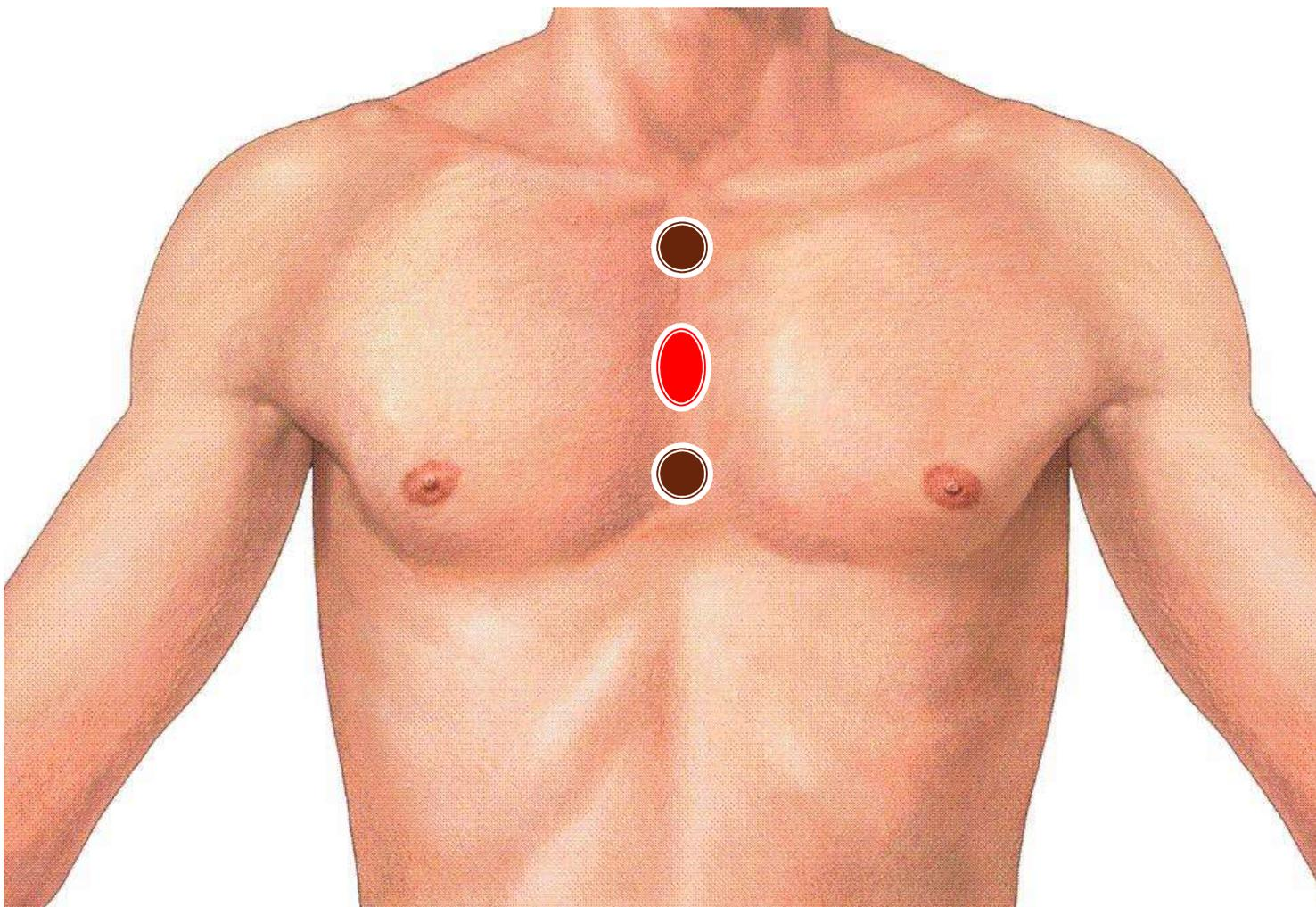

Cardias (1)



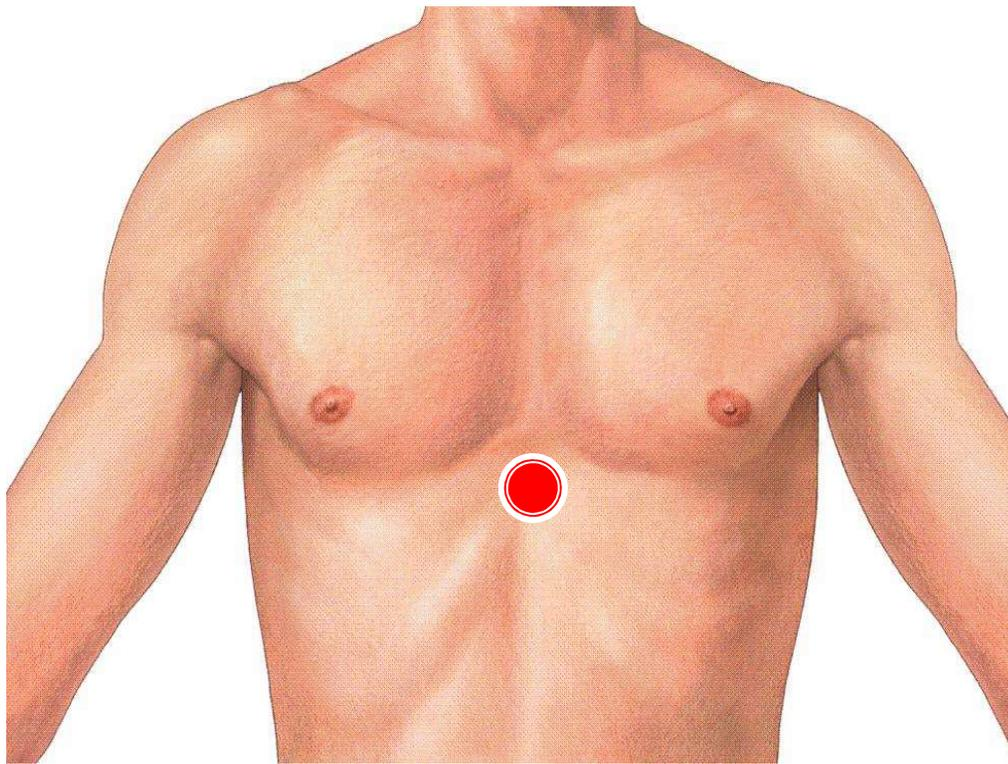

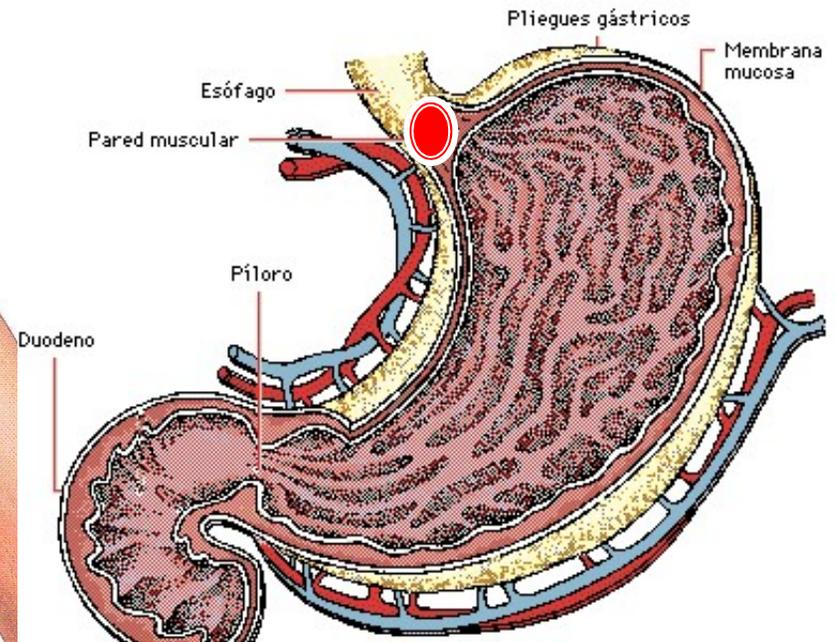

Antes de la apófisis xifoides del esternón.

Condral (2)



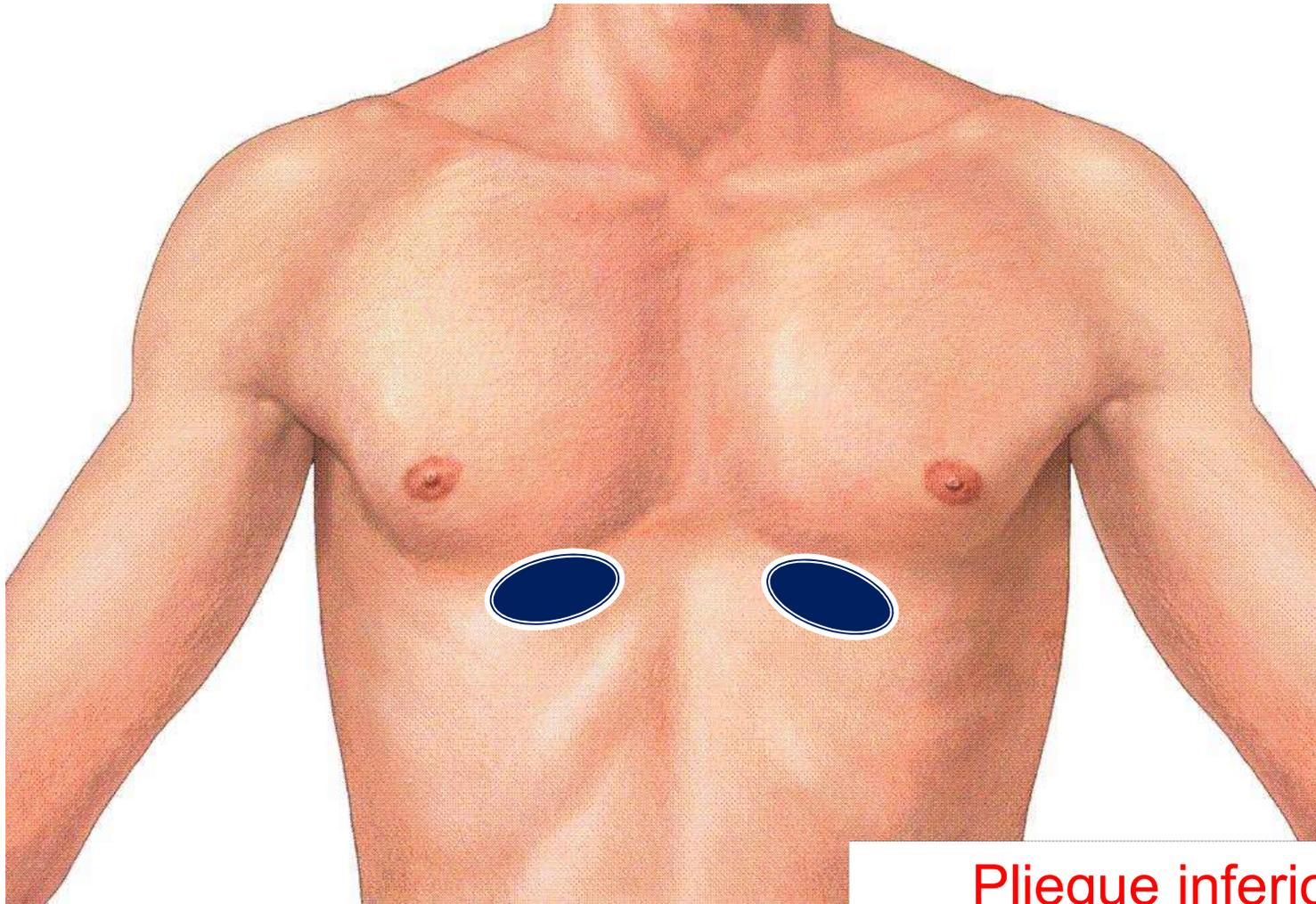

Pliegue inferior de los
pectorales o de las mamas

Pericardio (2)



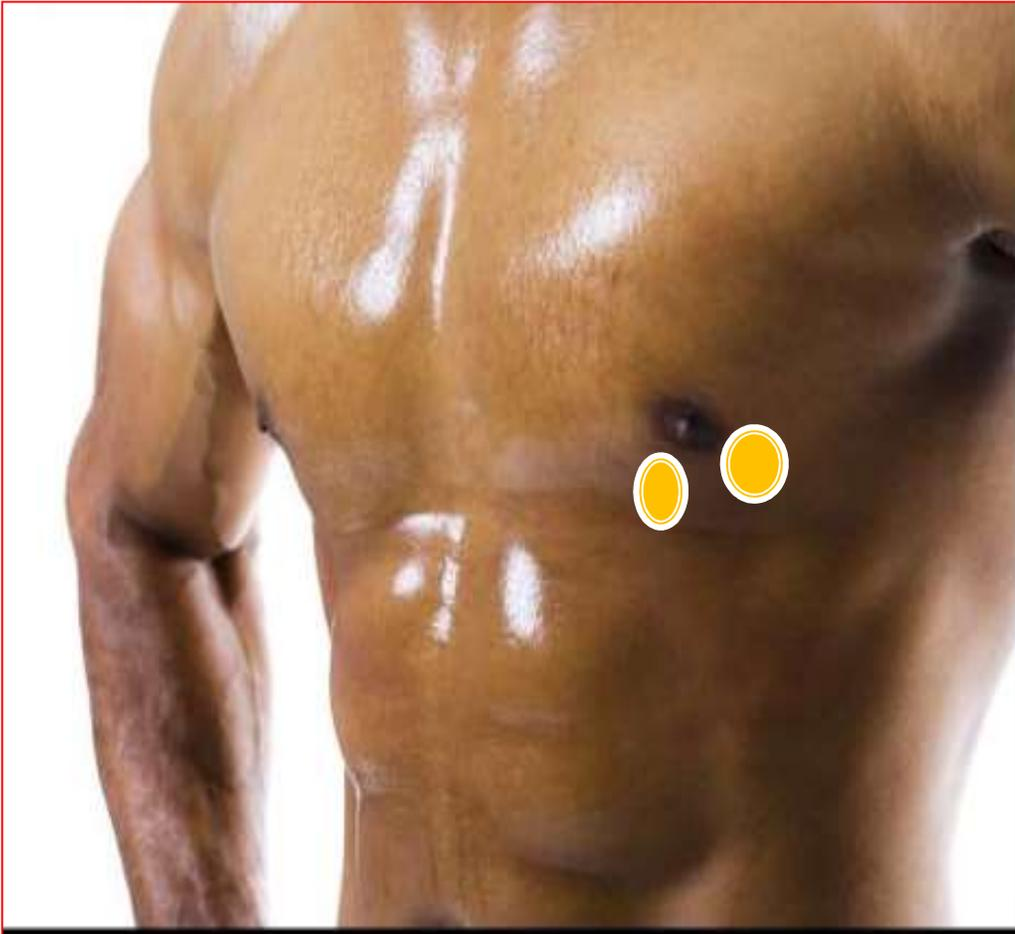

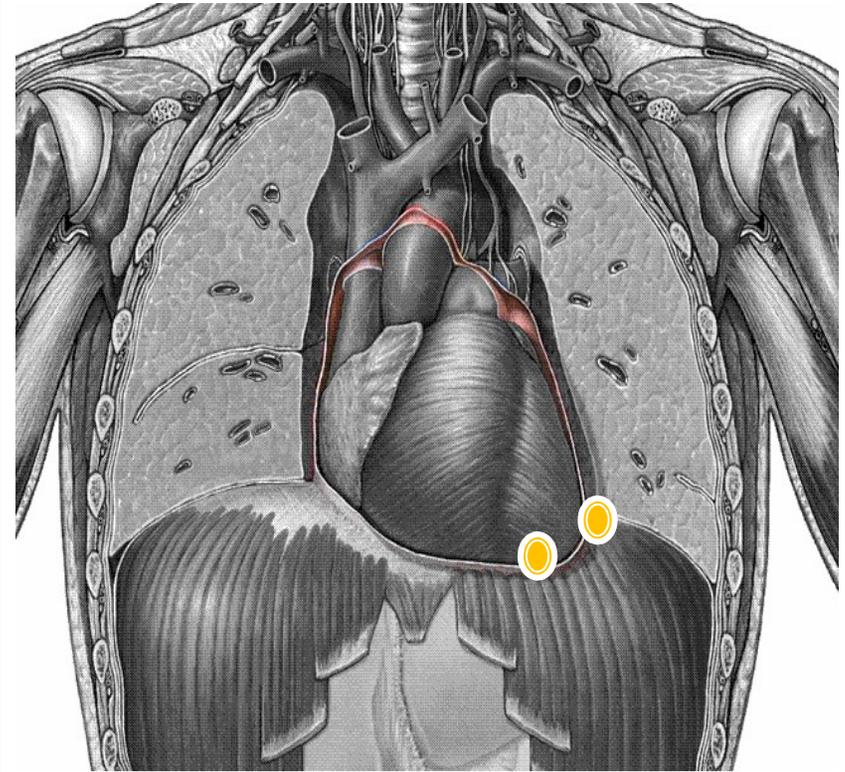

Hay dos:
En la punta del corazón

Coronarias (1)



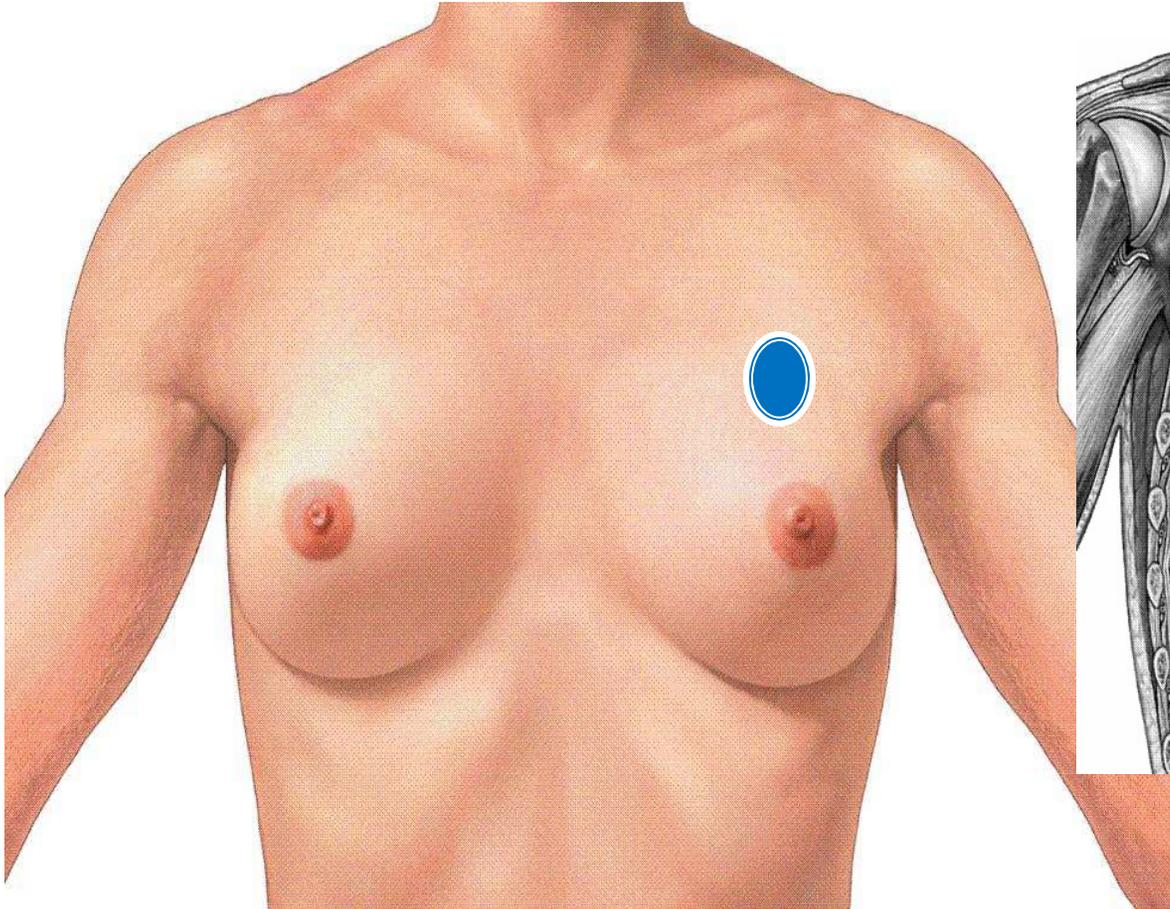

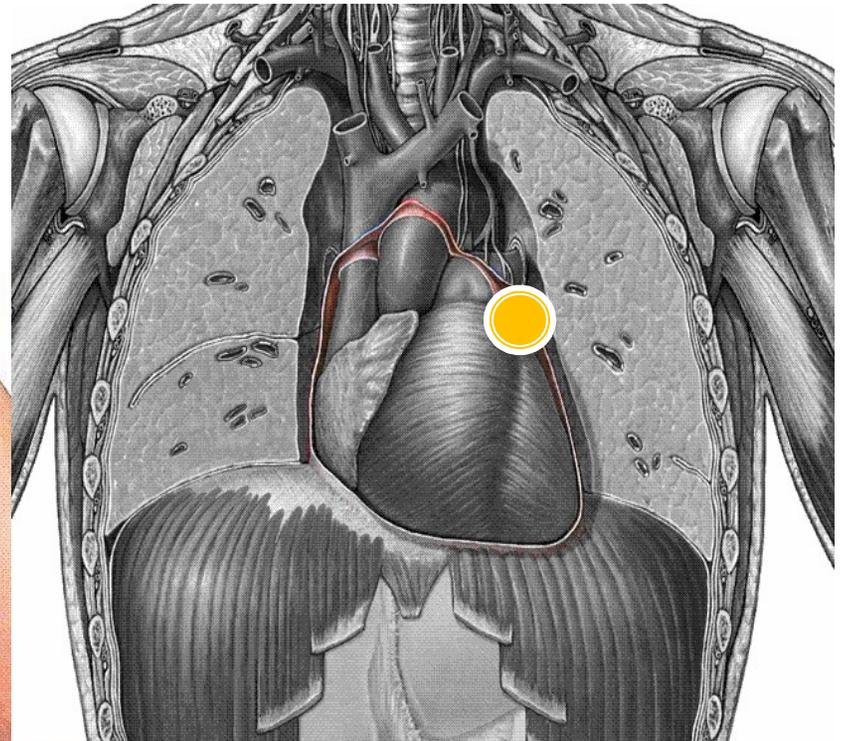

Sobre tetilla o mama
izquierda

Seno Aurículo-Ventricular (1)

Seno A V



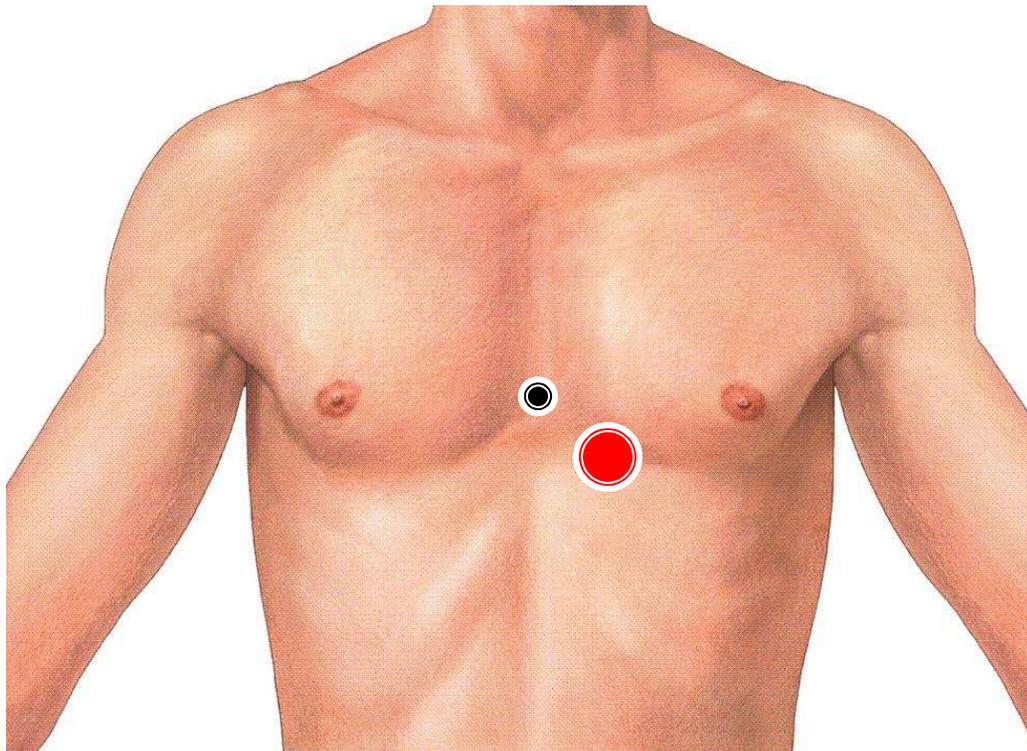

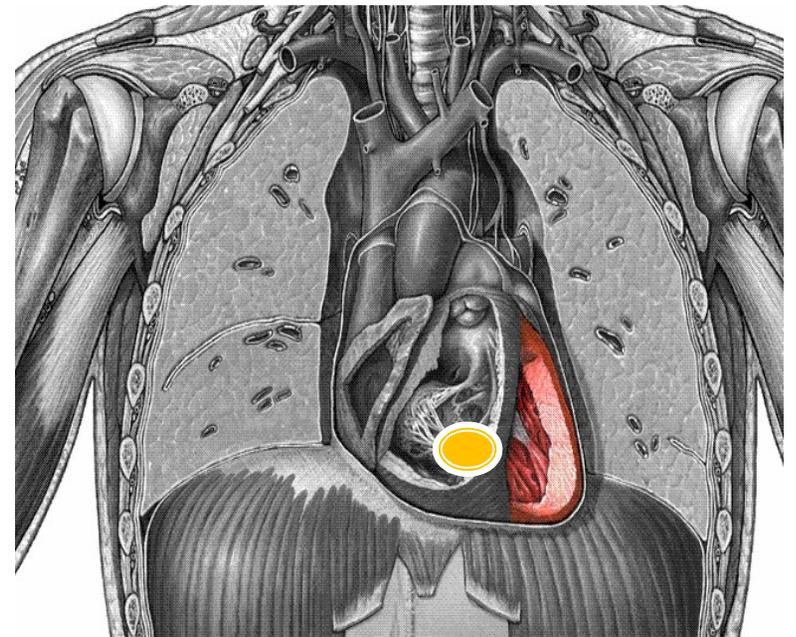

De mediastino 2 cm oblicuo
hacia abajo y a la izquierda

Carina (2)

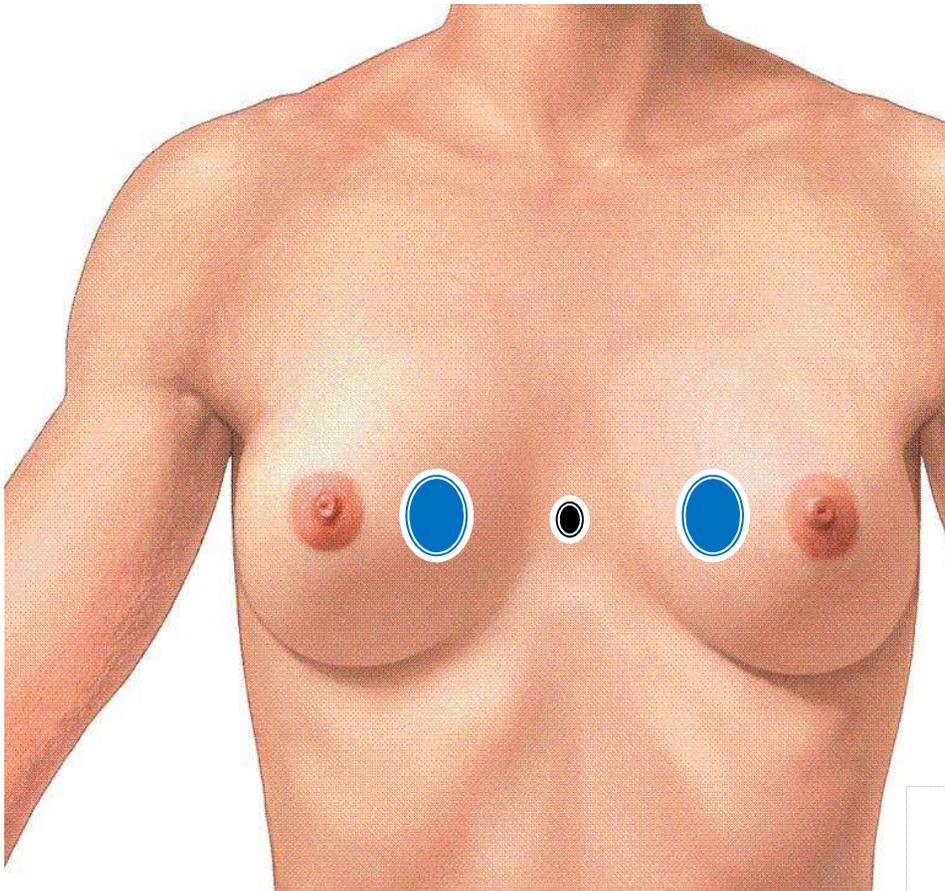

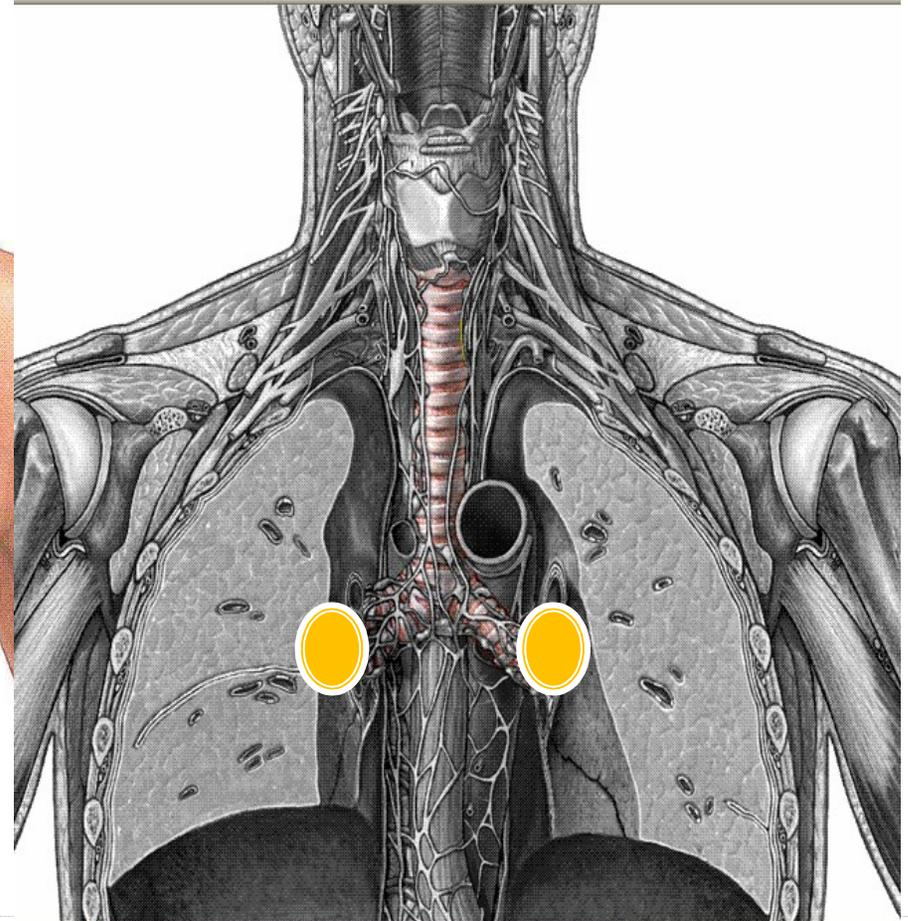

De mediastino 2 a los lados de las tetillas, hacia la parte media

Pectoral Mayor (2)

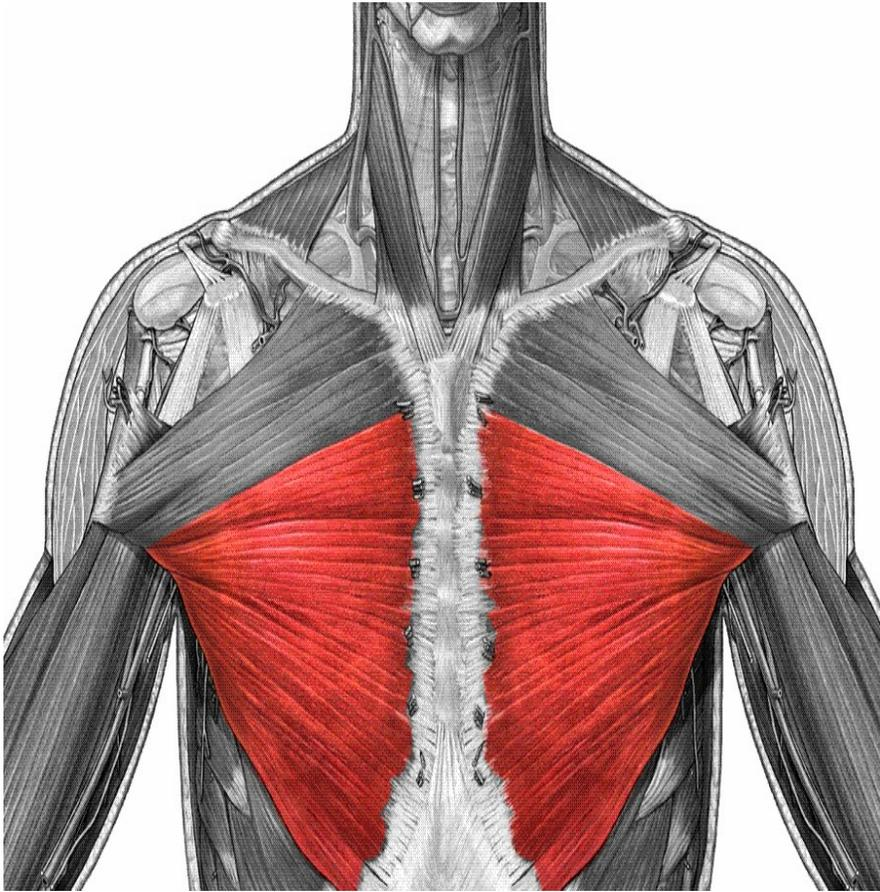

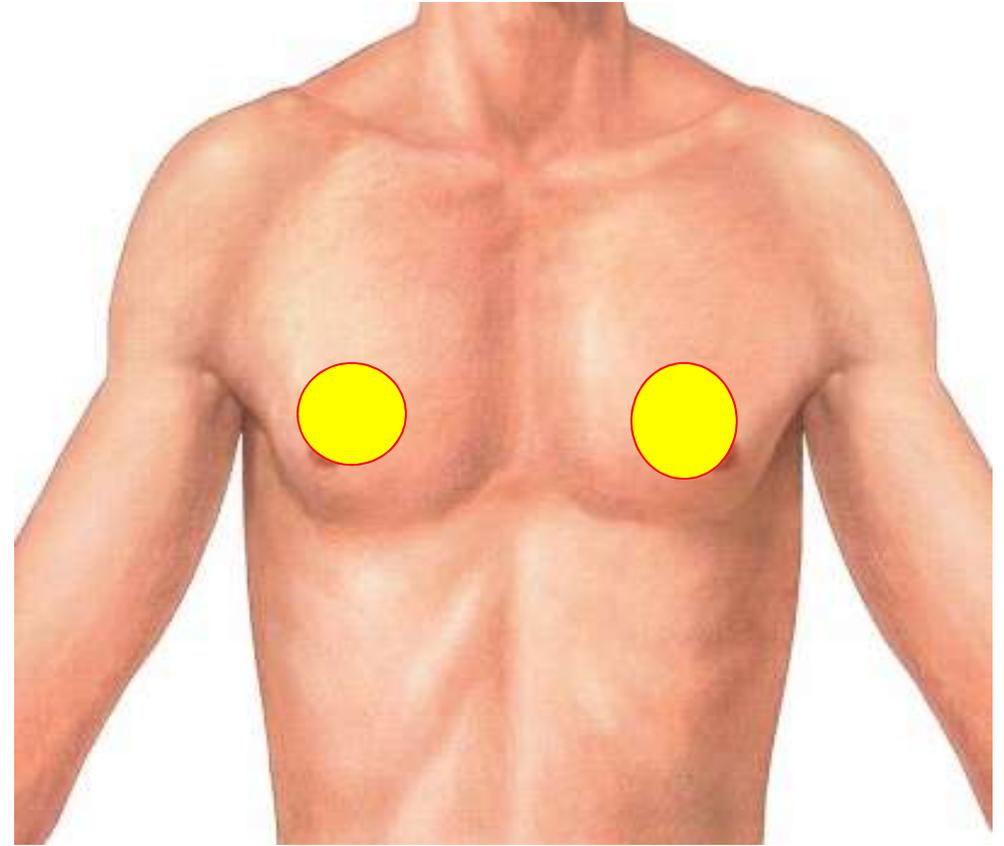

Tráquea (2)



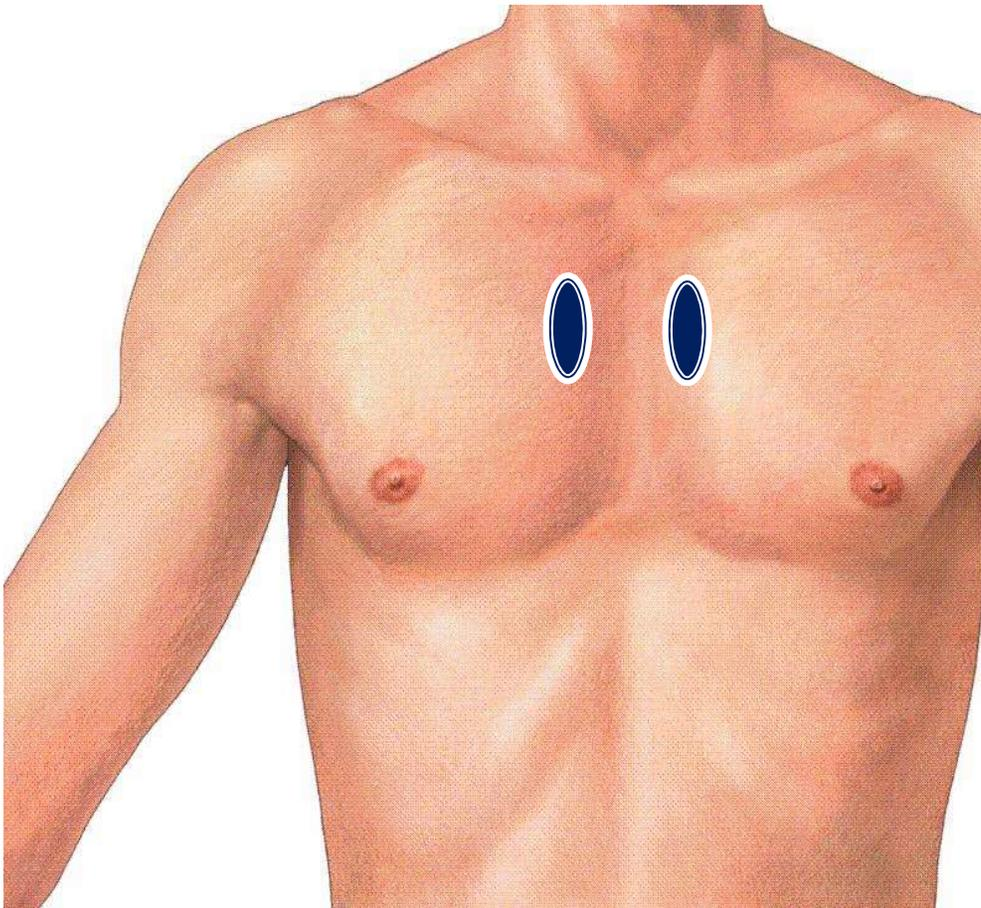

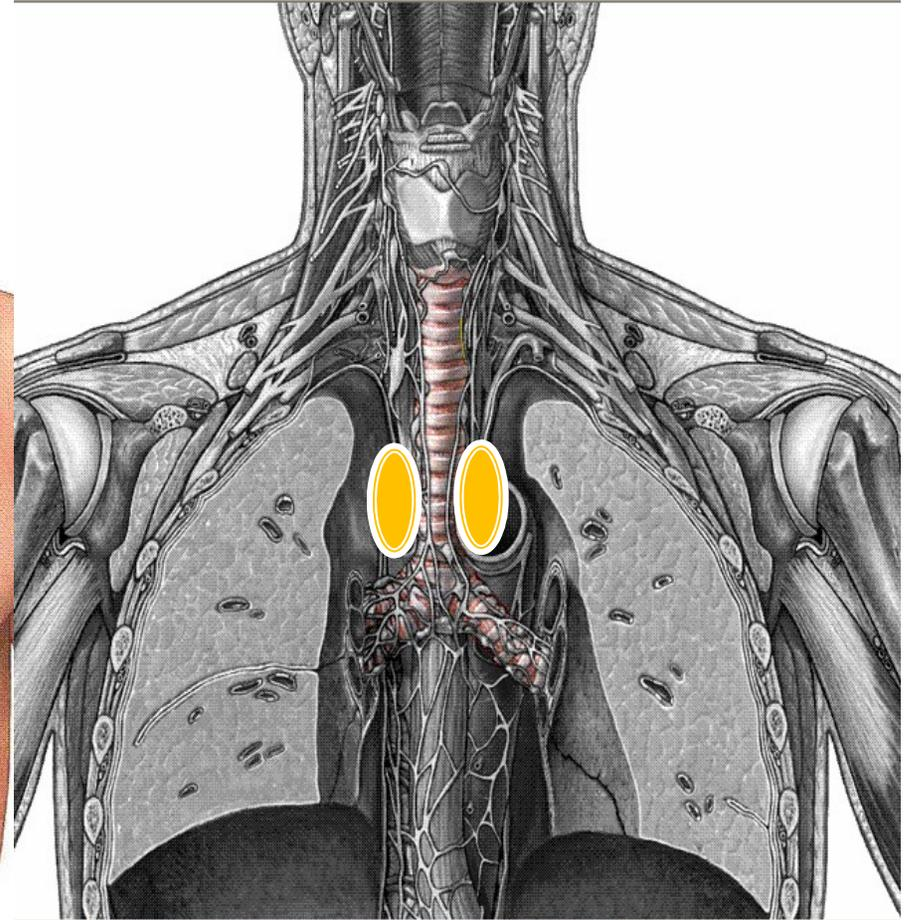

A los lados del esternón

Mango (2)



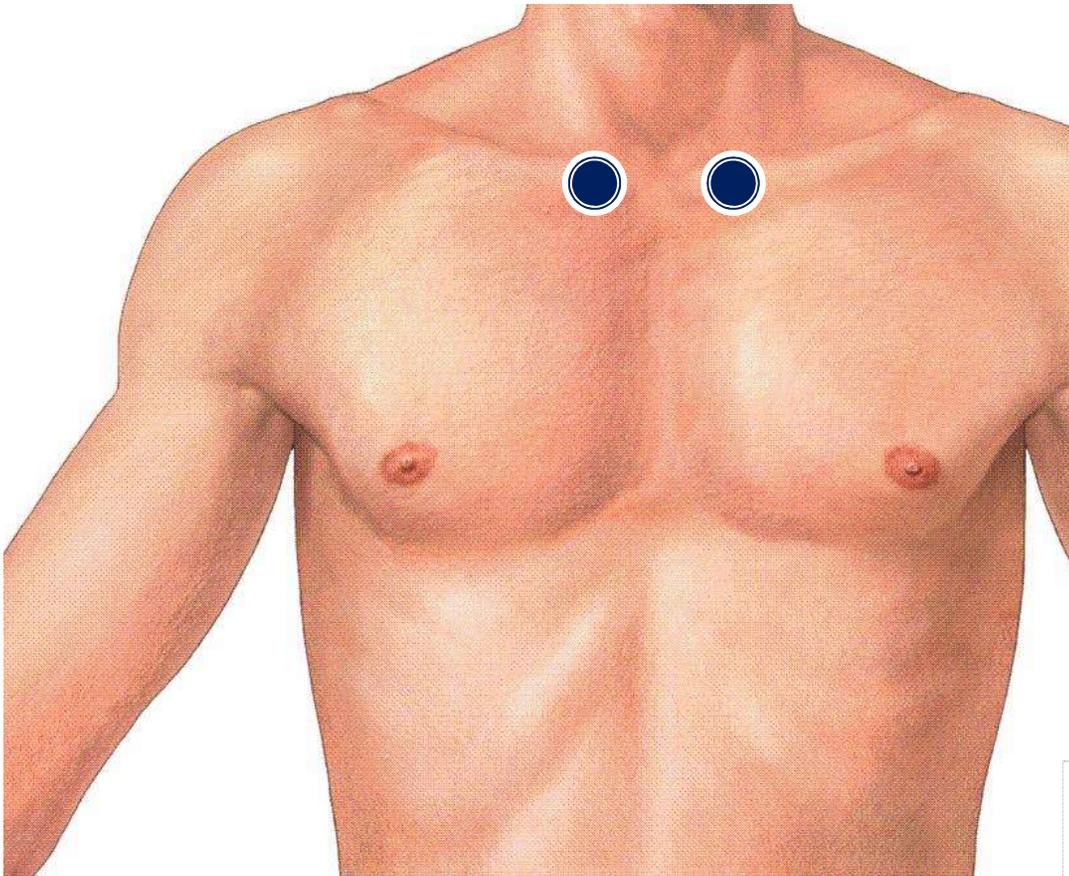

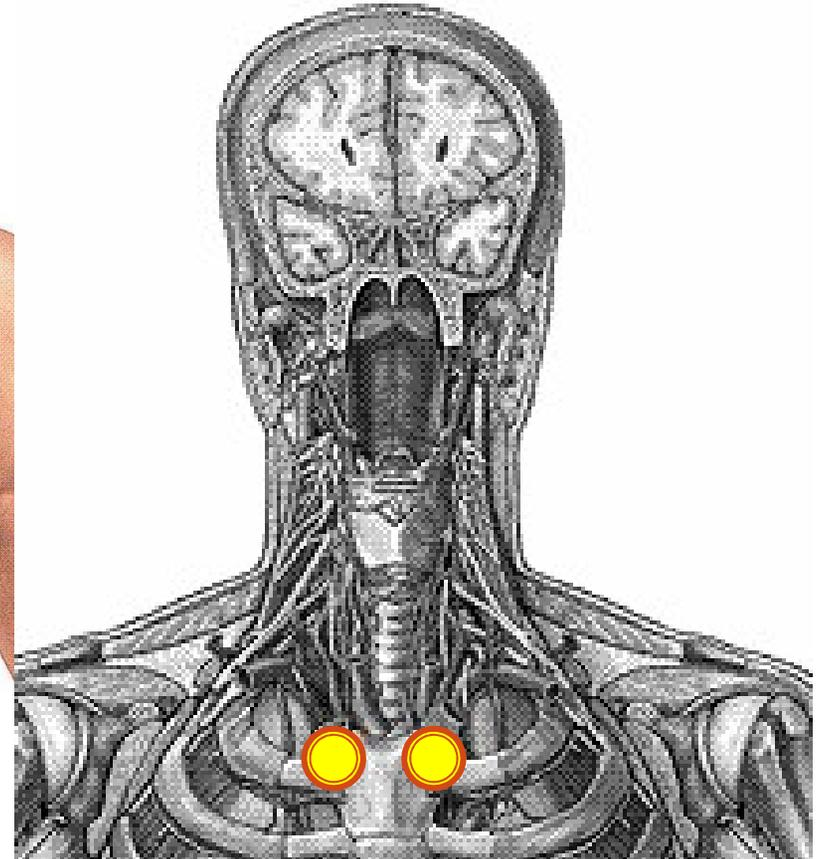

Unión de mango de
esternón con la clavícula, a
cada lado

Primera Costilla (2)



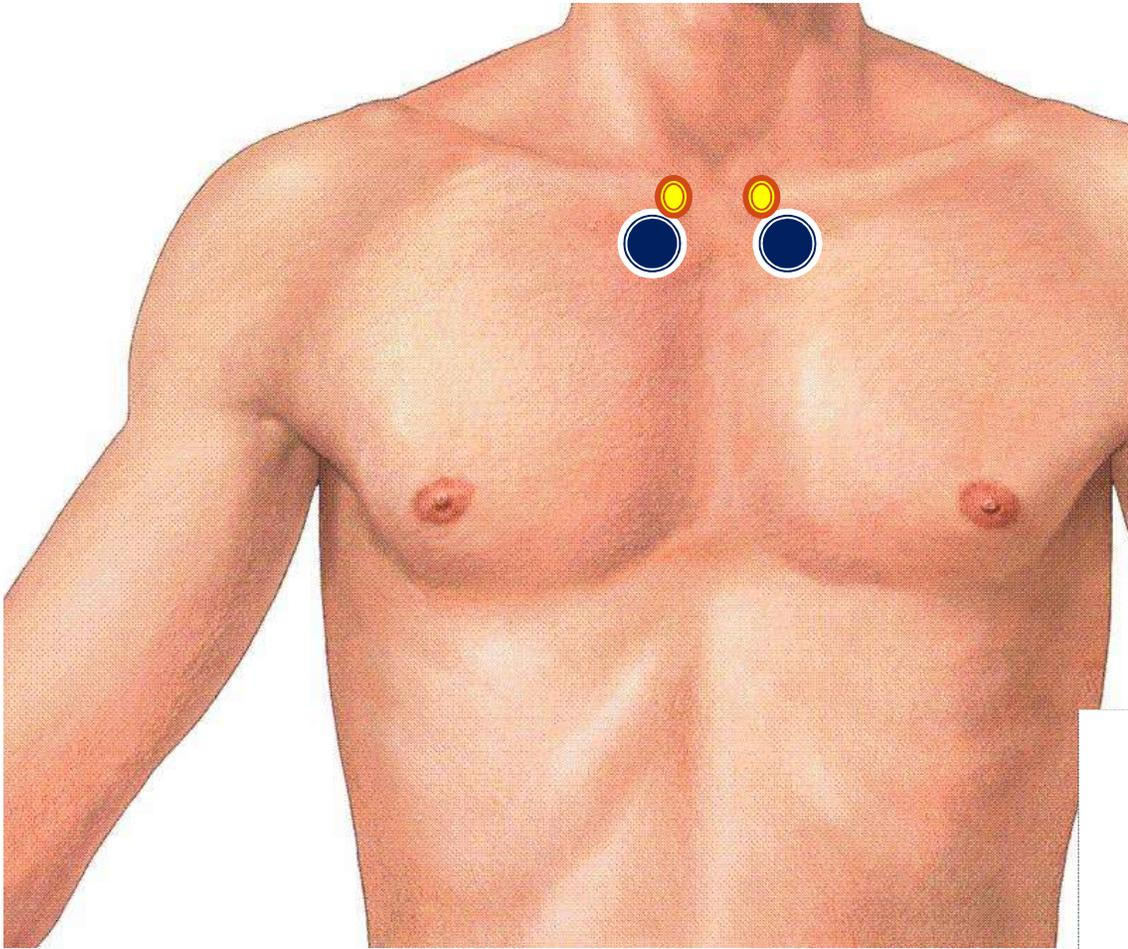

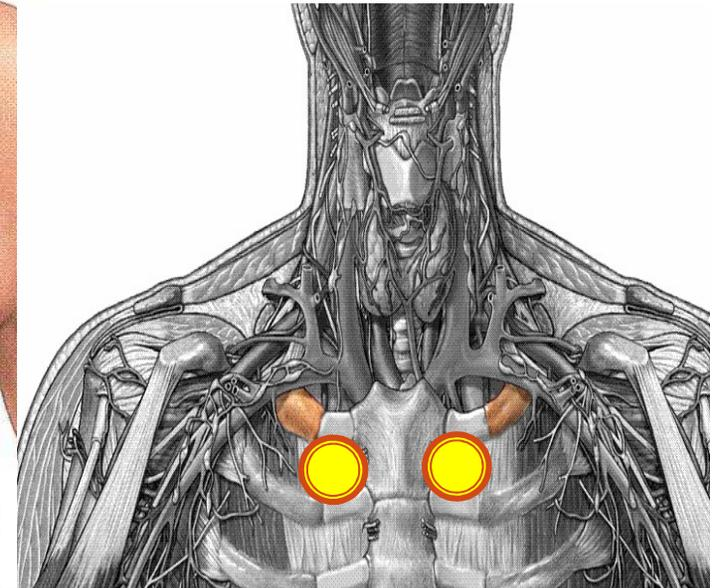

En el primer espacio intercostal, bajo el mango

Subclavia (2)



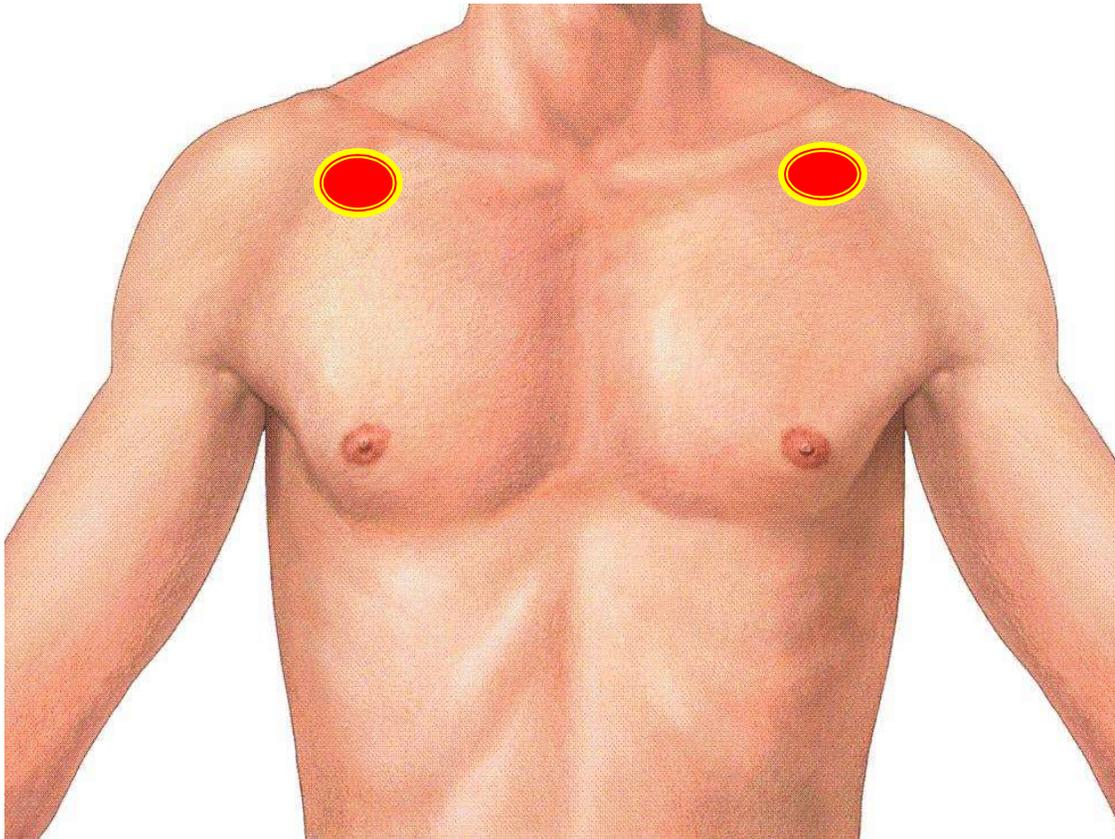

Debajo de la clavícula
media.

Pulmón (2)

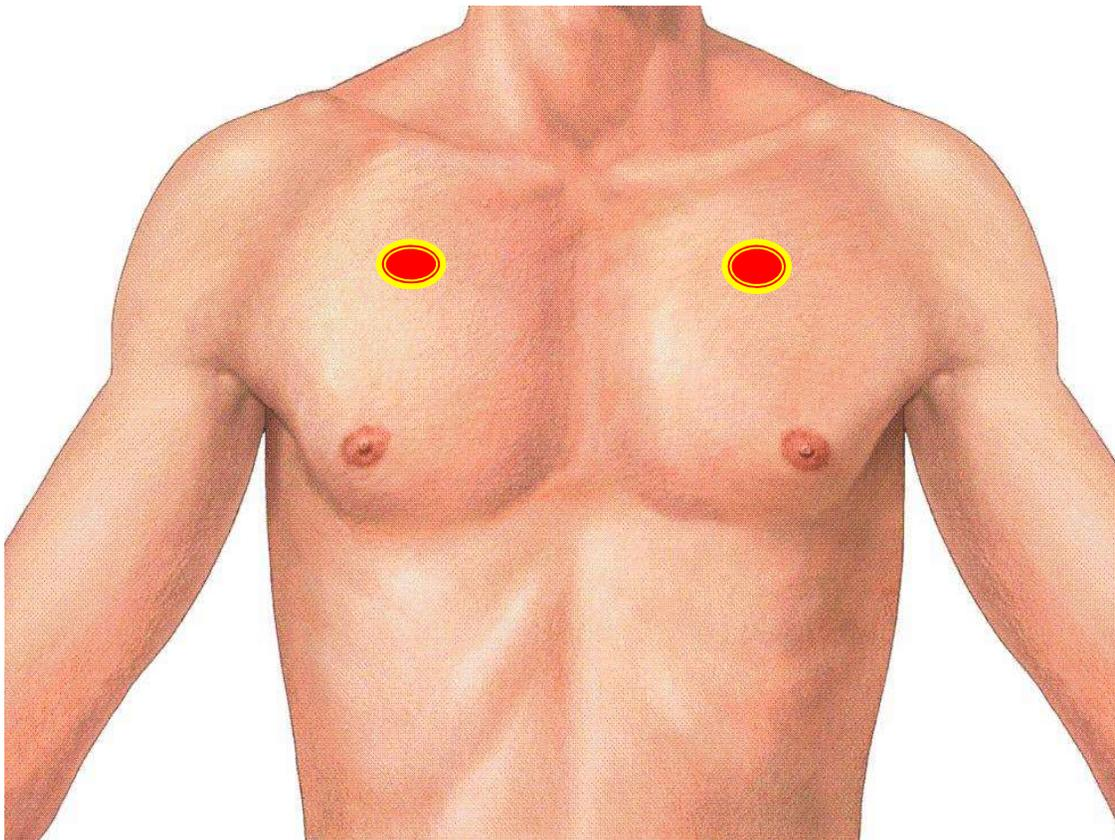

Medio pecho
superior

Axila (2)

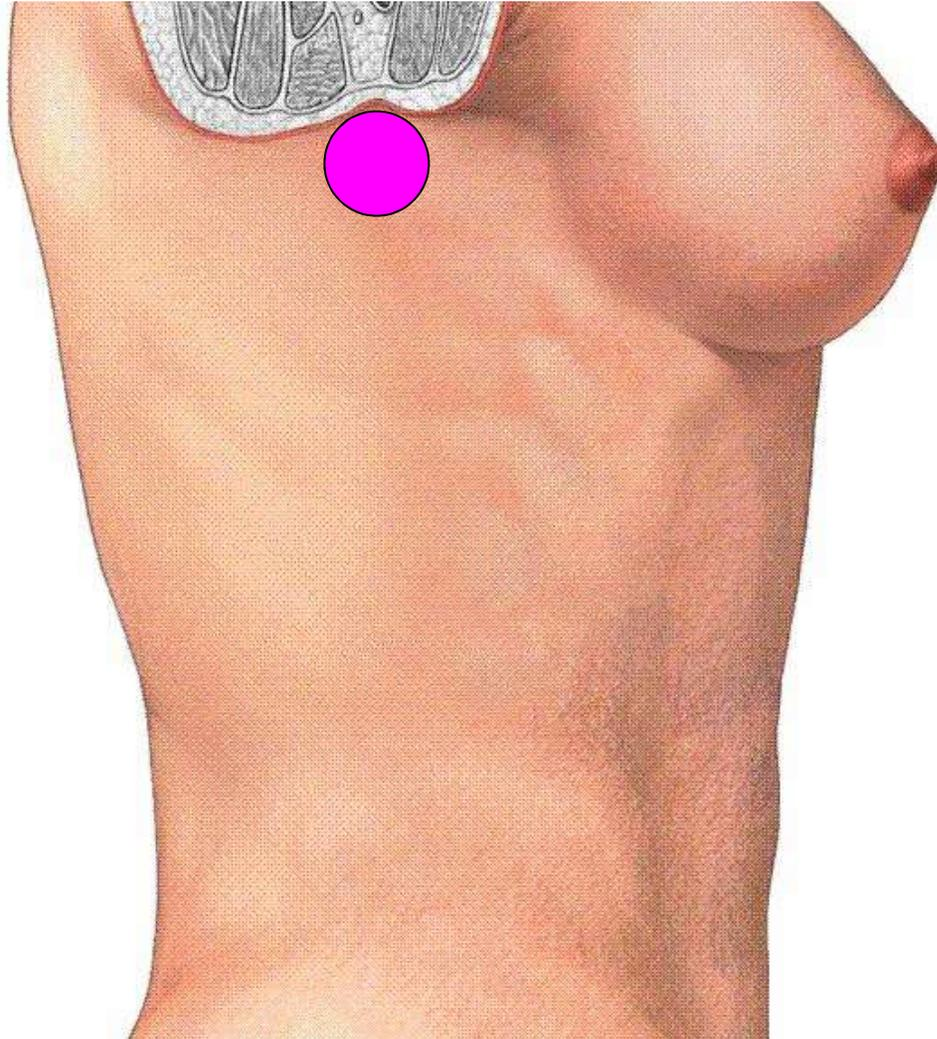

Retro axilar (2)



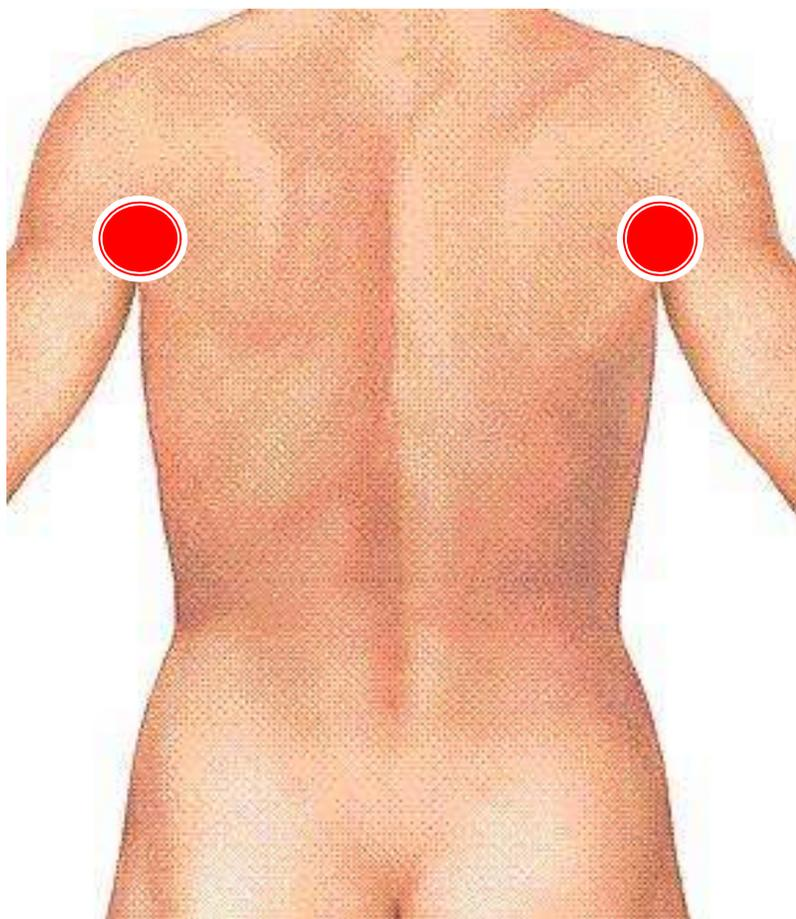

Tras la axila

Pleura (2)



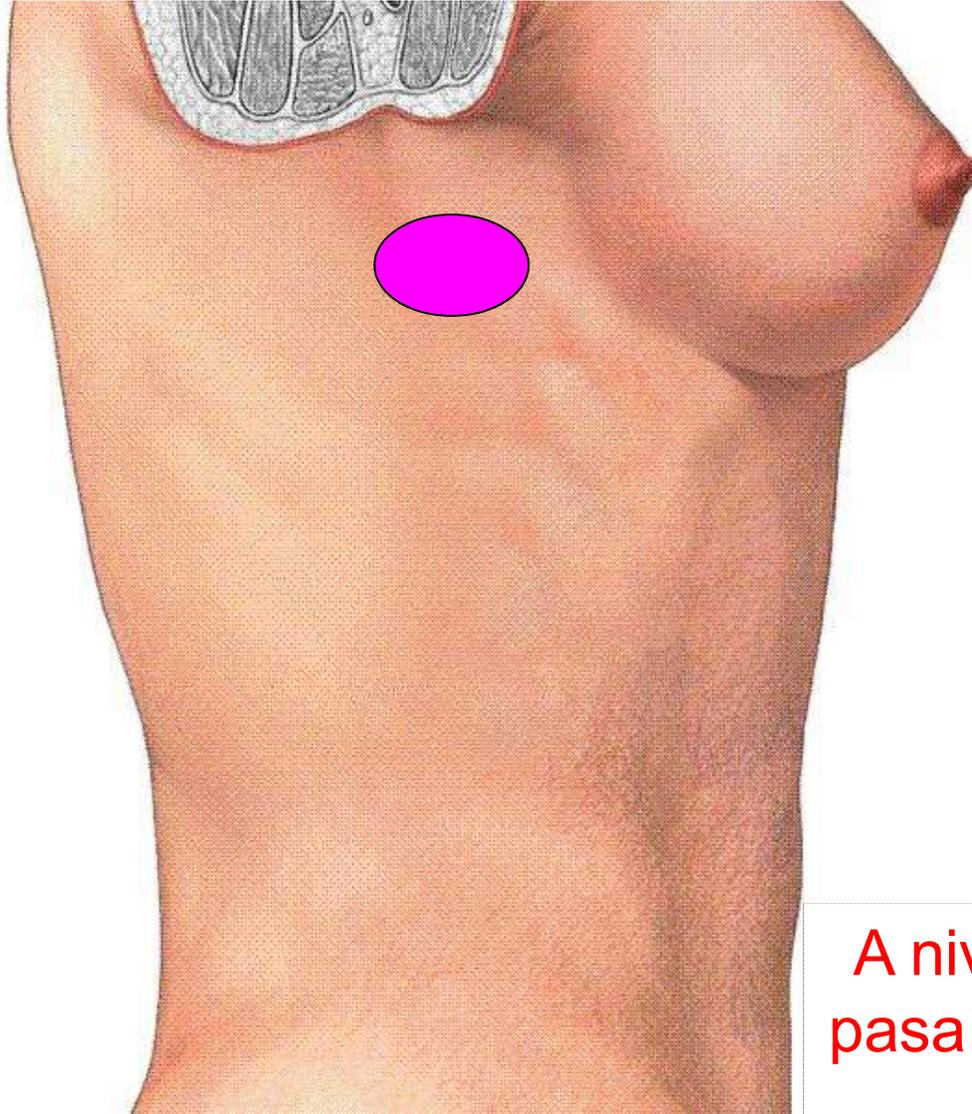

A nivel de la tetilla, por donde pasa el brassier ó sostén, línea axilar, a cada lado

30 Puntos

Dr. César Rivadeneira

REFECHO



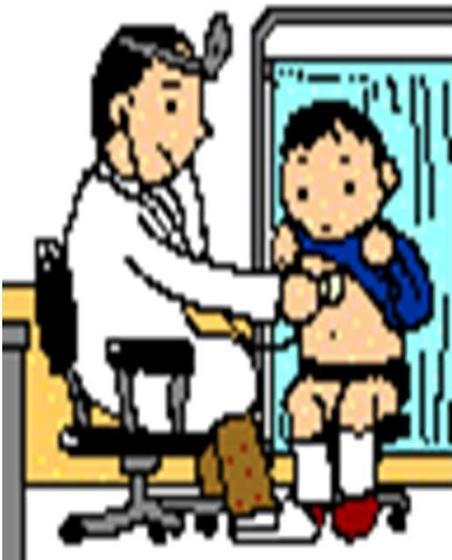

Dr. César Rivadeneira



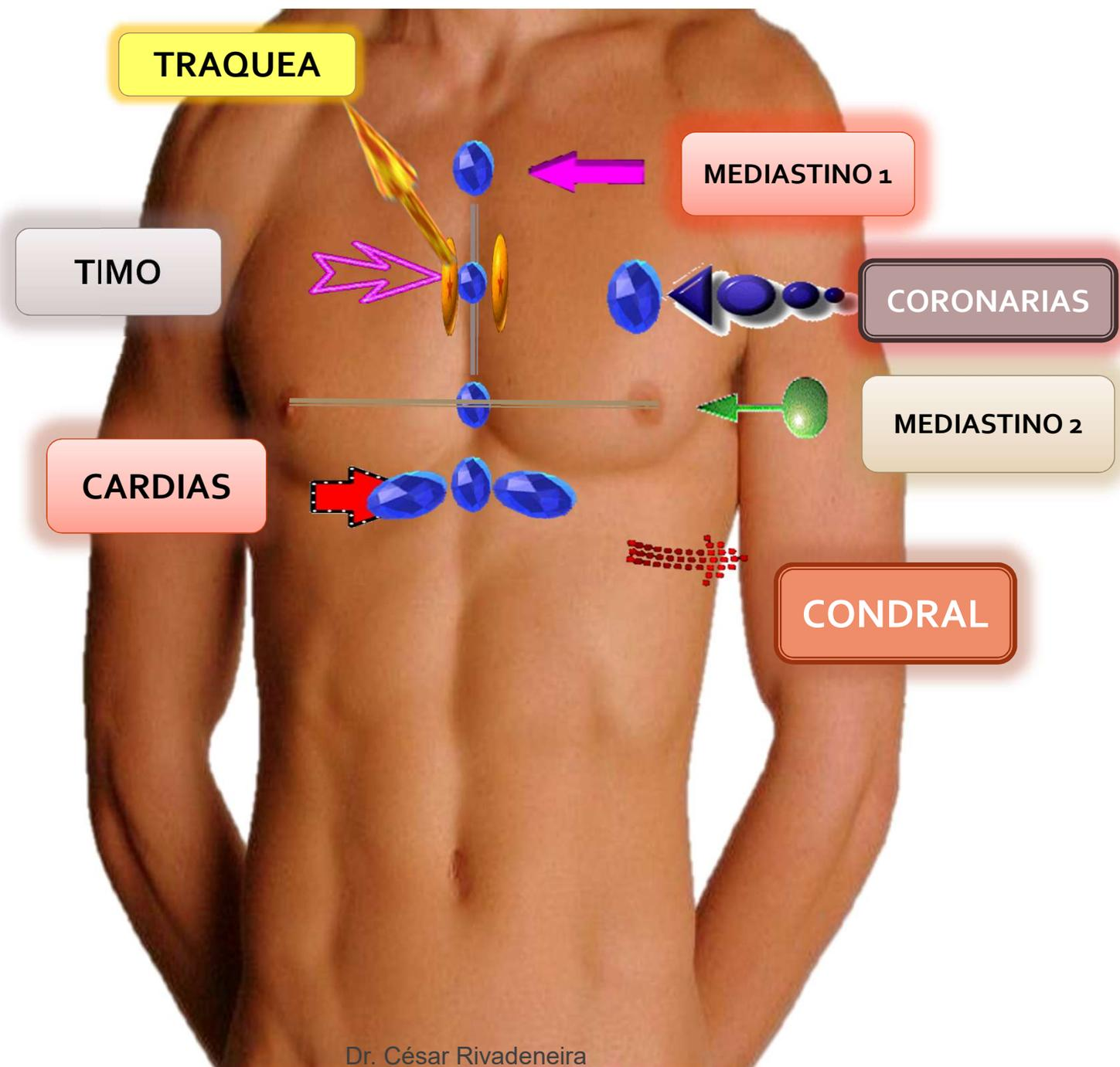

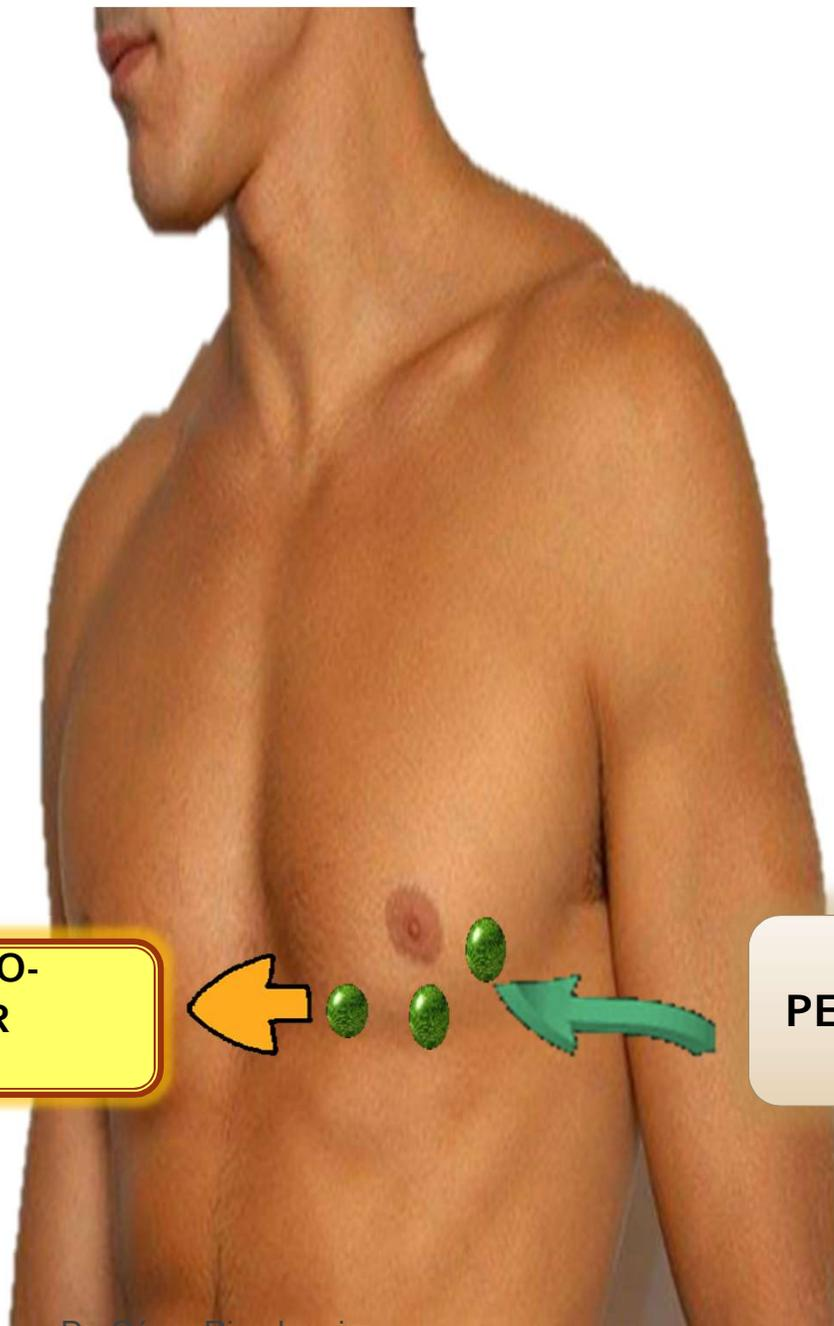

**SENO AURICULO-
VENTRICULAR
(AV)**

PERICARDIO



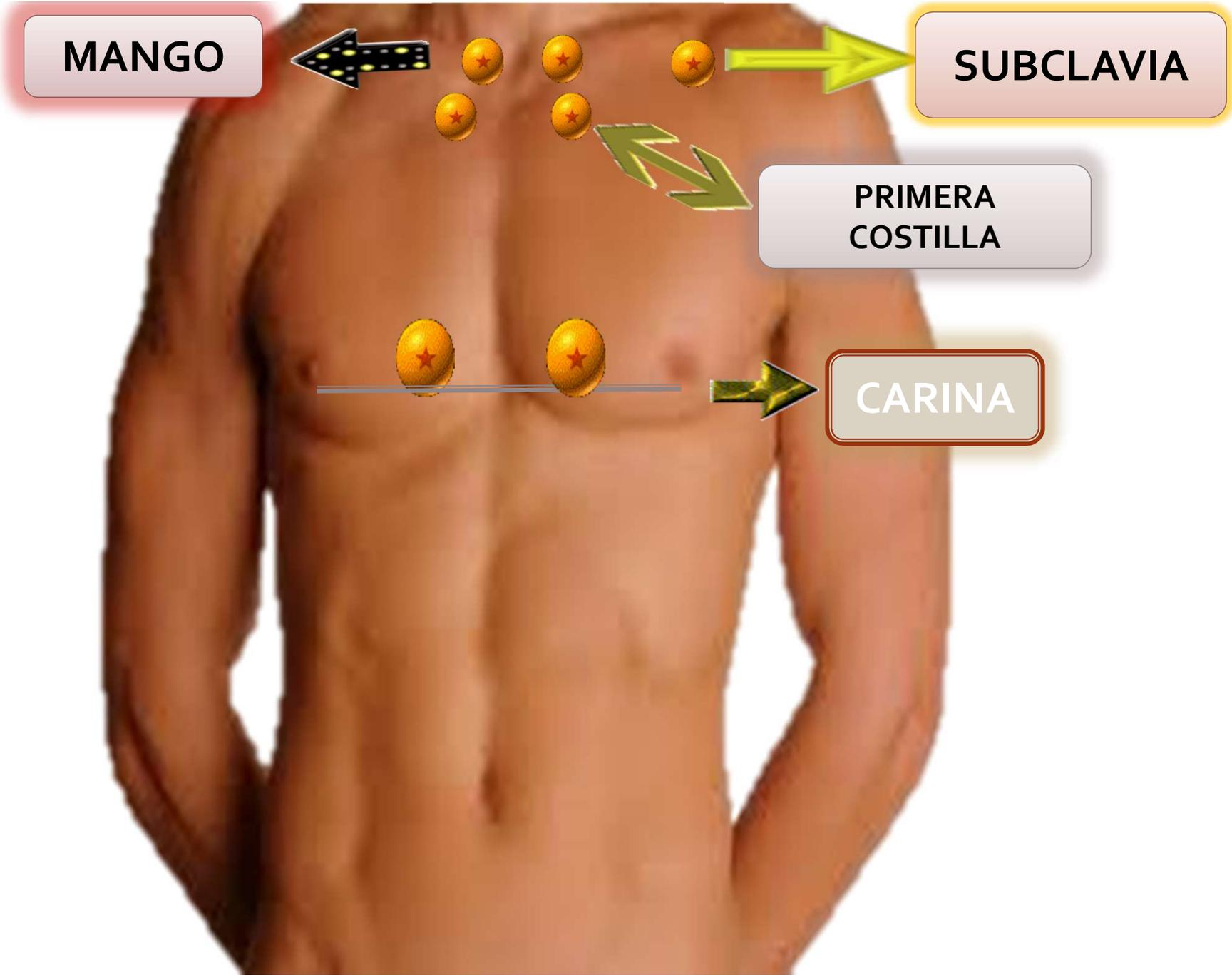

Dr. César Rivadeneira



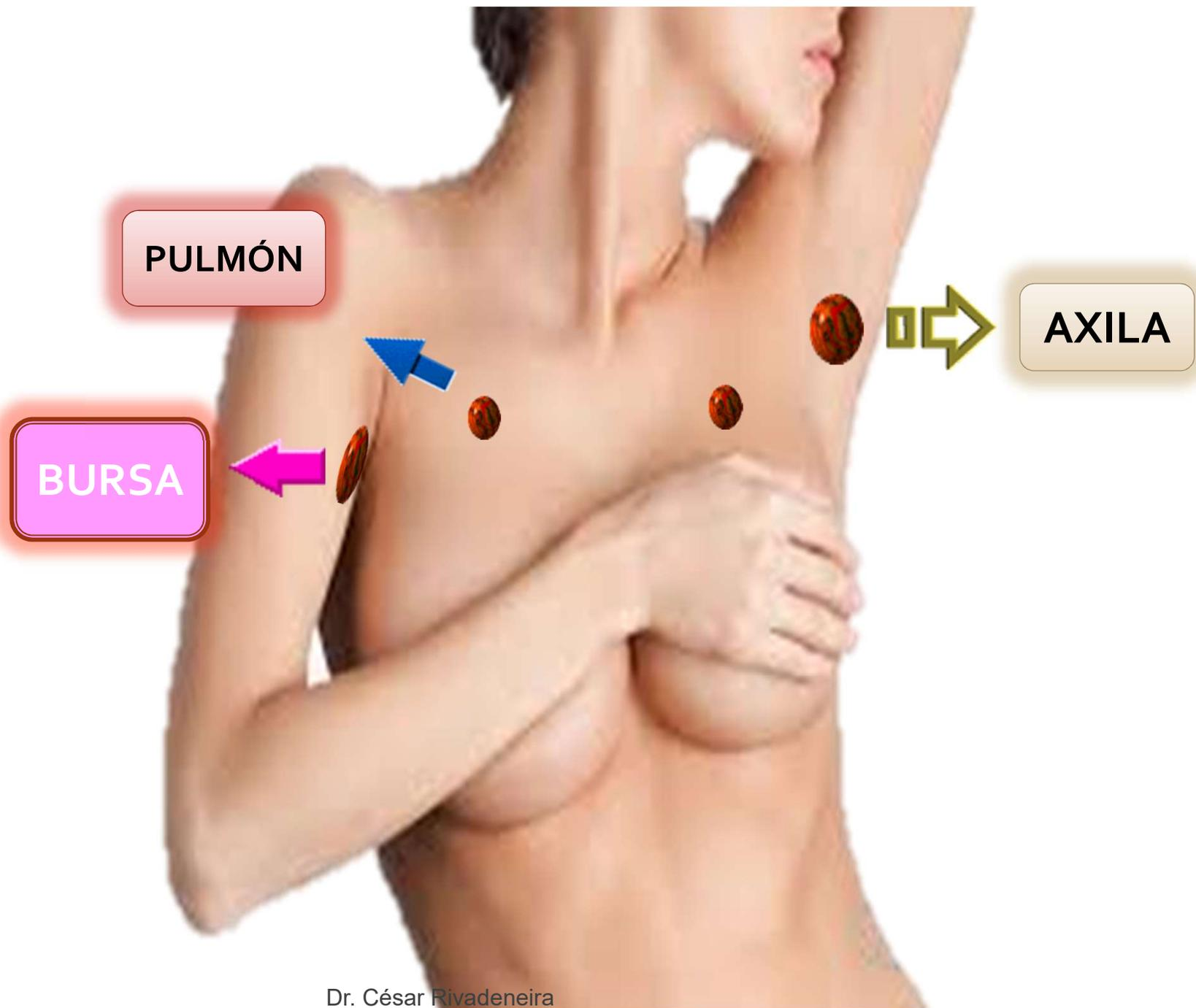

PULMÓN

BURSA

AXILA



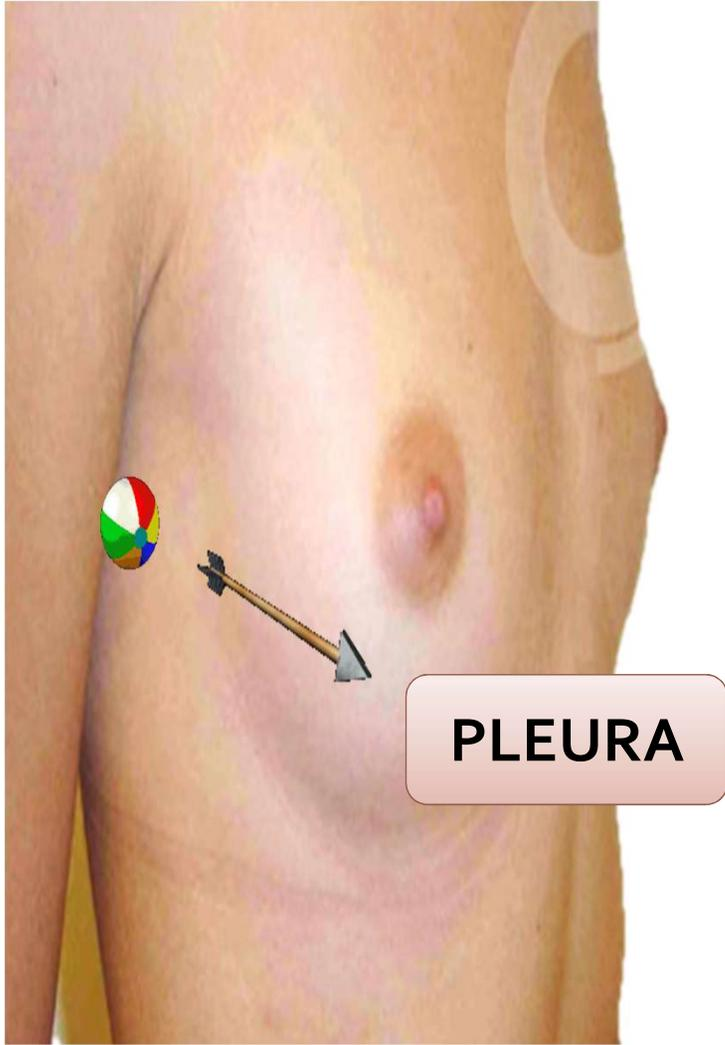

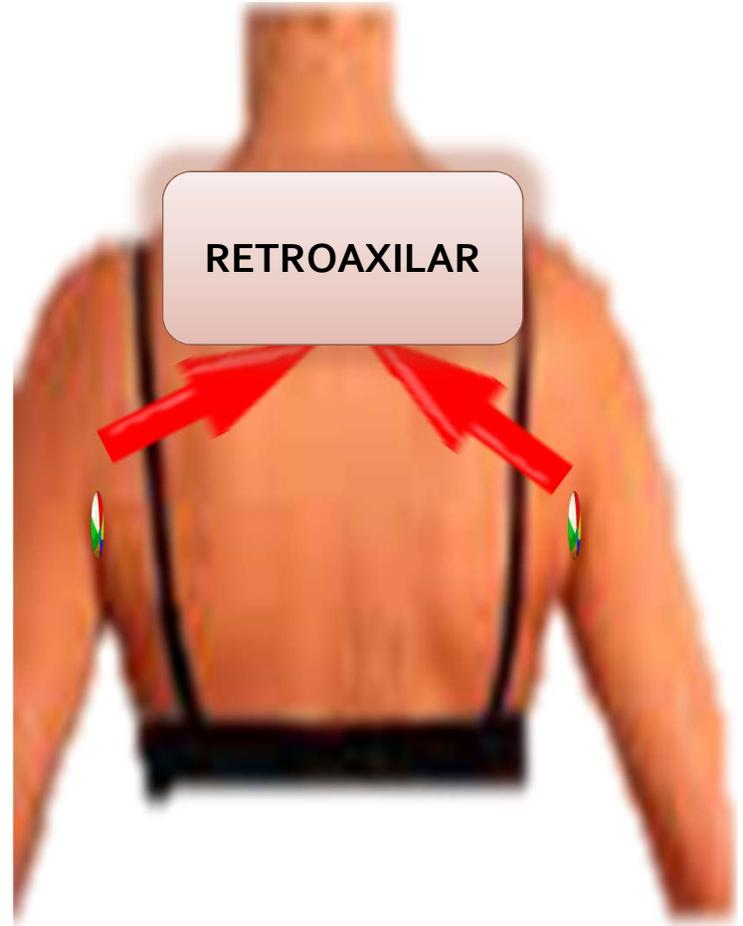

NO PORQUE EXISTA
EL PERDÓN,
LA GENTE TIENE DERECHO
A DAÑARNOS LAS
VECES QUE QUIERA

